Index

Serial No.	Topics	Signature	Page No.
I	CELLS		
CE 1	Osteoblasts and Osteocytes		1
CE 2	Cementoblasts and Cementocytes		2
CE 3	Ameloblasts and Odontoblasts		3
CE 4	Fibroblasts and Fibrocytes		4
CE 5	Plasma Cells		5
CE 6	Giant Cells		6
CE 7	Mast Cells		7
CE 8	Mast Cells (Toluidine Blue Staining)		8
CE 9	Peripheral Blood Film		9
II	DEVELOPMENT OF TOOTH		
DT 1	Early Bud Stage		10
DT 2	Late Bud Stage		11
DT 3	Cap Stage		12
DT 4	Early Bell Stage		13
DT 5	Late / Advanced Bell Stage		14
DT 6	Development of Roots		15
DT 7	Enamel Knot, Cord and Navel		16
DT 8	Enamel Niche		17
III	ENAMEL		
E 1	Enamel Rods		18
E 2	Cross Striations		19
E 3	Incremental Lines of Retzius at cusp tips		20
E 4	Incremental Lines of Retzius at cervix		21
E 5	Neonatal Line		22
E 6	Enamel Tufts and Lamellae		23
E 7	Enamel Spindles		24
E 8	Gnarled Enamel		25
E 9	Hunter-Schreger Bands		26

IV	DENTIN		
D 1	Dentino-Enamel Junction		27
D 2	Primary Curvatures of Dentinal Tubules		28
D 3	Secondary Curvatures of Dentinal Tubules		29
D 4	Primary and Secondary Dentin		30
D 5	Incremental lines of Von-Ebner		31
D 6	Contour lines of Owen		32
D 7	Neonatal line of Dentin		33
D 8	Interglobular Dentin		34
D 9	Tomes Granular Layer		35
D 10	Transparent Dentin		36
D 11	Dead Tracts and Reparative Dentin		37
D 12	Transverse section of Dentinal Tubules		38
D 13	“Y” shaped branching of dentinal tubules		39
D 14	Predentin		40
V	CEMENTUM		
C 1	Acellular Cementum		41
C 2	Cellular Cementum		42
C 3	Sharpey’s Fibers		43
C 4	Incremental Lines of Salter		44
C 5	Cementicles		45
C 6	Hypercementosis		46
C 7	CementoEnamel Junction – Overlap		47
C 8	CementoEnamel Junction – Butt		48
C 9	CementoEnamel Junction – Gap		49
VI	PULP		
P 1	Zones of Pulp		50
P 2	Pulp Stones		51
P 3	Diffuse Pulp Calcifications		52
VII	PERIDONTAL LIGAMENT		
PDL 1	Principle Fibers of Periodontal Ligament - Alveolar Crest, Horizontal and Oblique		53
PDL 2	Principle Fibers of Periodontal Ligament – Apical		54
PDL 3	Principle Fibers of Periodontal Ligament –		55

	Interradicular		
PDL 4	Principle Fibers of Periodontal Ligament – Transseptal		56
PDL 5	Gingival Groups of Fibers		57
PDL 6	Cells of Periodontium		58
VIII	ORAL MUCOUS MEMBRANE		
OMM 1	Gingiva - Parakeratinized epithelium		59
OMM 2	Buccal Mucosa - Nonkeratinized epithelium		60
OMM 3	Alveolar Mucosa - Nonkeratinized epithelium		61
OMM 4	Anterolateral Area of Hard Palate - Orthokeratinized epithelium		62
OMM 5	Posterolateral Area of Hard Palate - Orthokeratinized epithelium		63
OMM 6	Vermillion Border of Lip		64
OMM 7	Ventral Surface of Tongue		65
OMM 8	Dorsal Surface of Tongue		66
	A. Filiform Papillae		66
	B. Fungiform Papillae		67
	C. Circumvallate Papillae		68
	D. Taste Buds		69
IX	SALIVARY GLANDS		
SG 1	Mucous Salivary Gland		70
SG 2	Serous Salivary Gland		71
SG 3	Mixed Salivary Gland		72
X	MAXILLARY SINUS		
MS 1	Pseudo Stratified Ciliated Columnar Epithelium		73
XI	BONE		
BB1	Bundle bone		74
BB2	Alveolar bone		75
XII	GROUND SECTION OF TOOTH		76 and 77



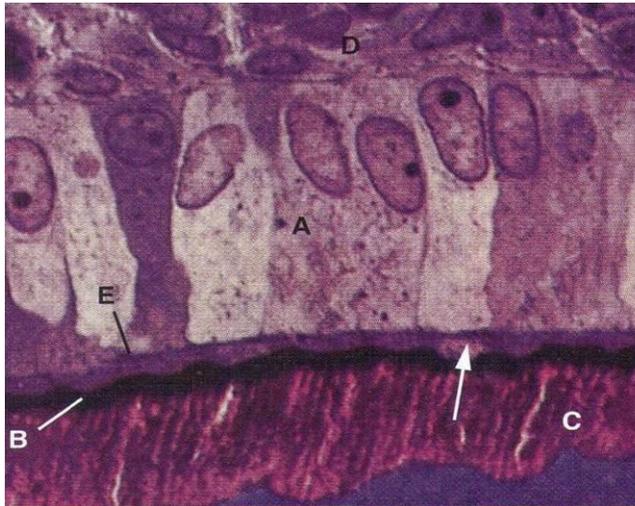

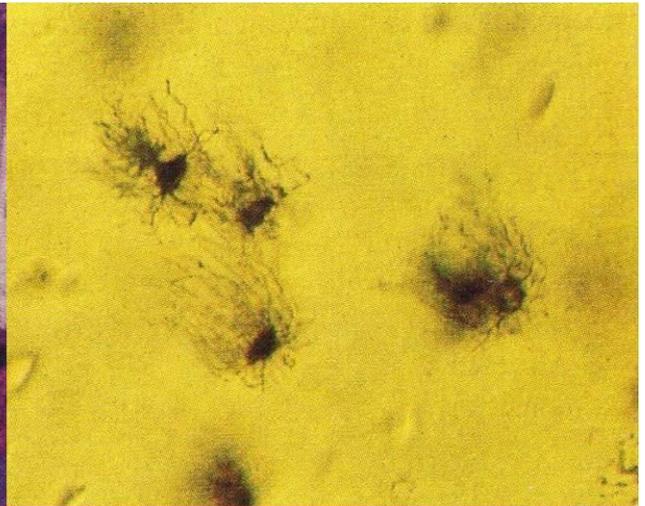

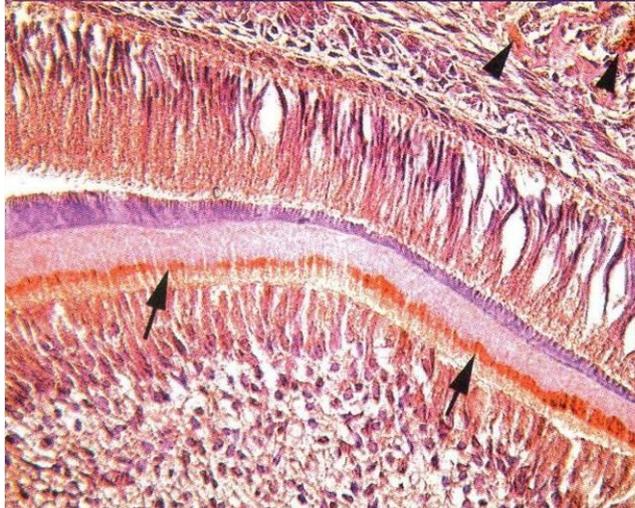

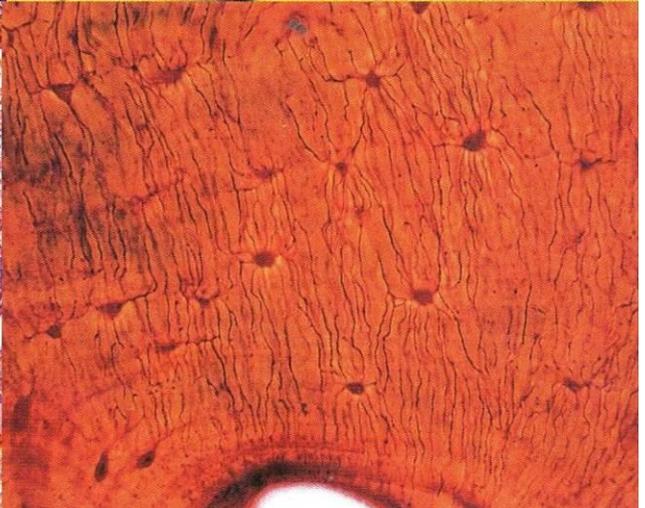

I. Cells



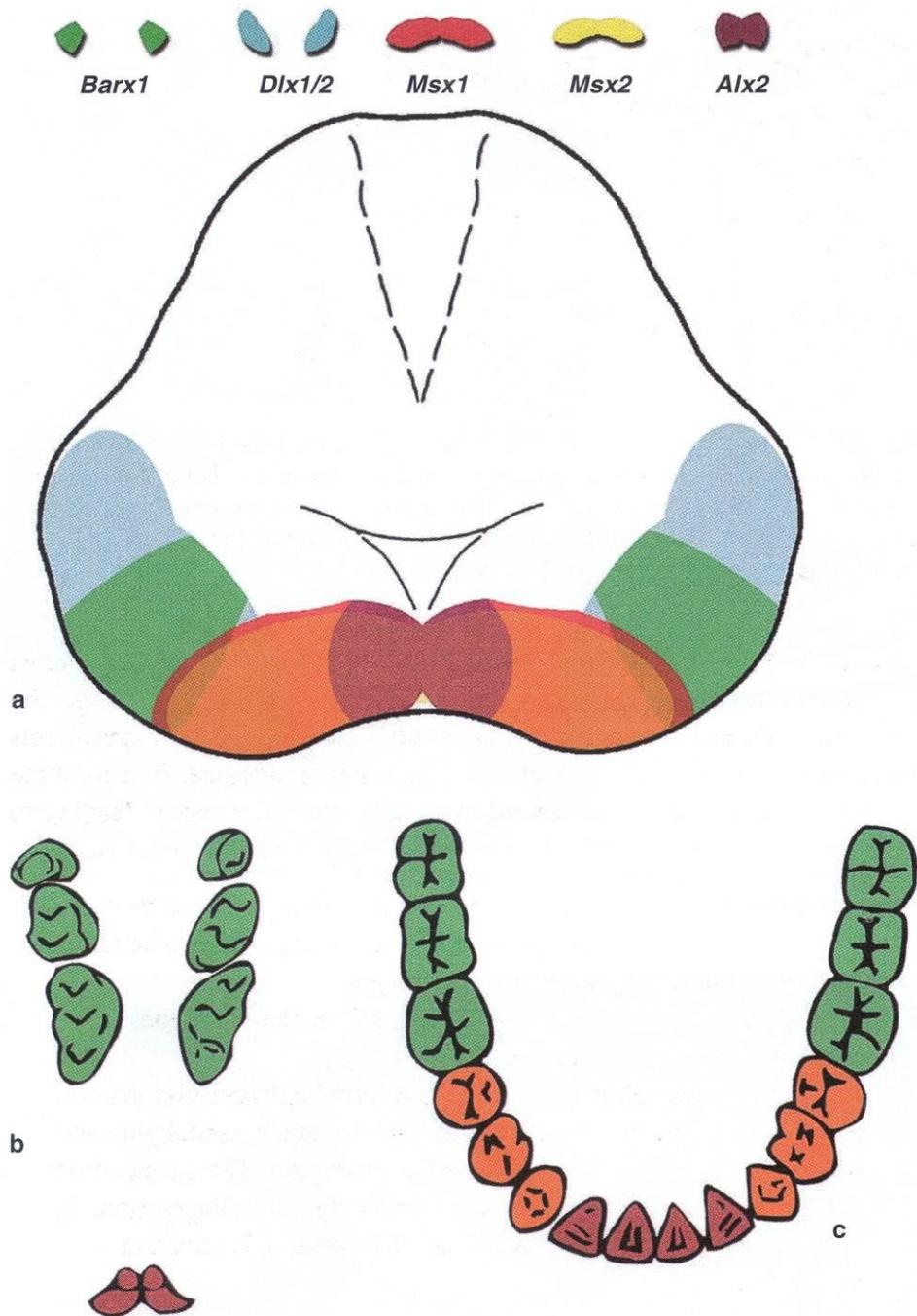

II. Development of Tooth



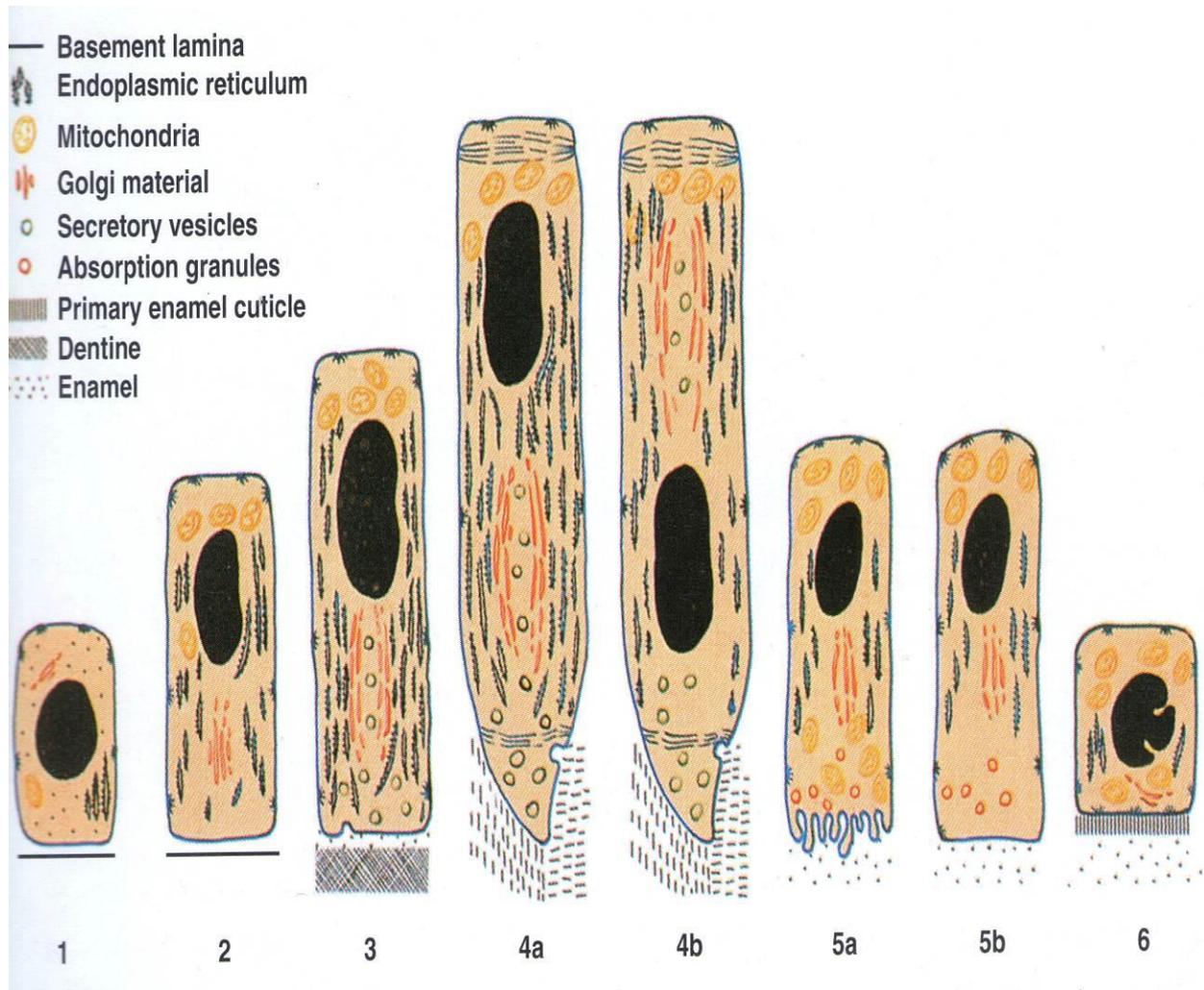

III. Enamel



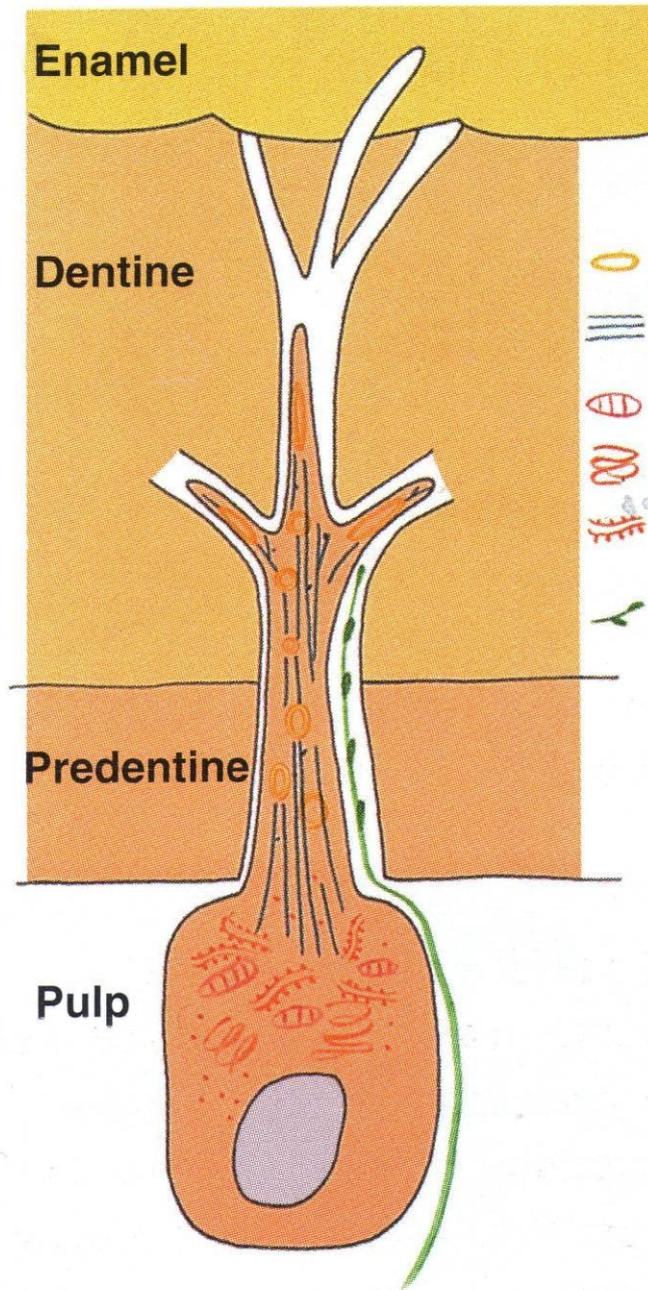

IV. Dentin



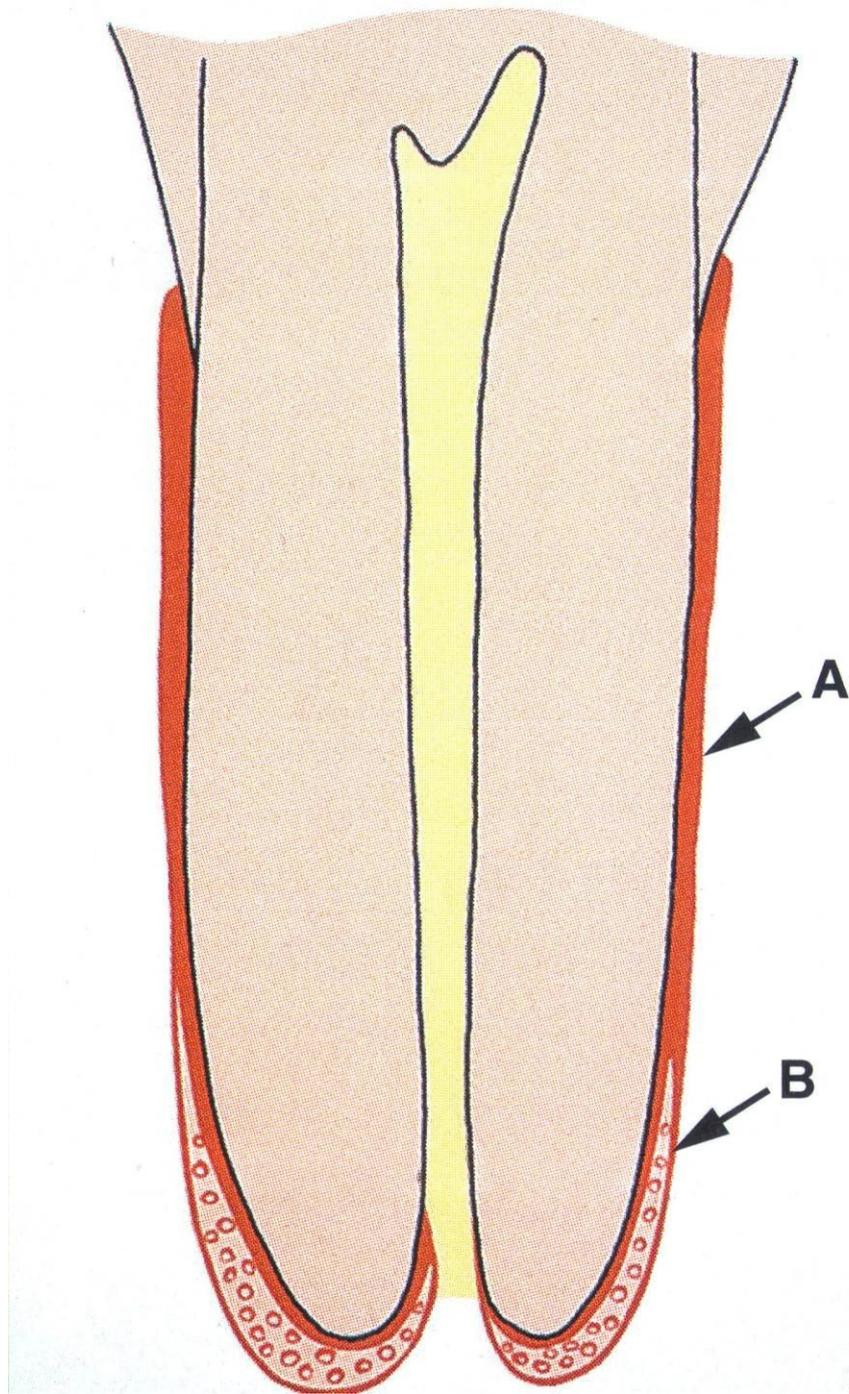

V. Cementum



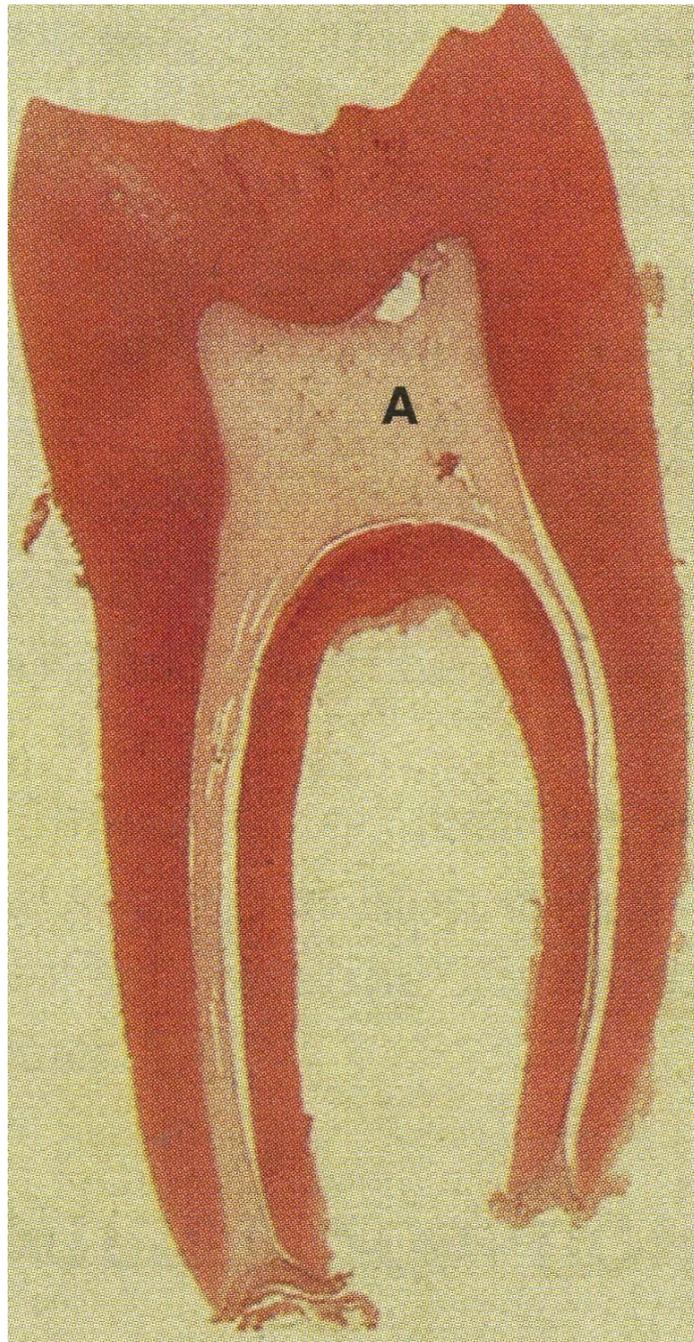

VI. Pulp



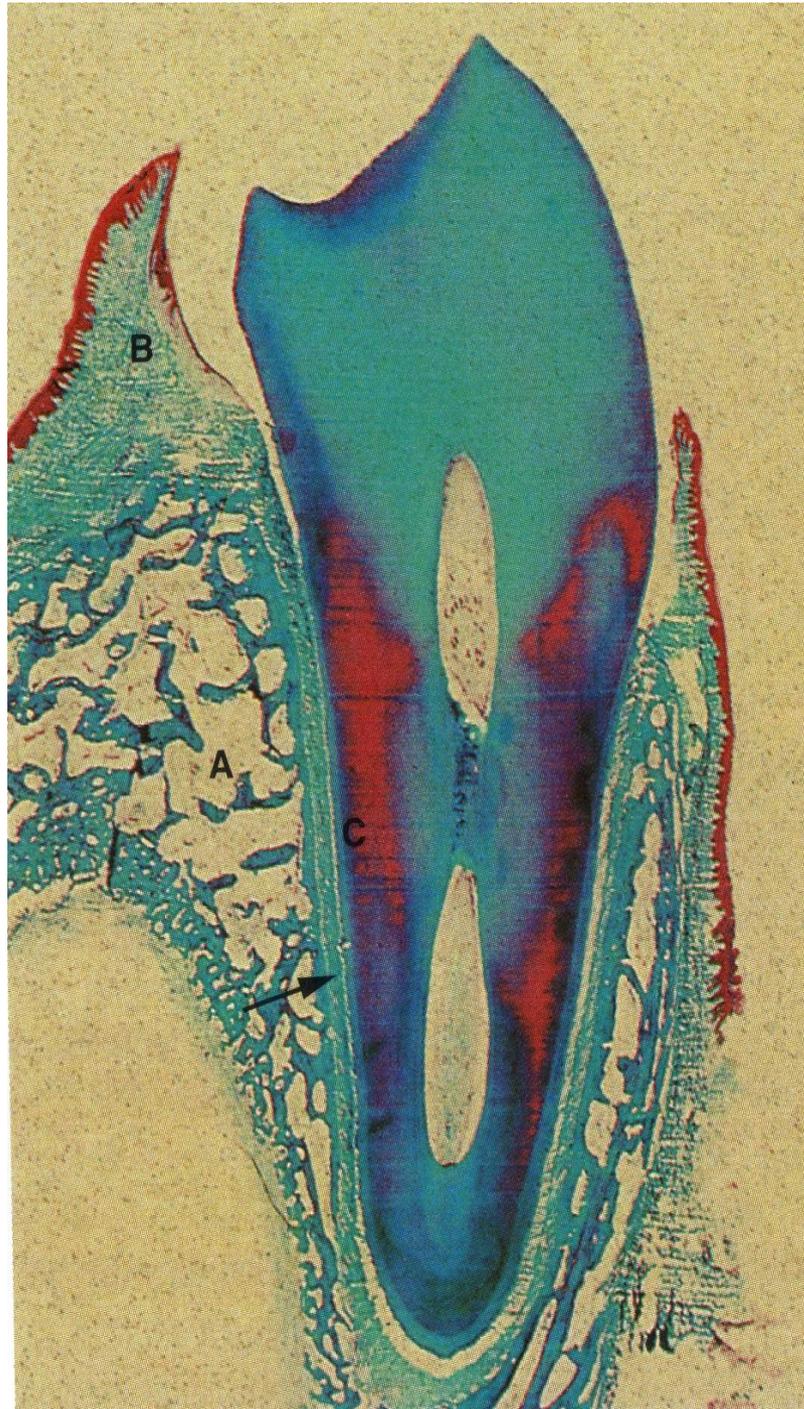

VII. Periodontal Ligament



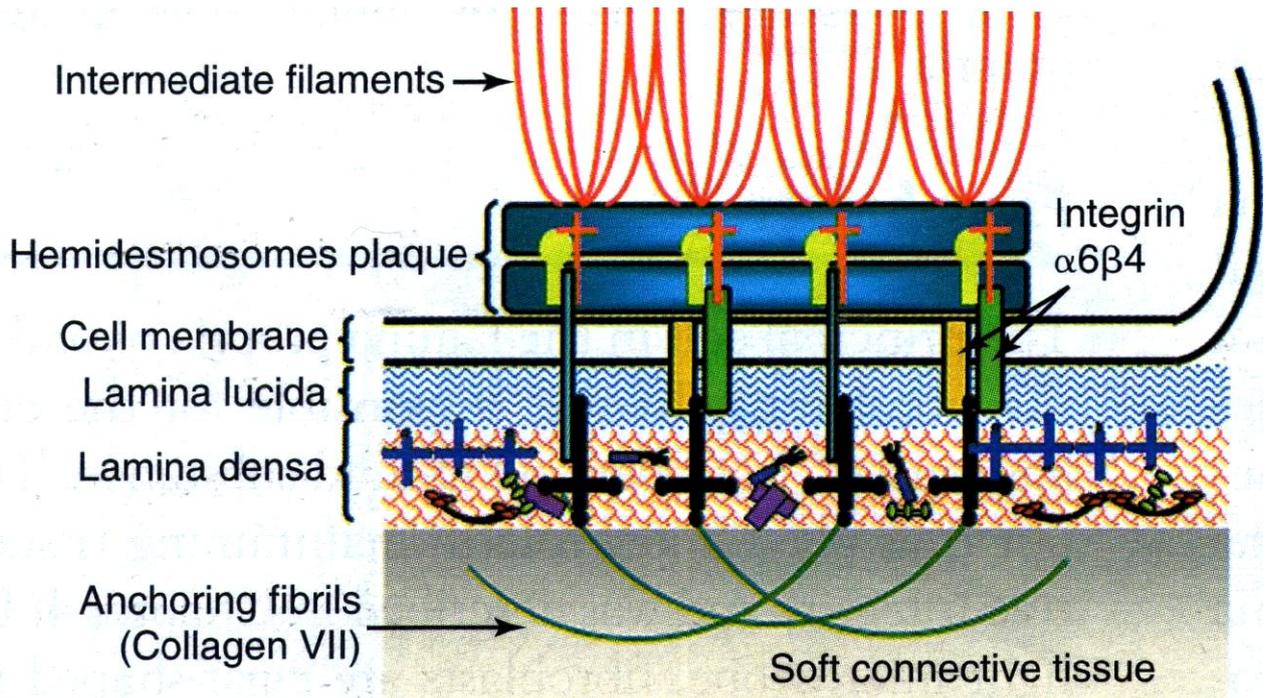

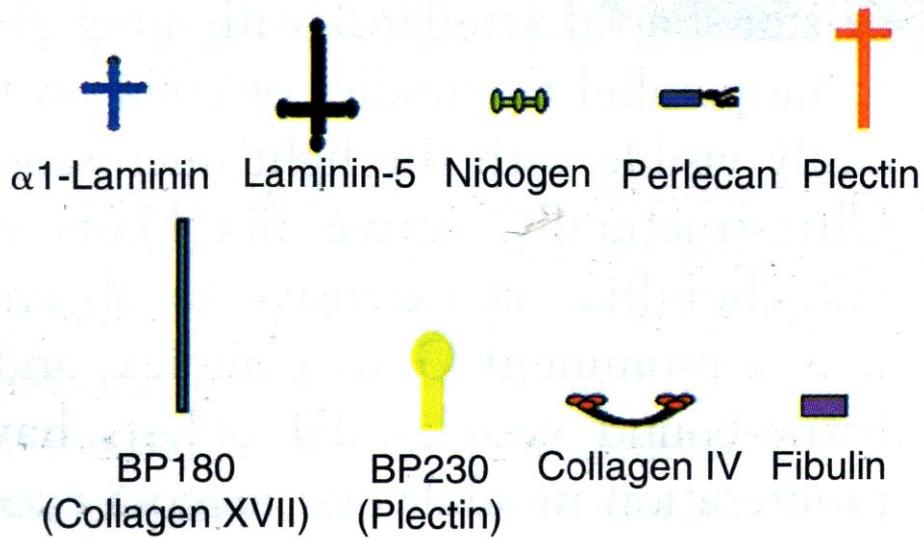

VIII. Oral Mucous Membrane

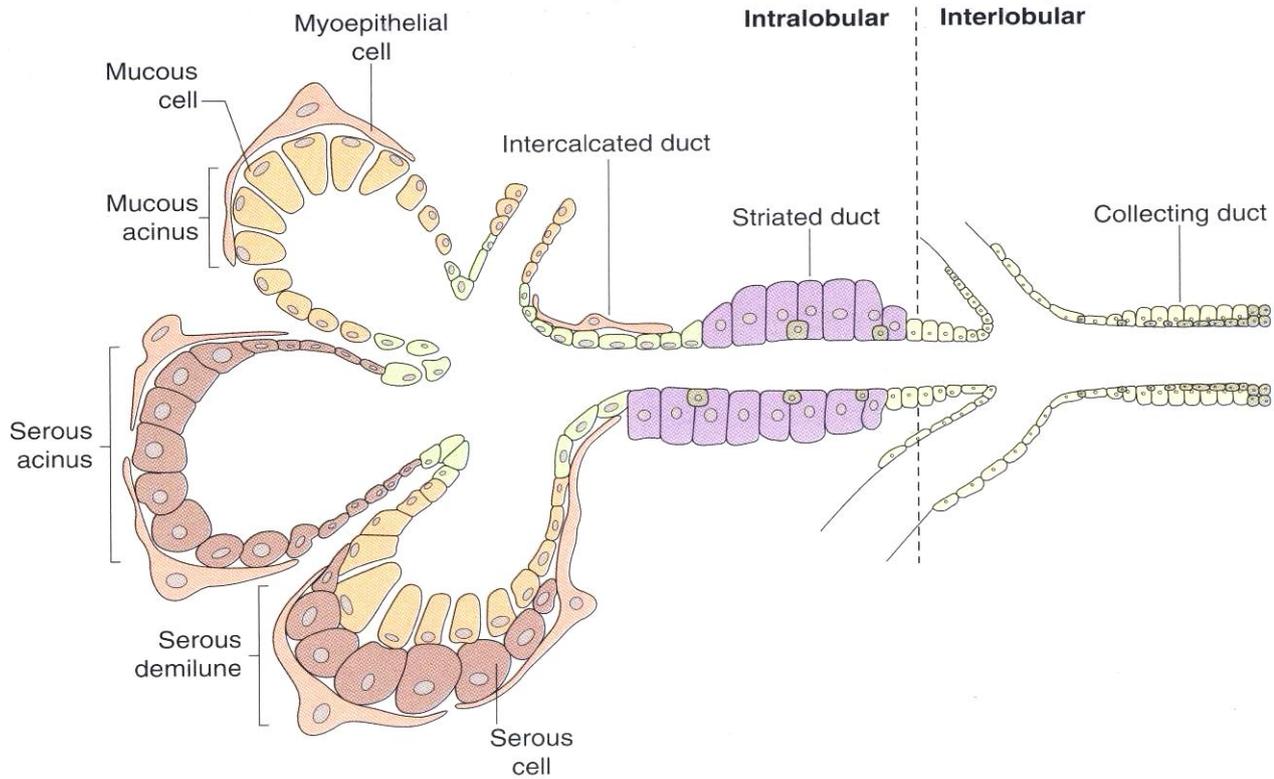

IX. Salivary Glands

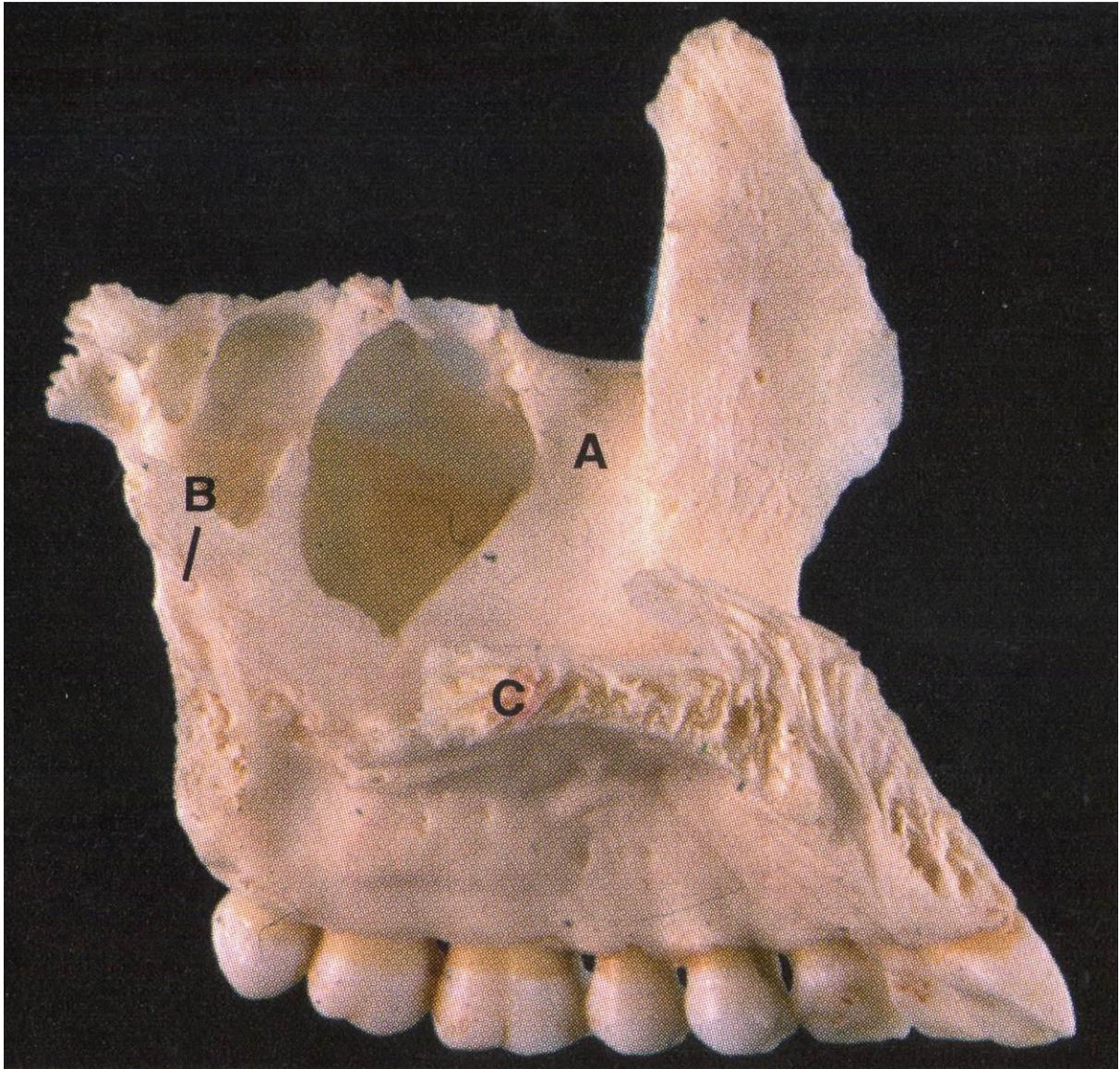

X. Maxillary

Sinus

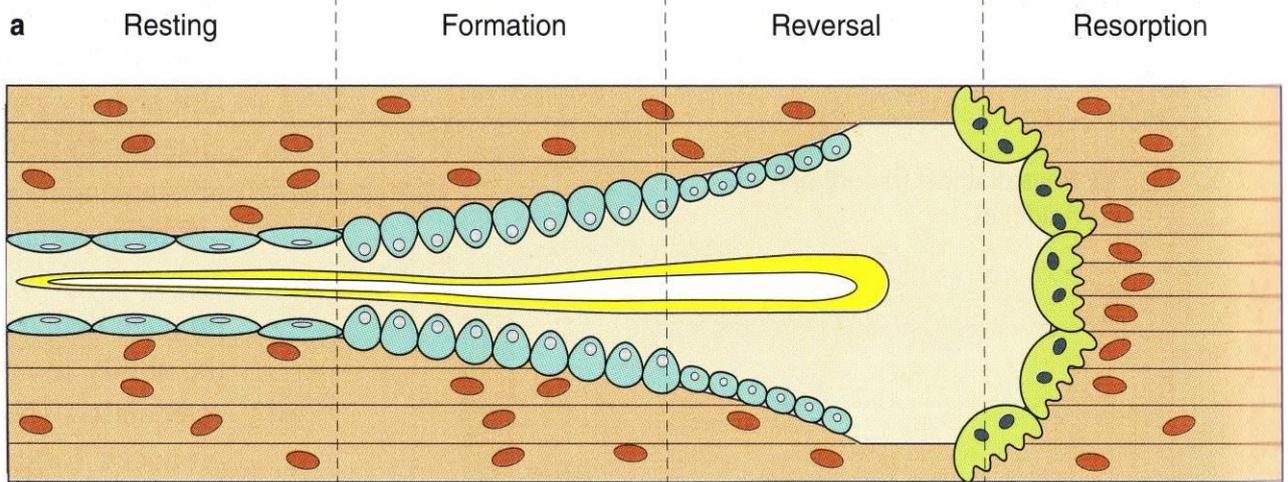

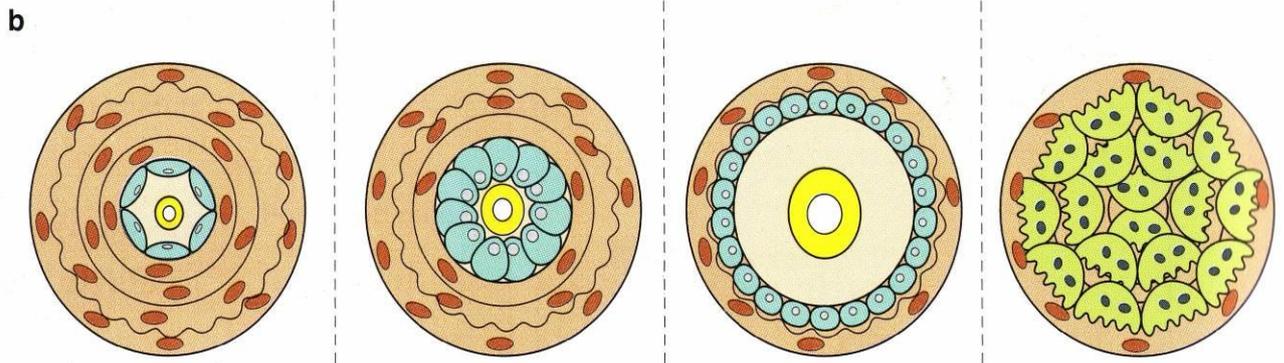

XI. Bone

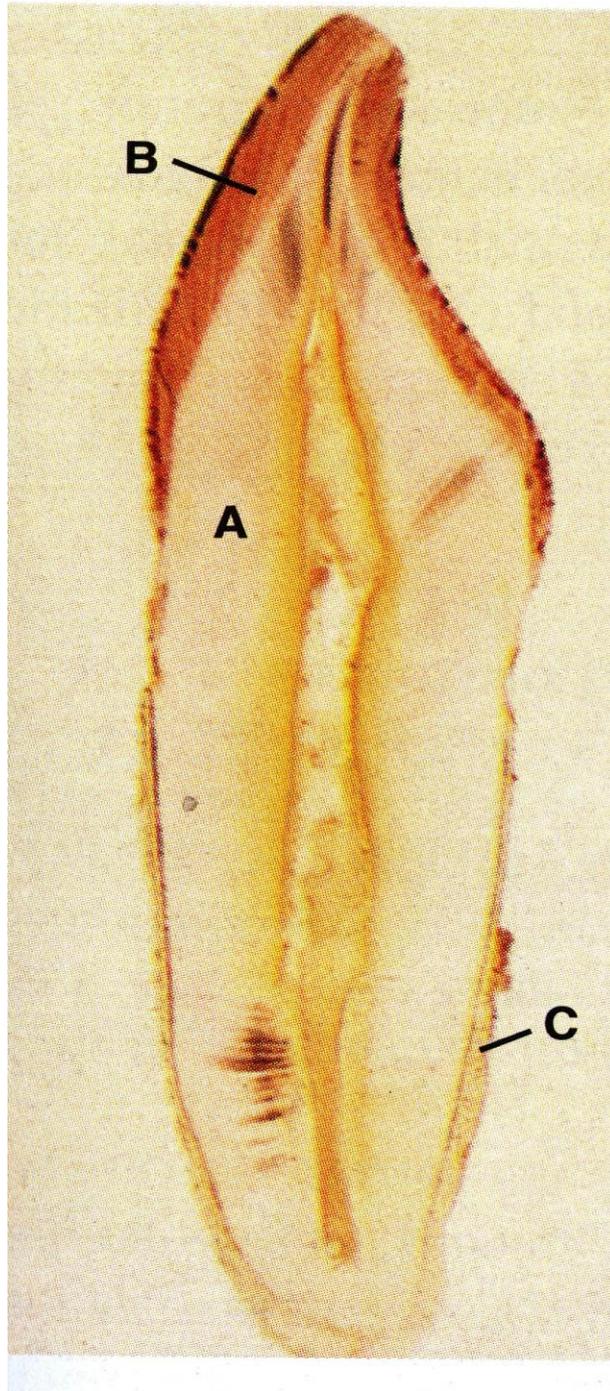

XII. Ground Section of Tooth

CE1. Osteocytes and Osteoblast



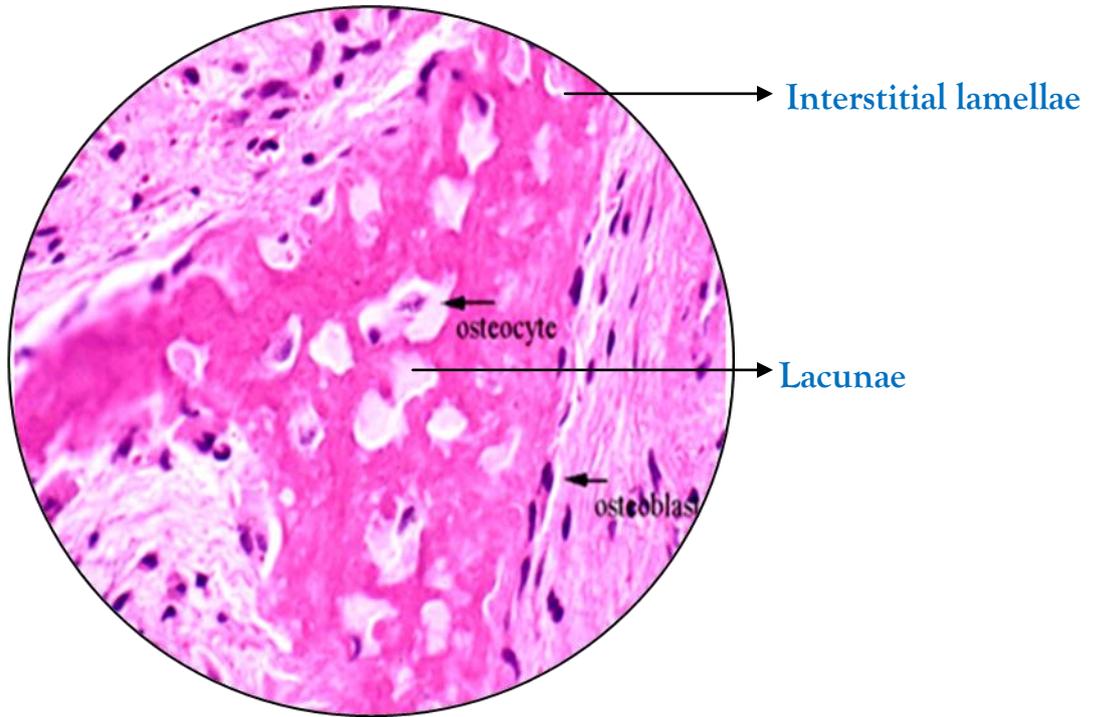

CE2. Cementocytes and Cementoblasts



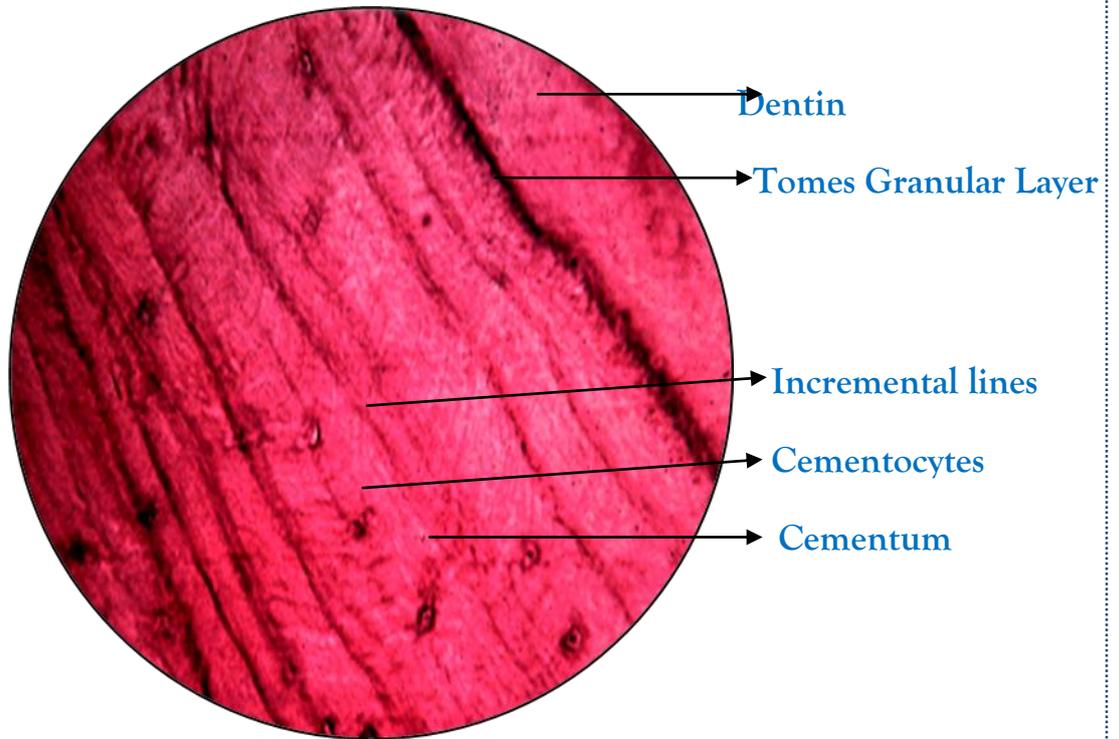

CE3. Ameloblasts and Odontoblasts



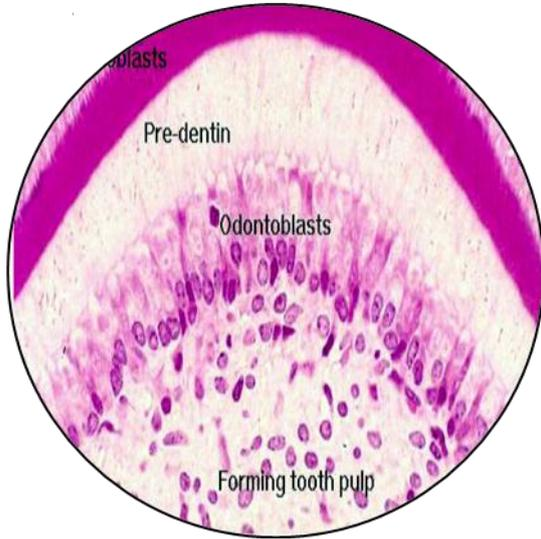

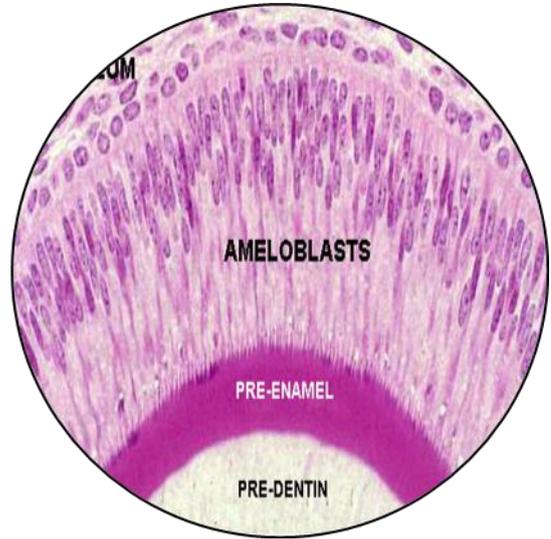

CE4. Fibrocytes and Fibroblasts



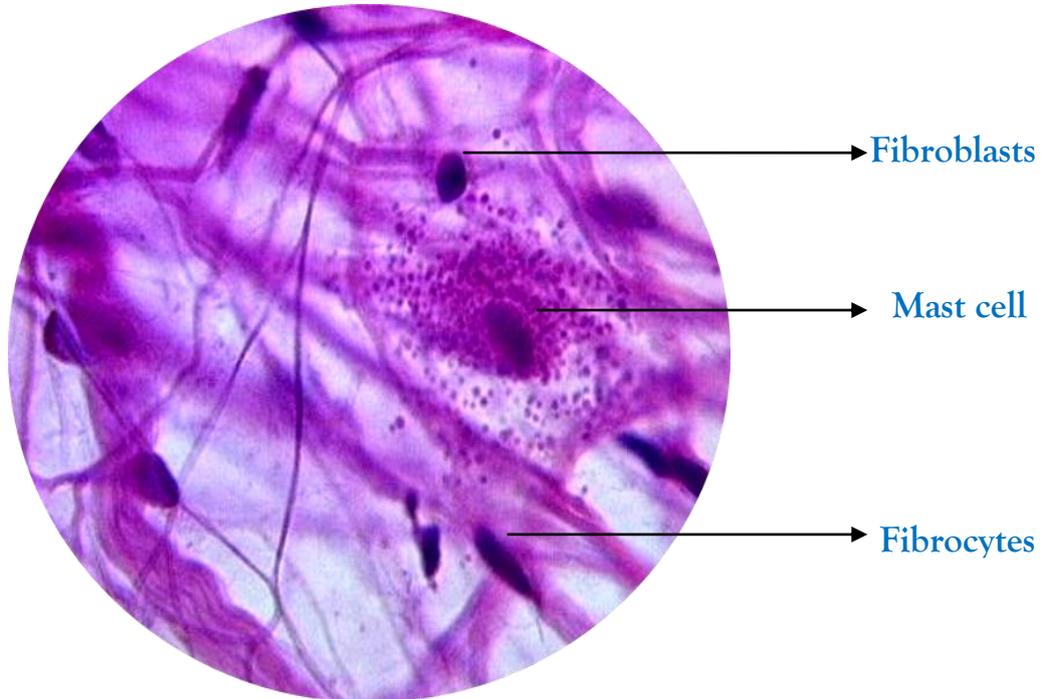

CE5. Plasma Cells



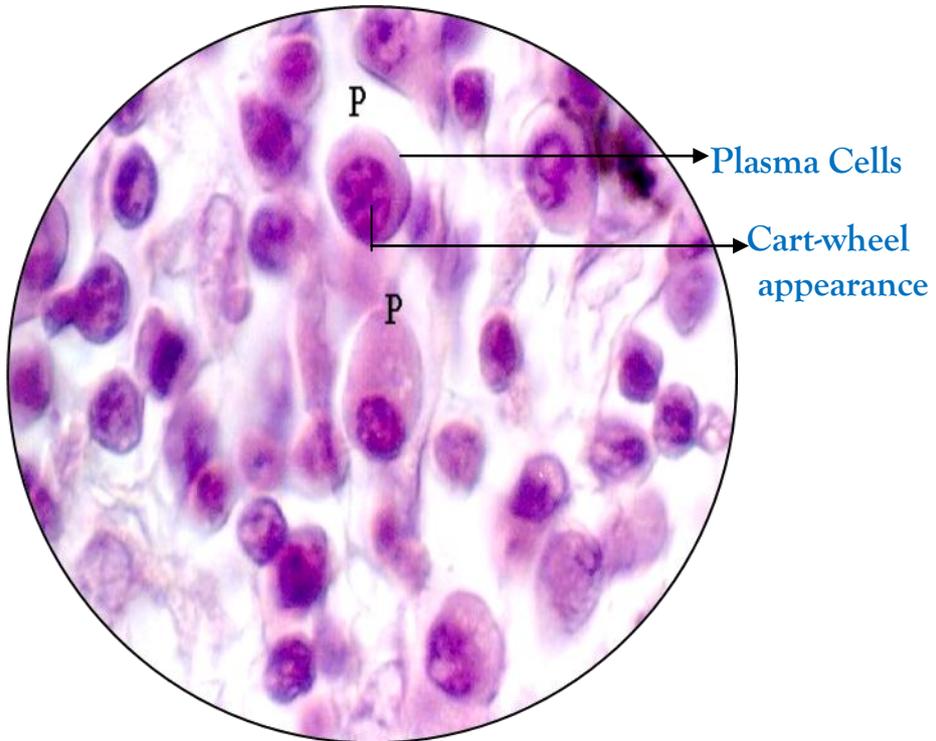

CE6. Giant Cells



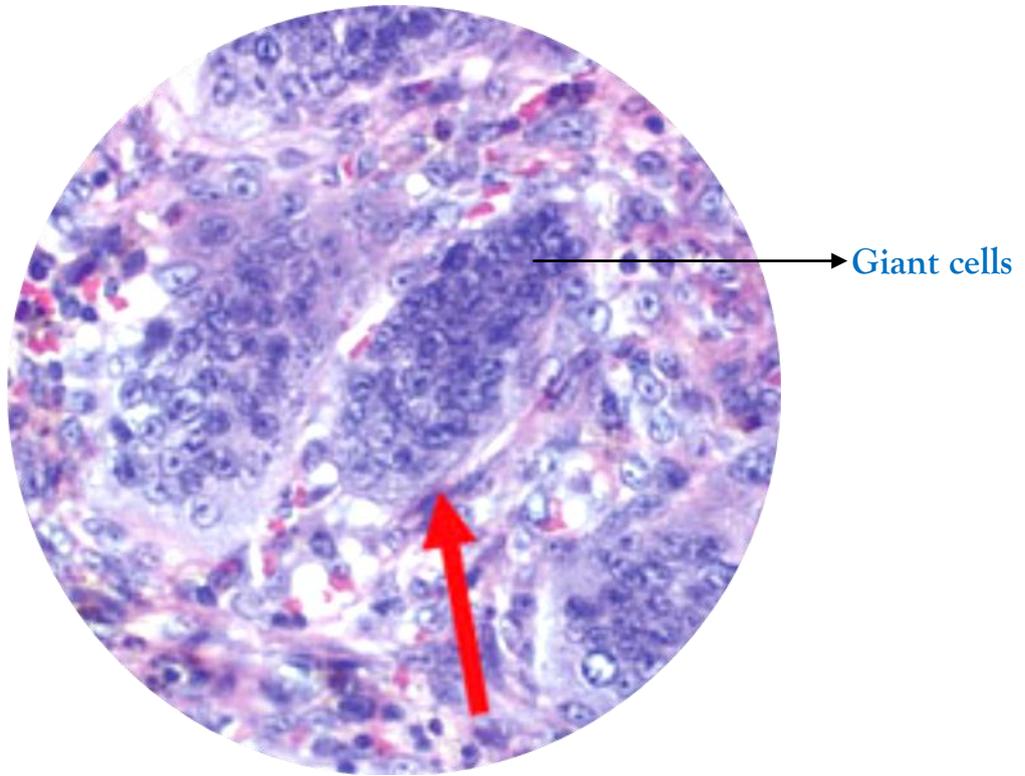

CE7. Mast cell



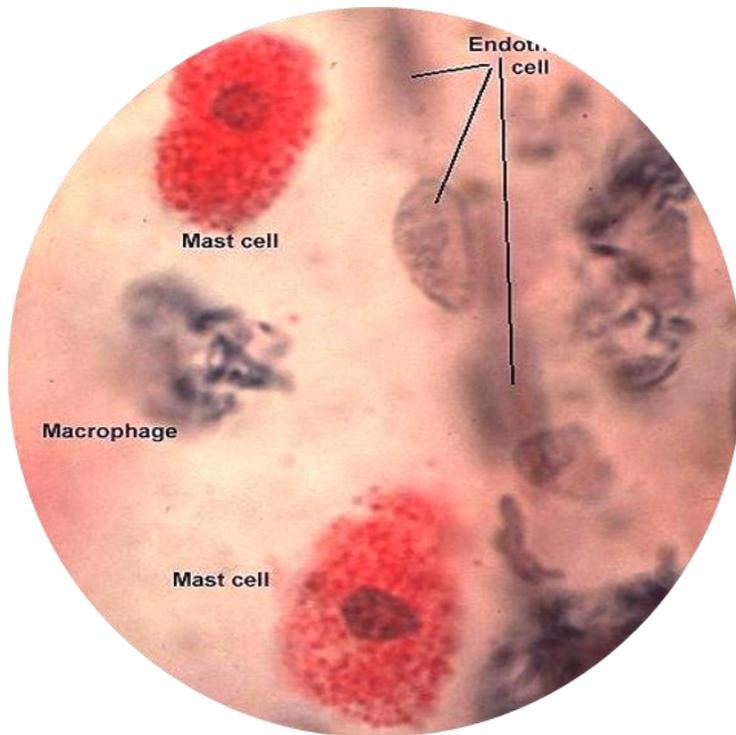

CE7. Mast Cells (Toluidine Blue Staining)



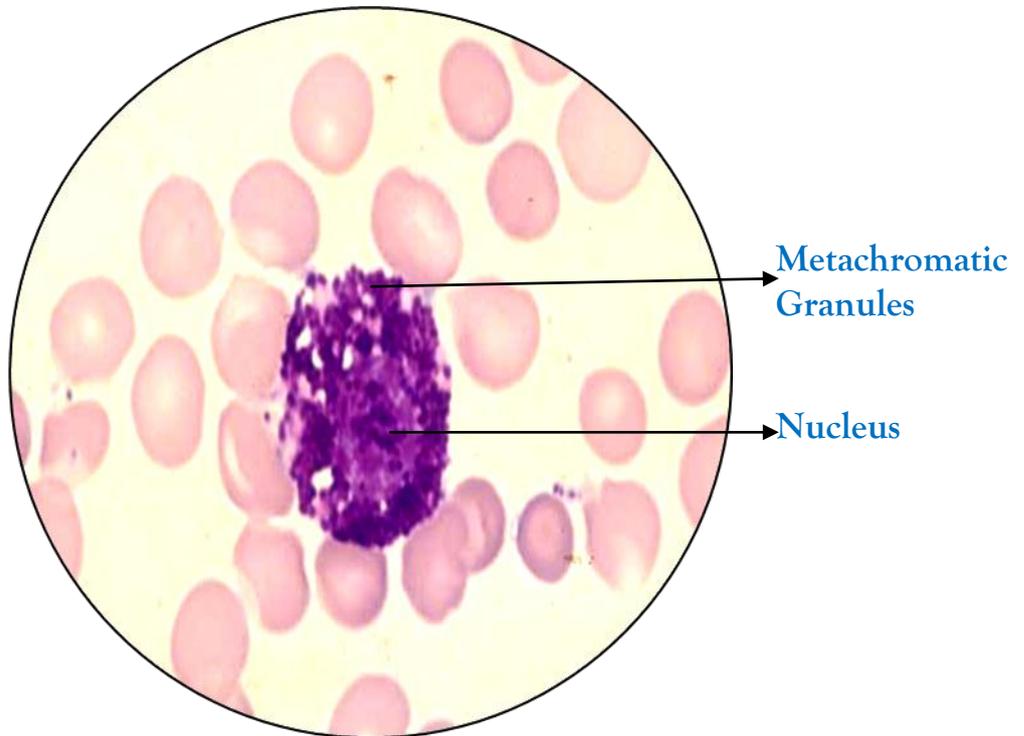

CE8. Peripheral Blood Film



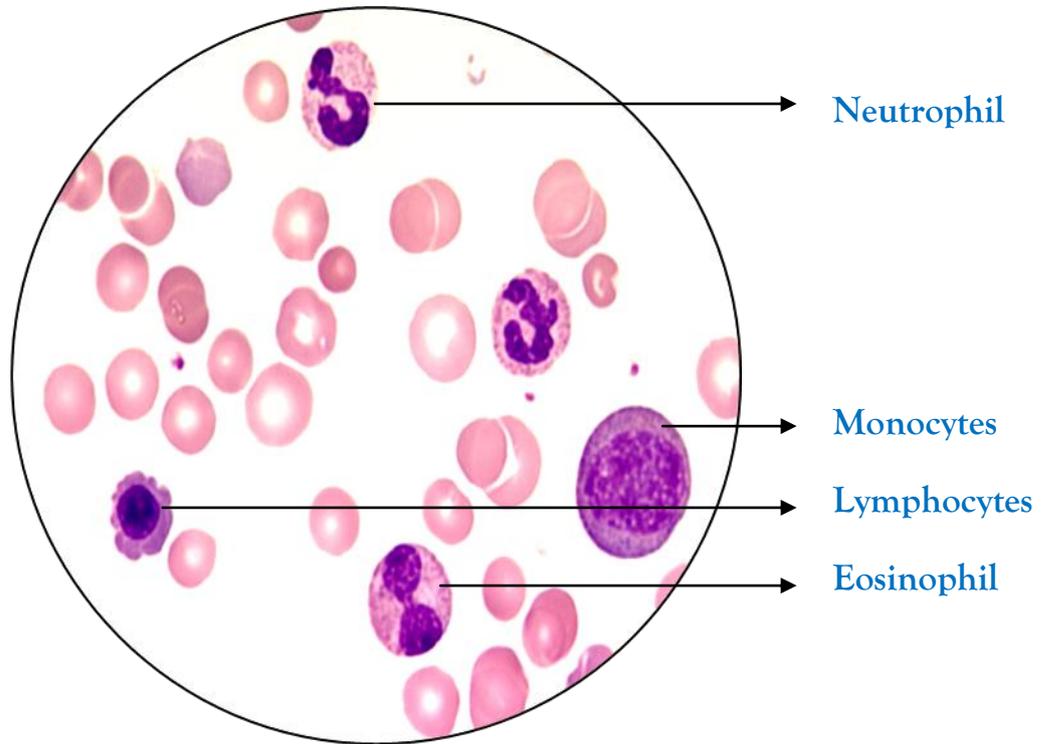

DT1. Bud Stage



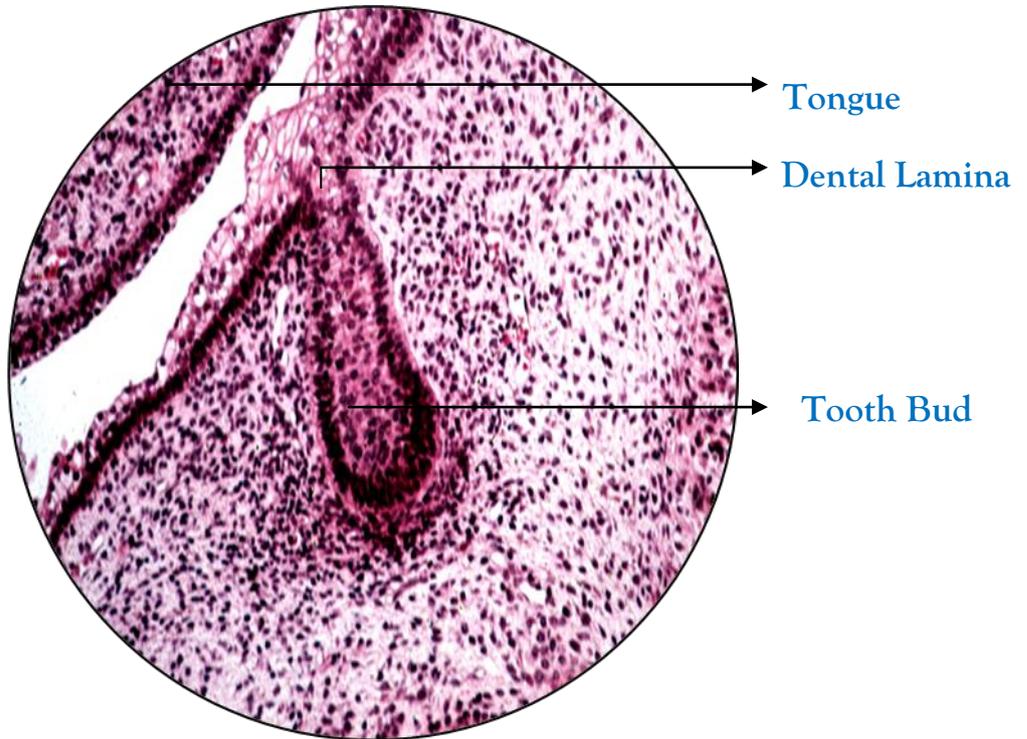

DT2. Late Bud Stage



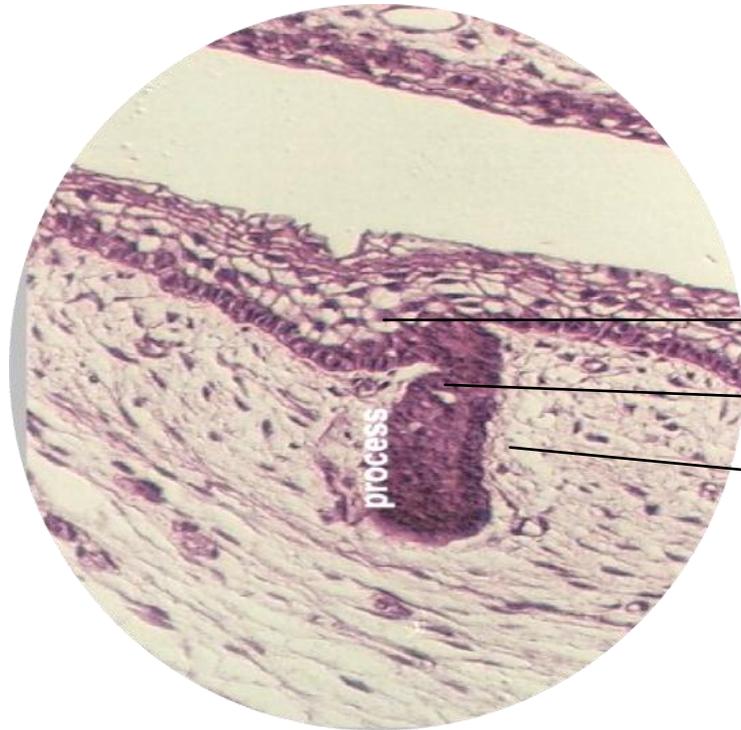

Dental Lamina

Enamel Organ

Condensation of Ectomesenchyme



DT2. Cap Stage



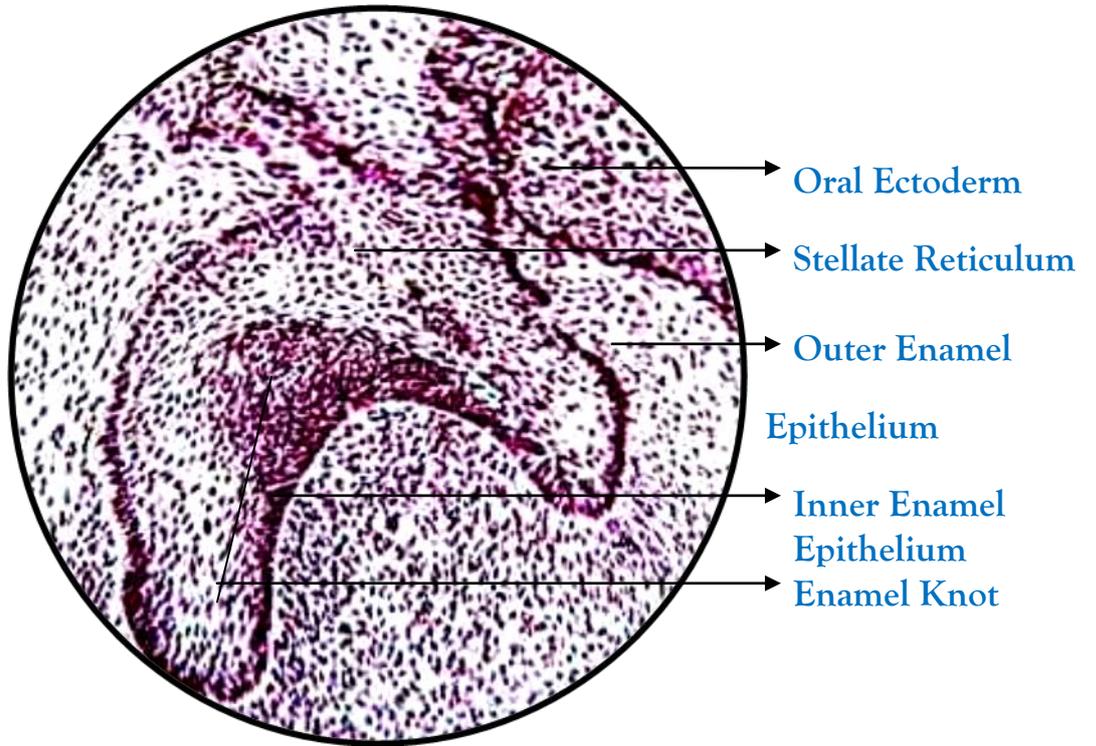

DT3. Early Bell Stage



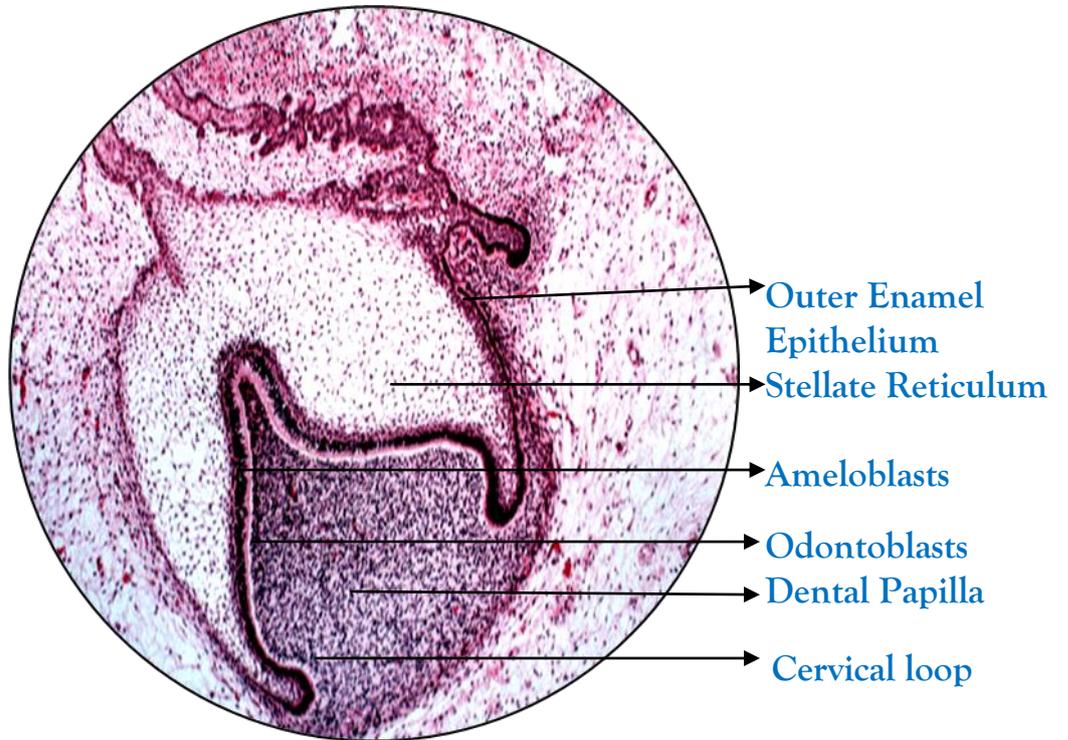

DT5. Development of Roots



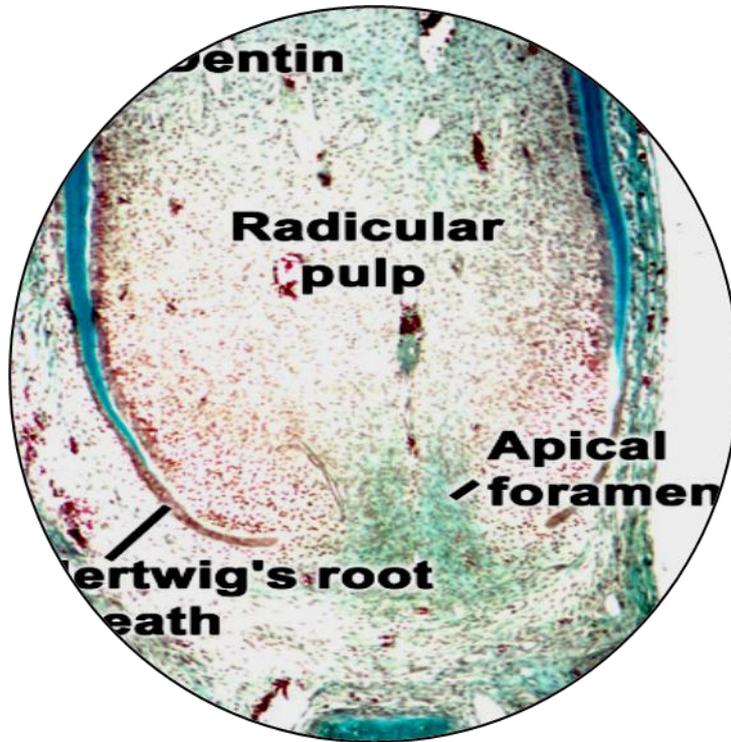

DT6. Enamel Knot, Cord & Navel



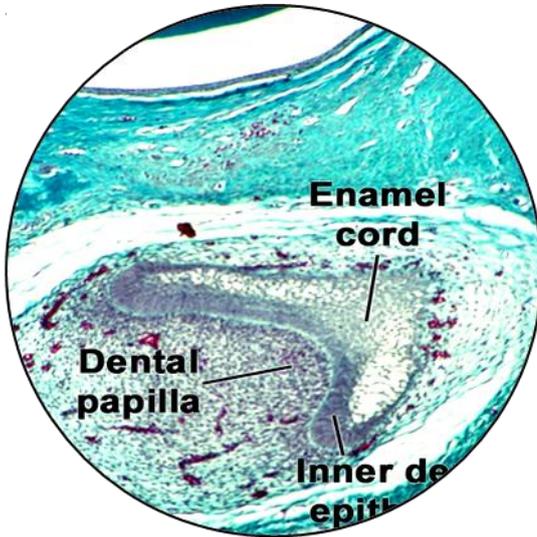

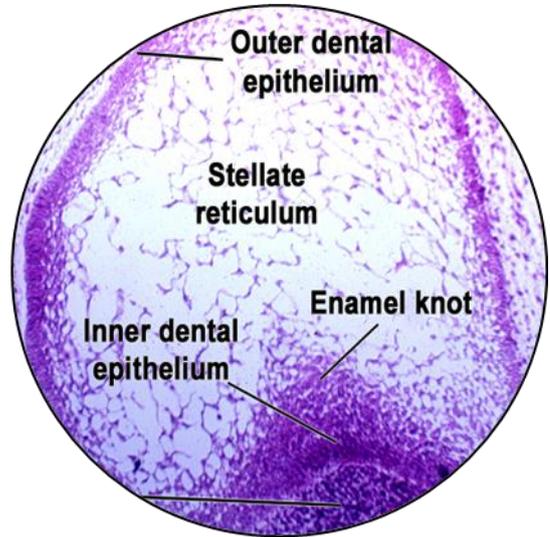

DT7. Enamel Niche



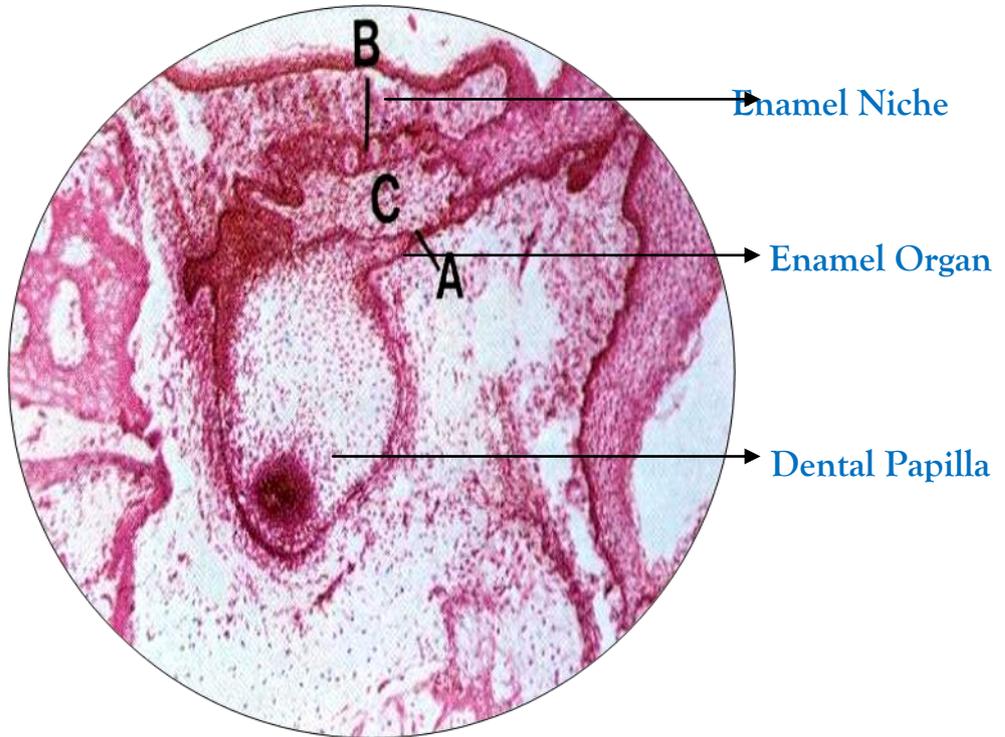

E1. Enamel Rods



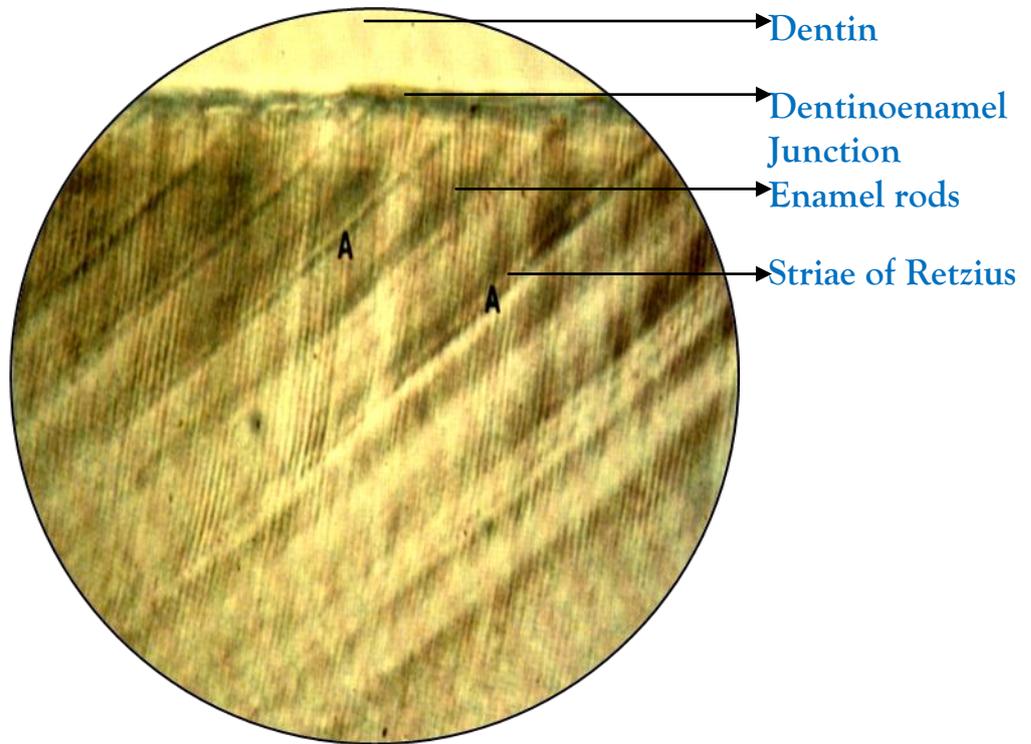

E2. Cross Striations



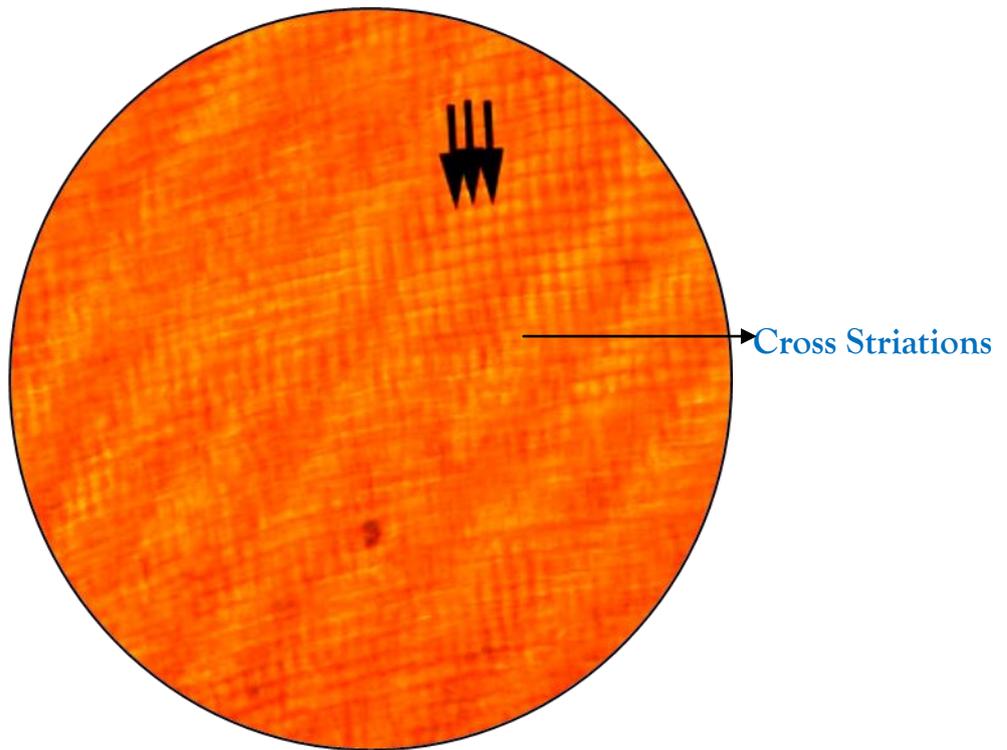

E3. Incremental Lines of Retzius (Cusp Tips)



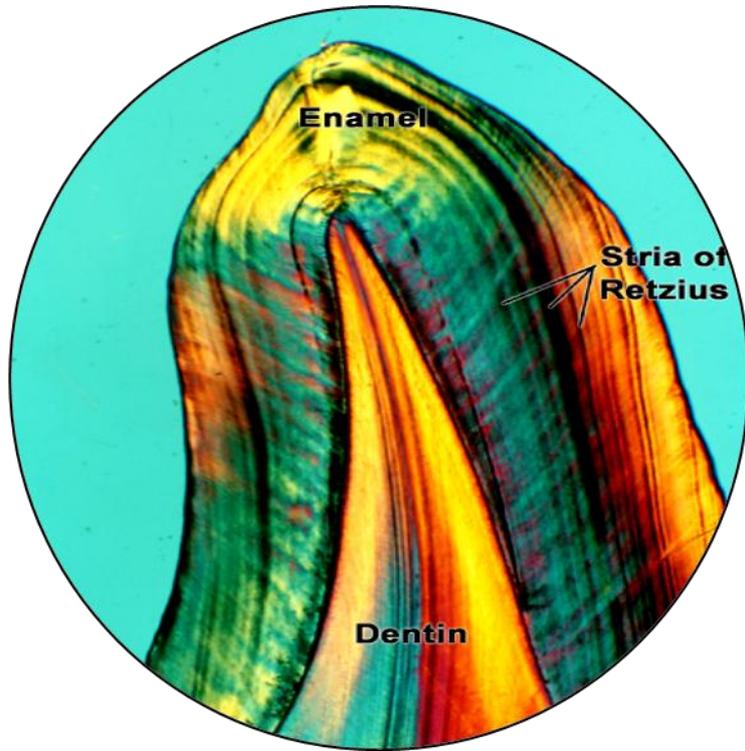

E4. Incremental Lines of Retzius (Cervix)



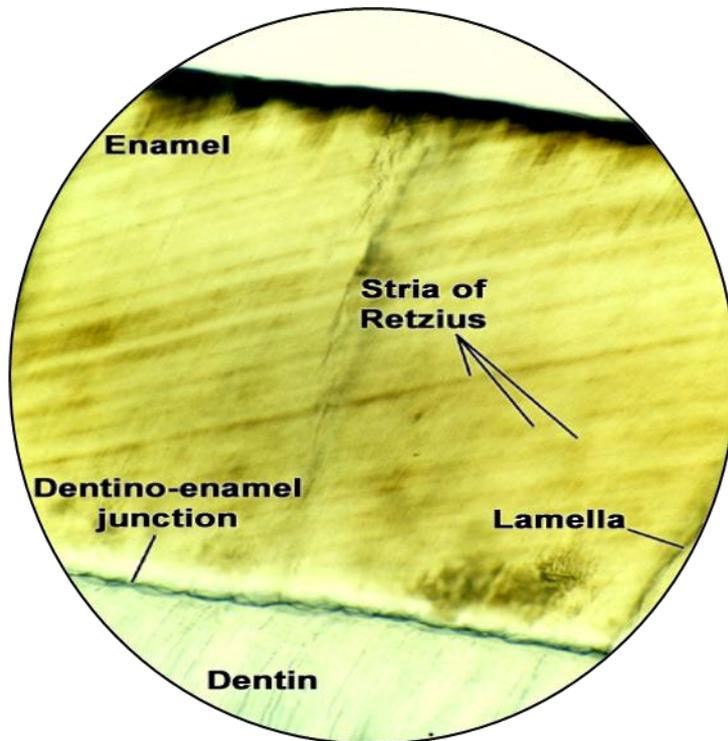

E5. Neonatal Line



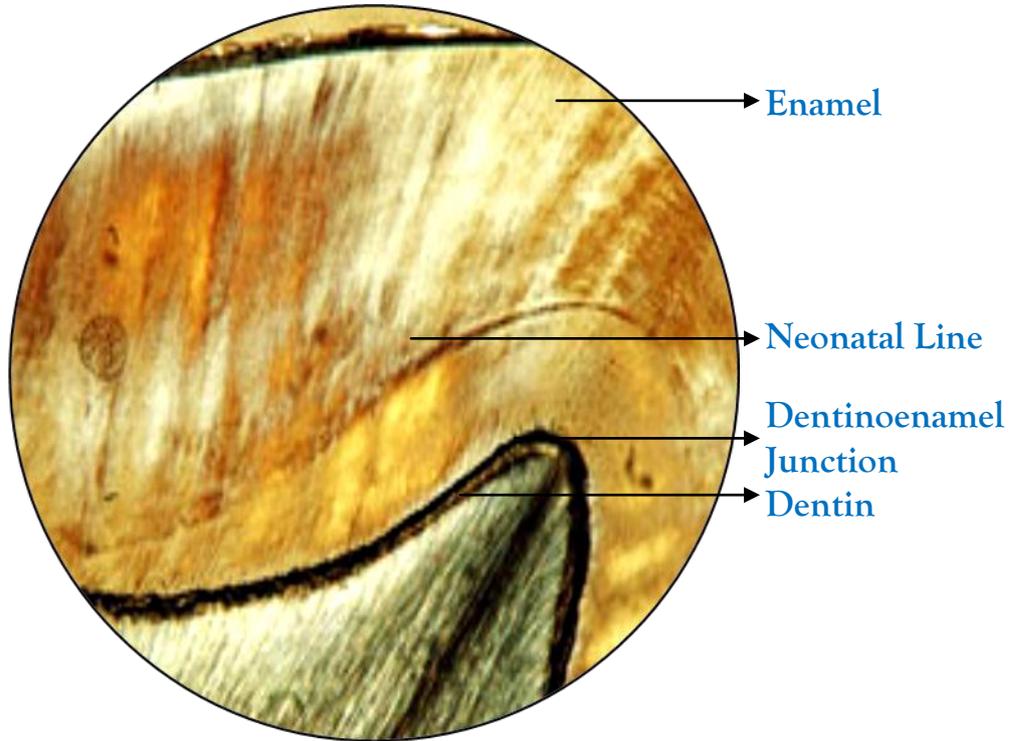

E6. Enamel Tufts and Lamellae



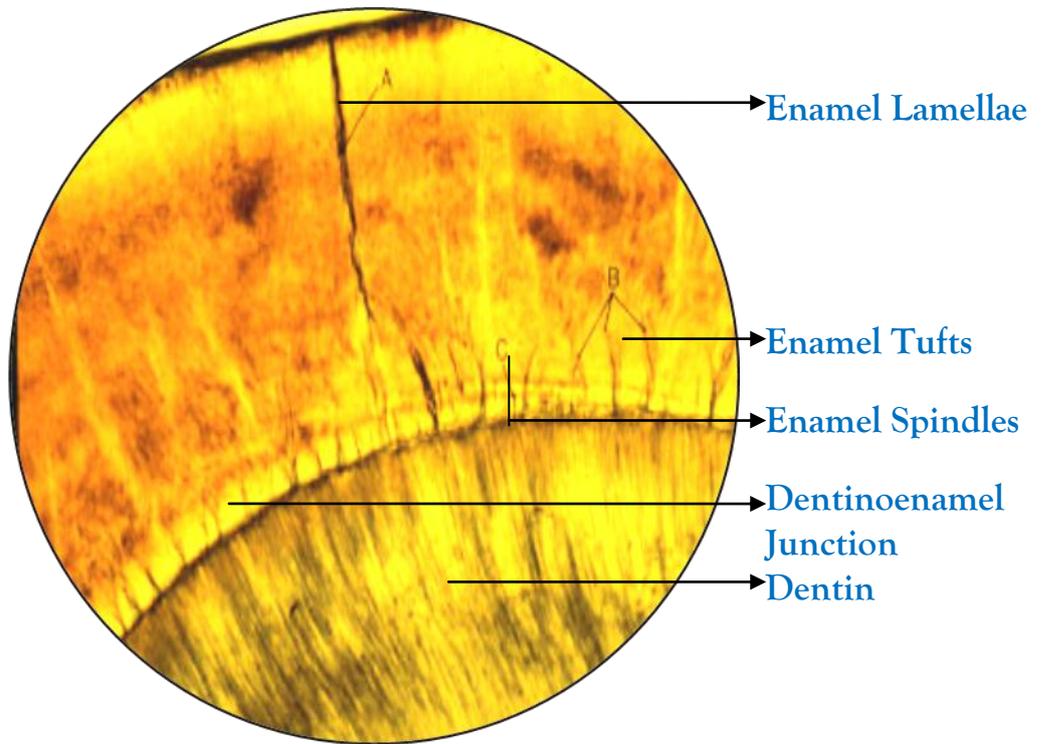

E7. Enamel Spindles



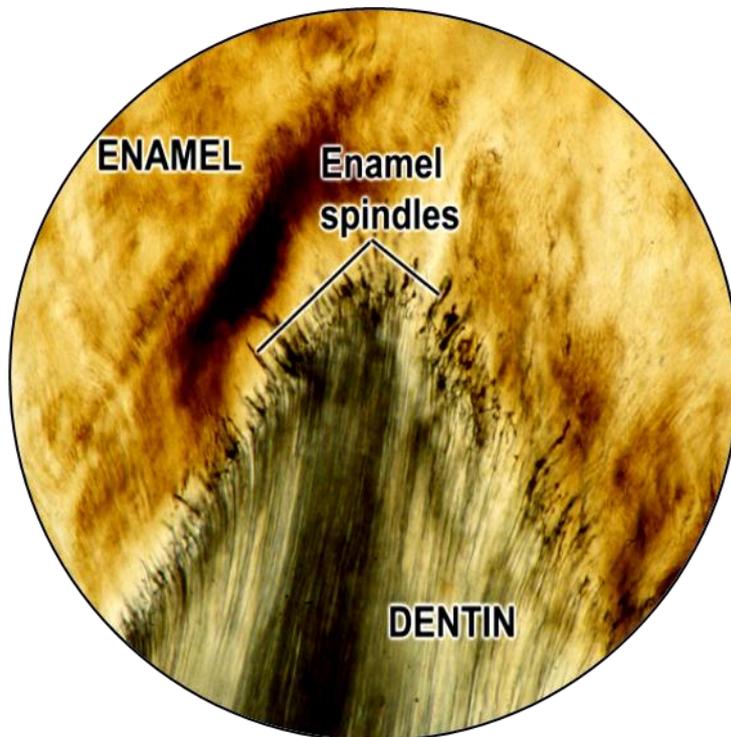

E8. Gnarled Enamel



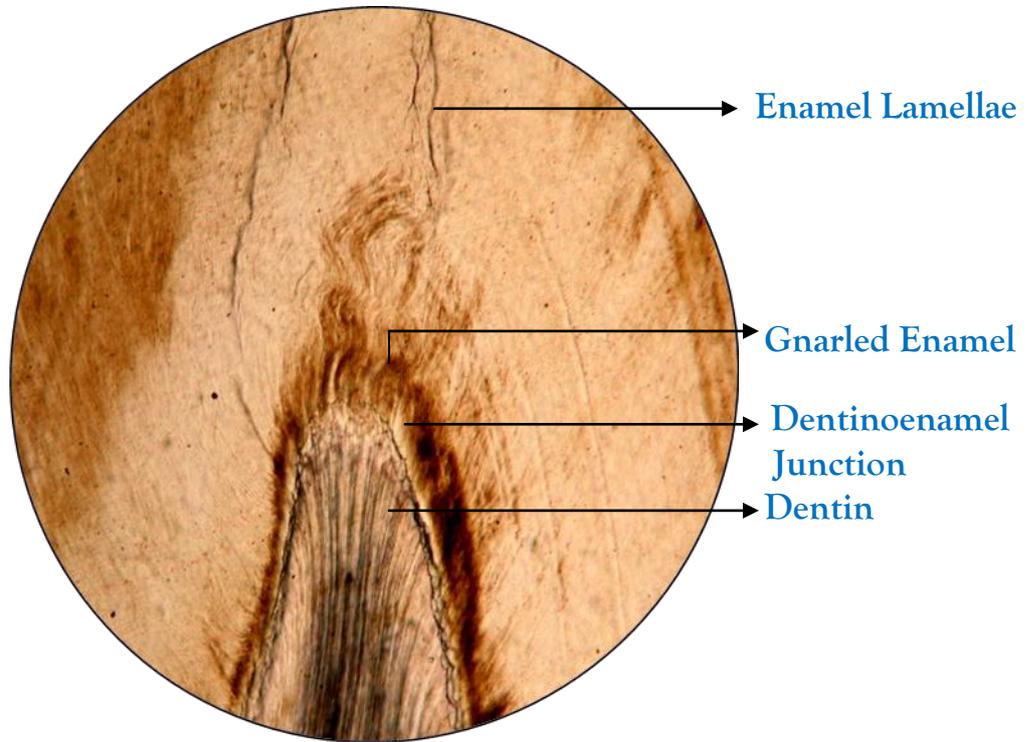

E9. Hunter-Schreger Bands



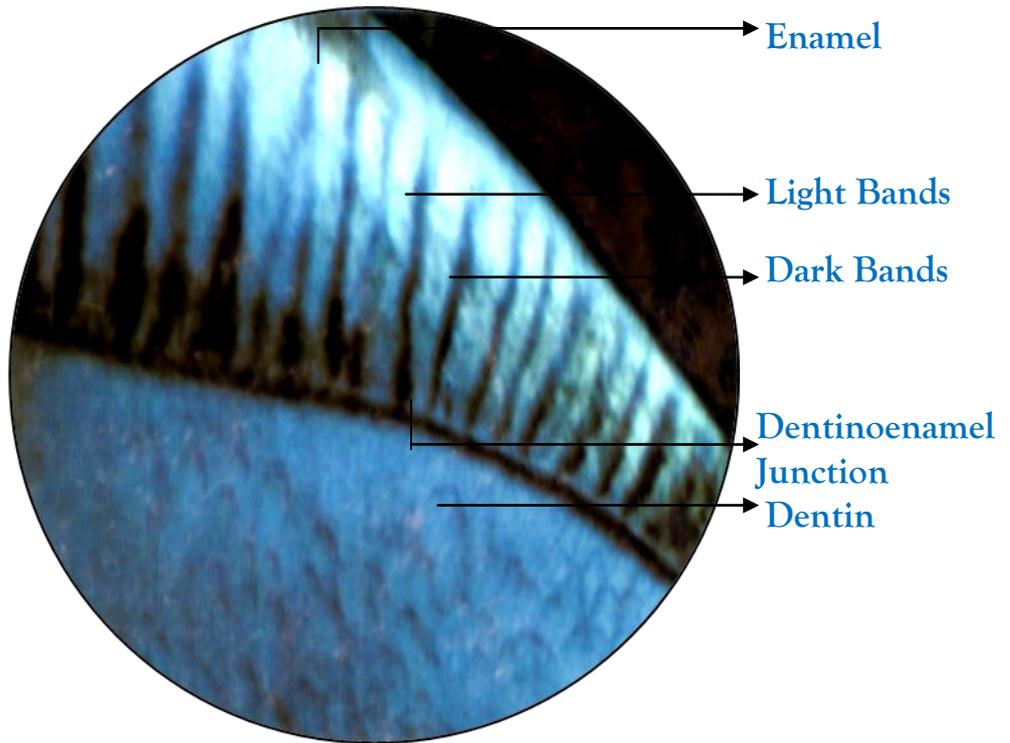

D1. DentinoEnamel Junction



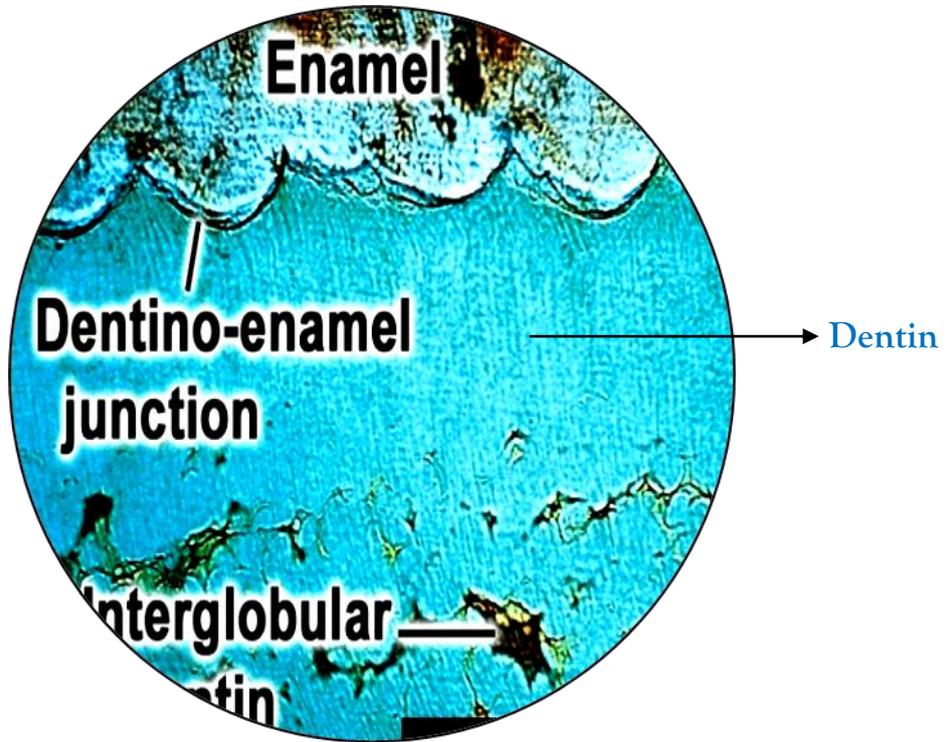

D2. Primary Curvatures of Dentinal Tubules



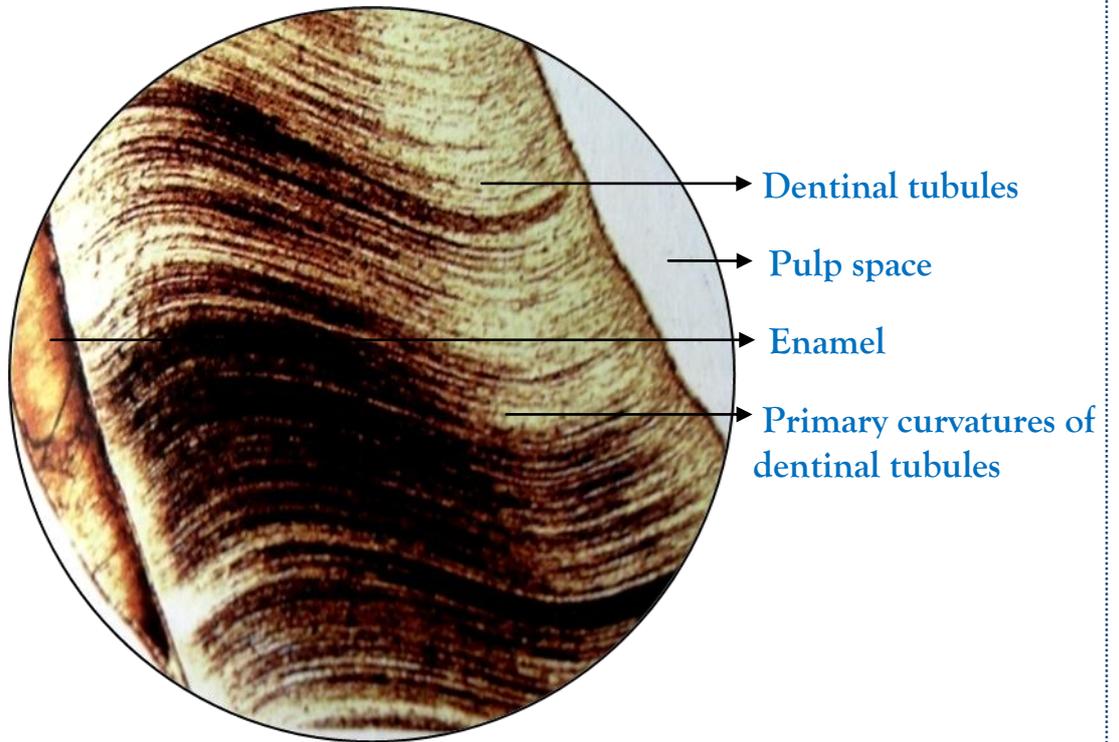

D3. Secondary Curvatures of Dentinal Tubules



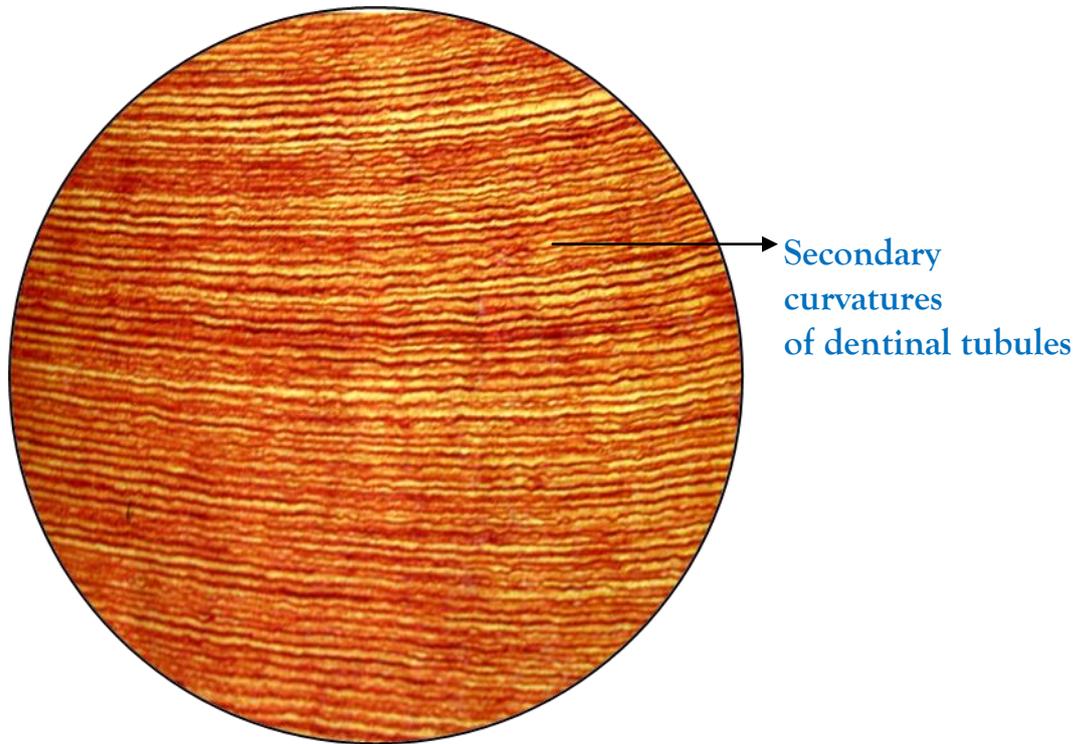

D4. Primary and Secondary Dentin



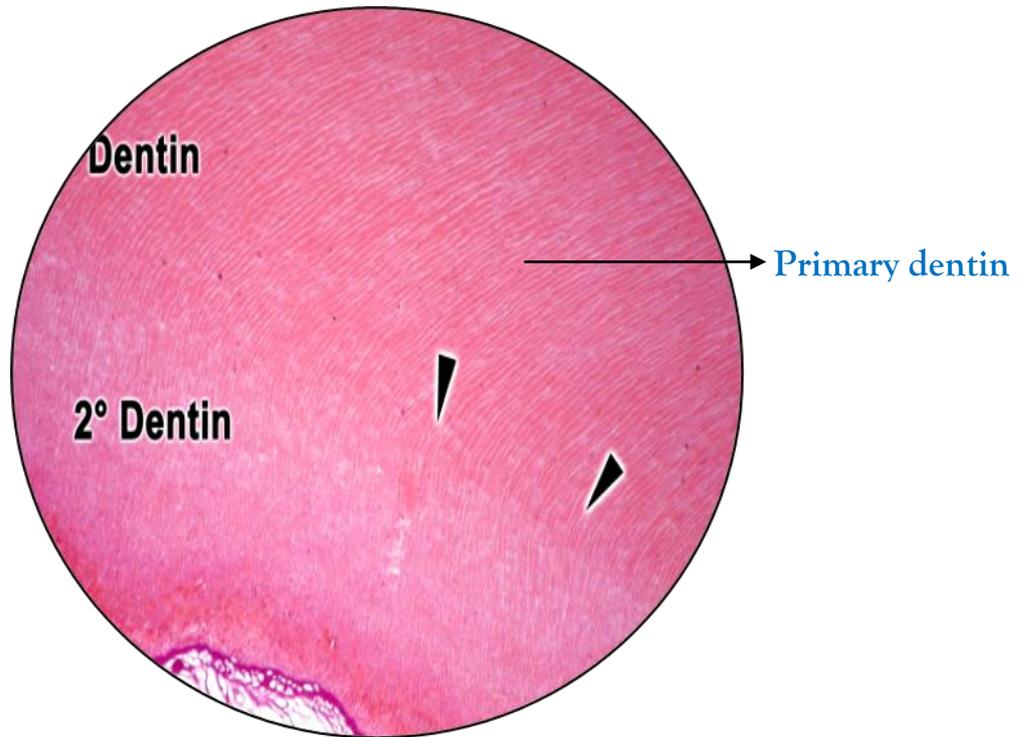

D5. Incremental Lines of Von-Ebner



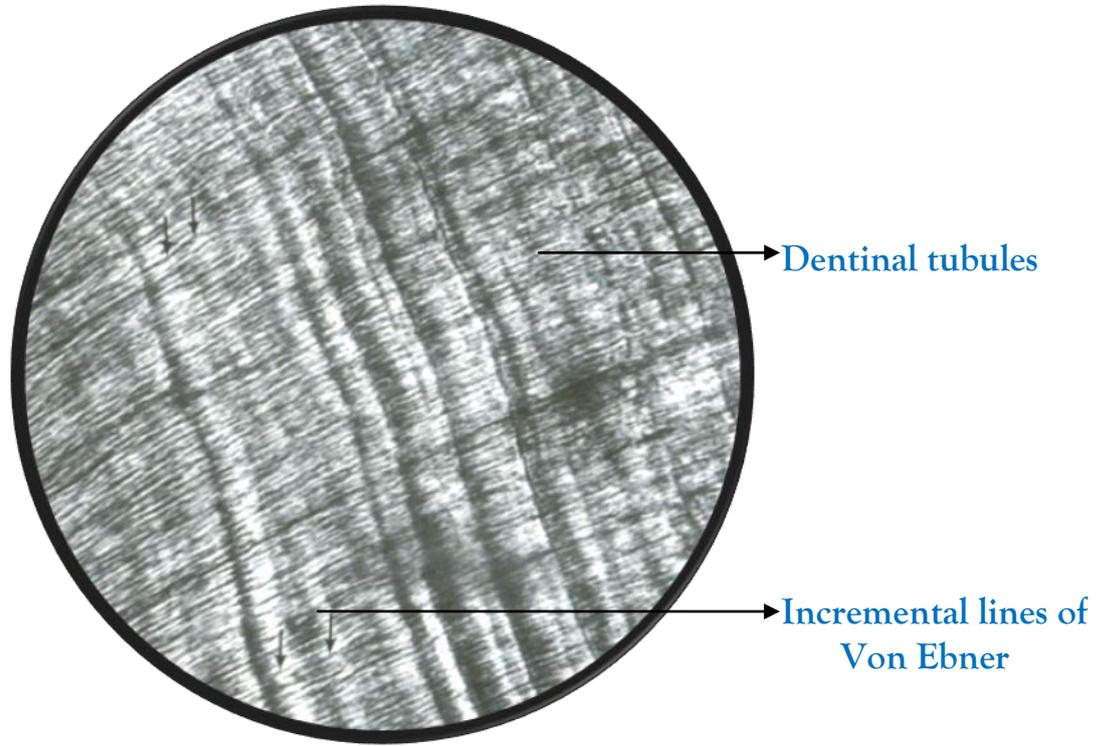

D6. Contour Lines of Owen



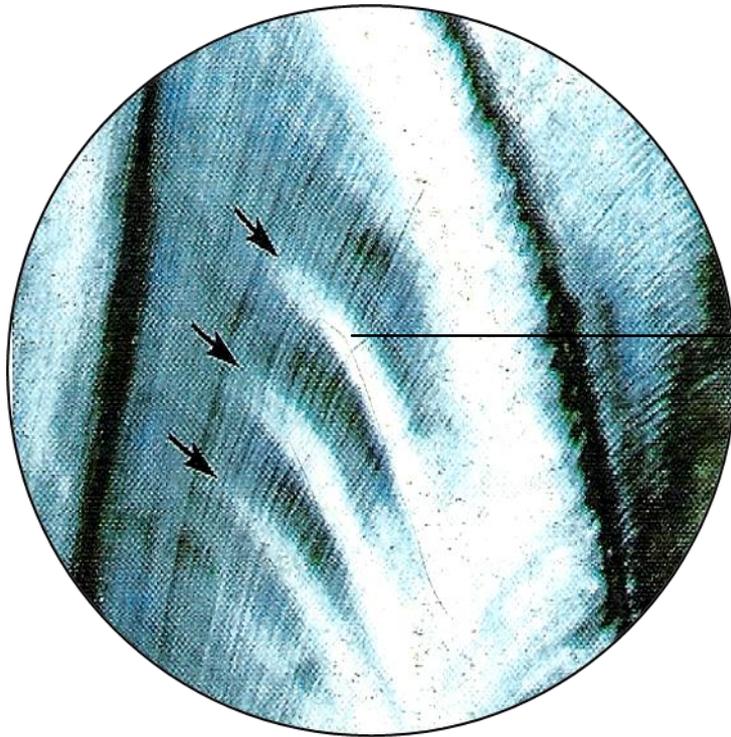

Contour lines of Owen



D7. Neonatal Line of Dentin



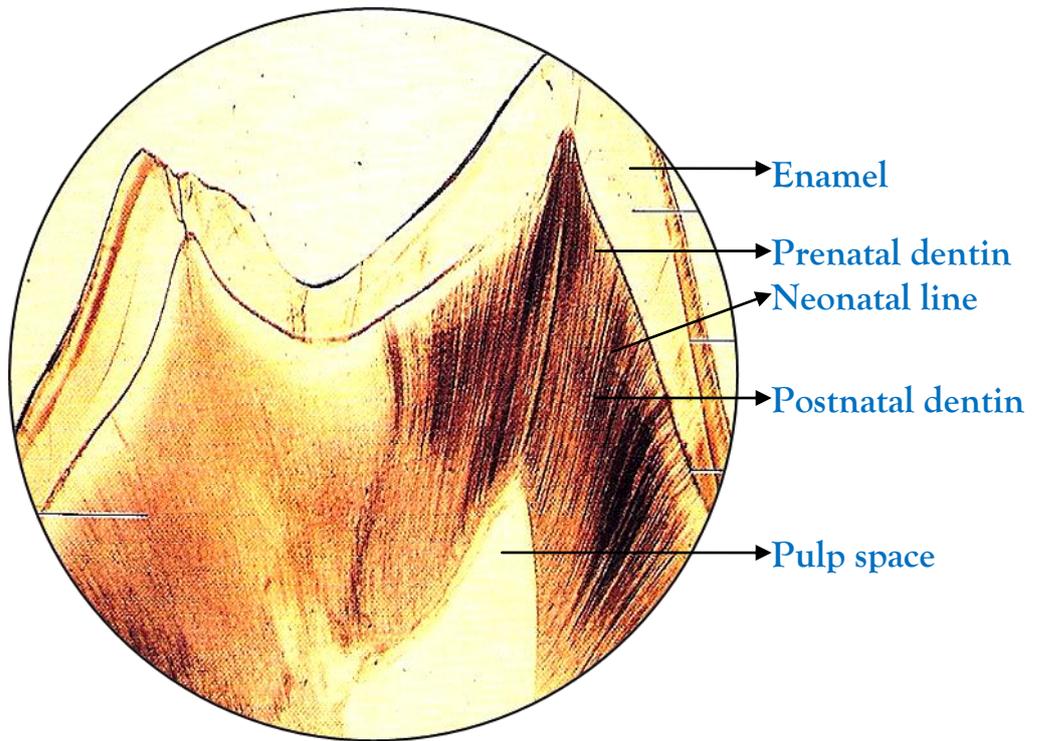

D8. Interglobular Dentin



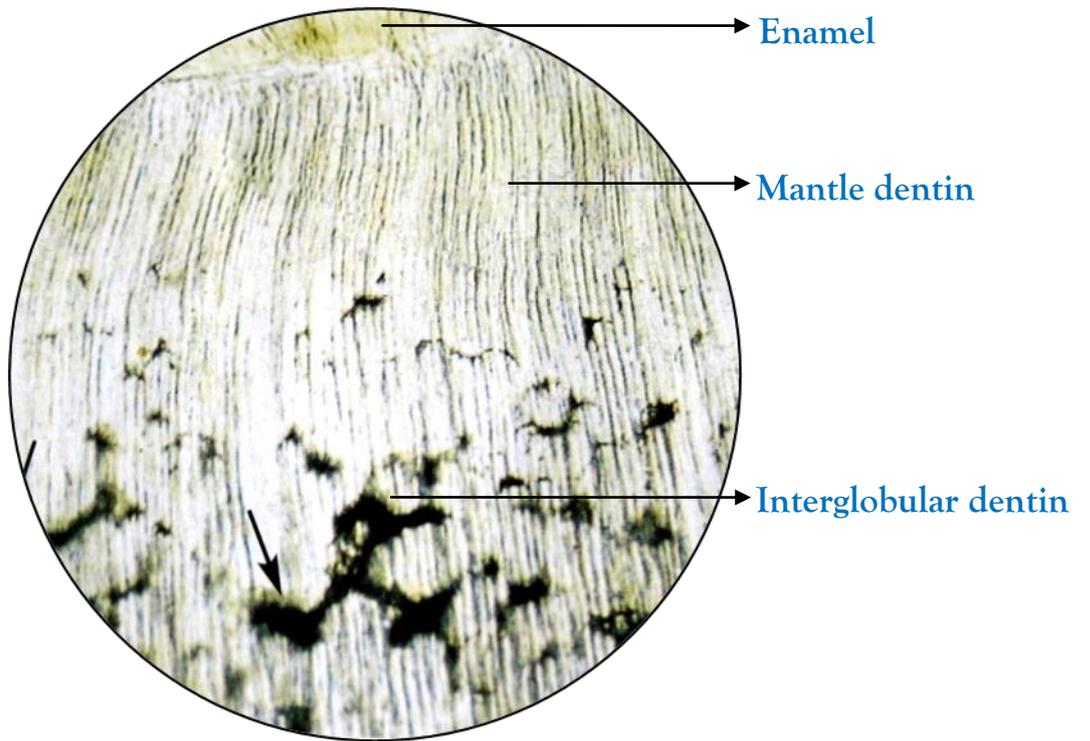

D9. Tomes Granular Layer



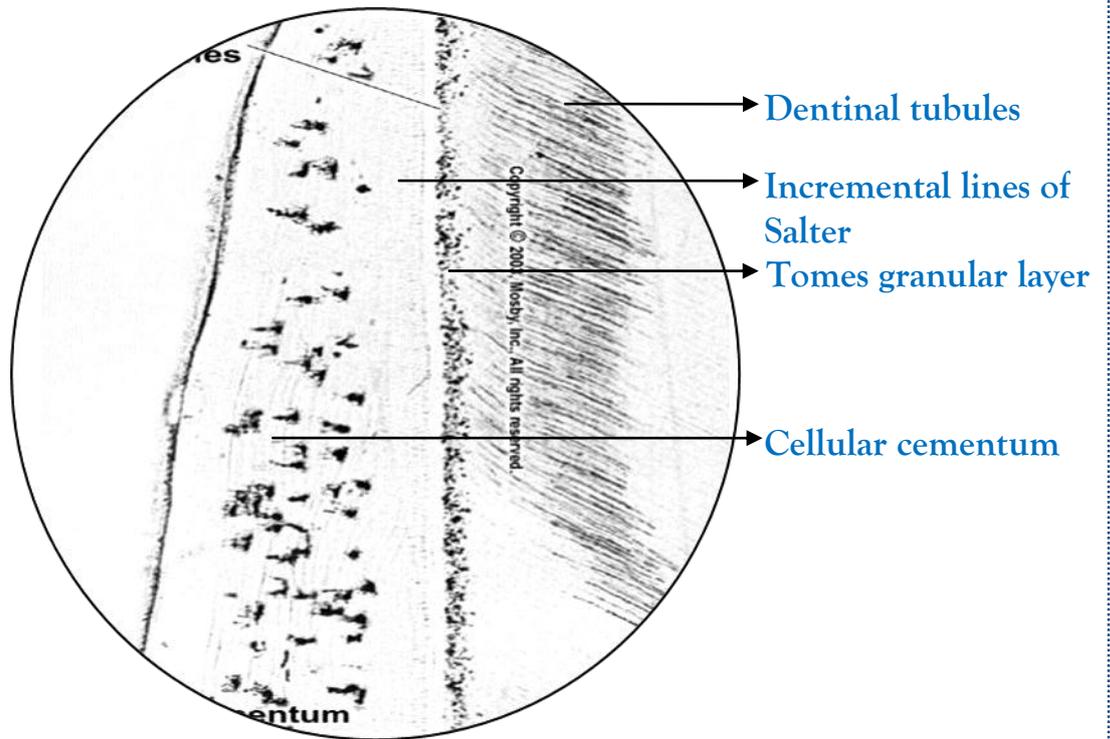

D10. Transparent Dentin



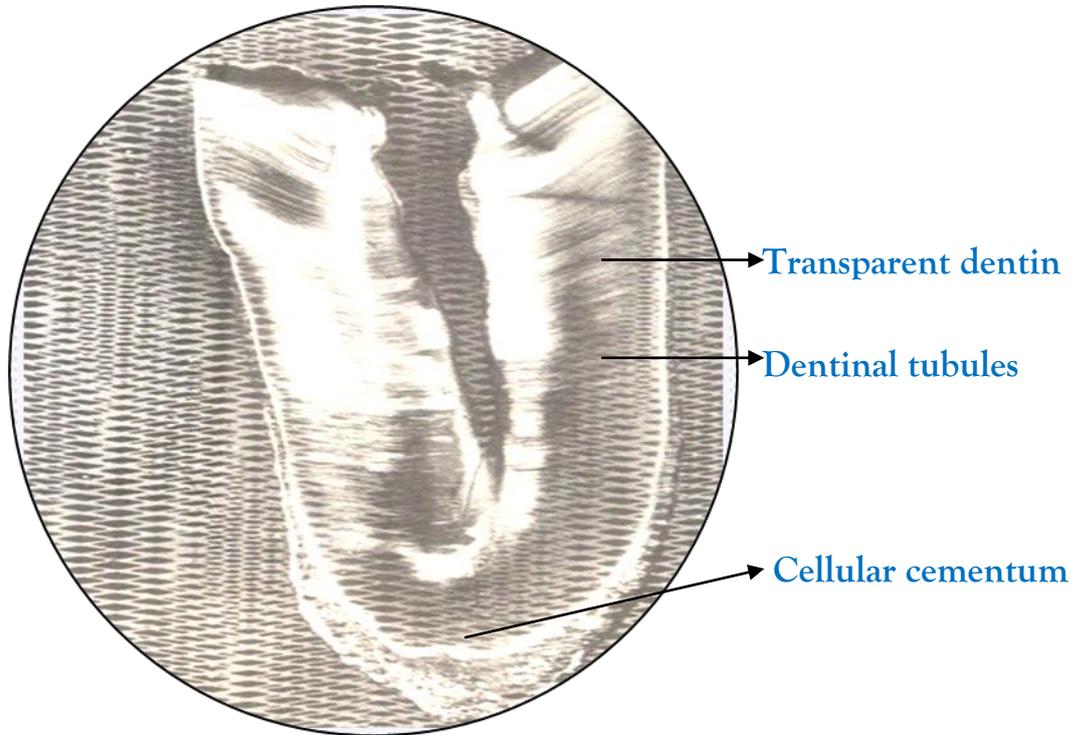

D11. Dead Tracts and Reparative Dentin



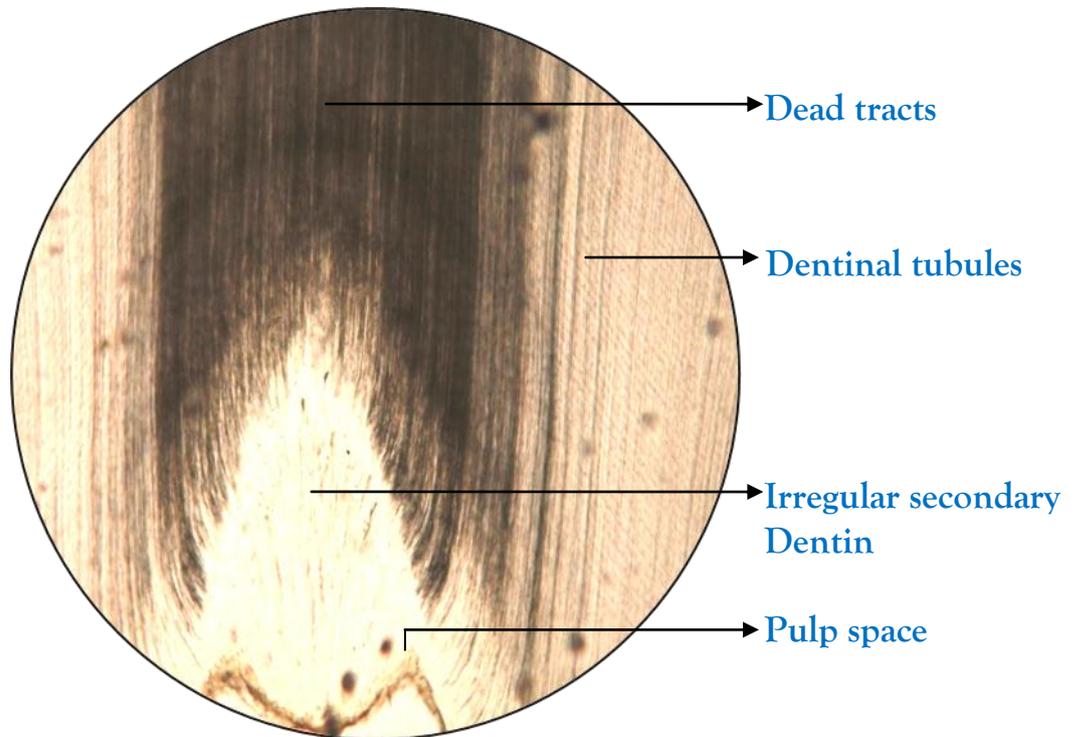

D12. Transverse Section of Dentinal Tubules



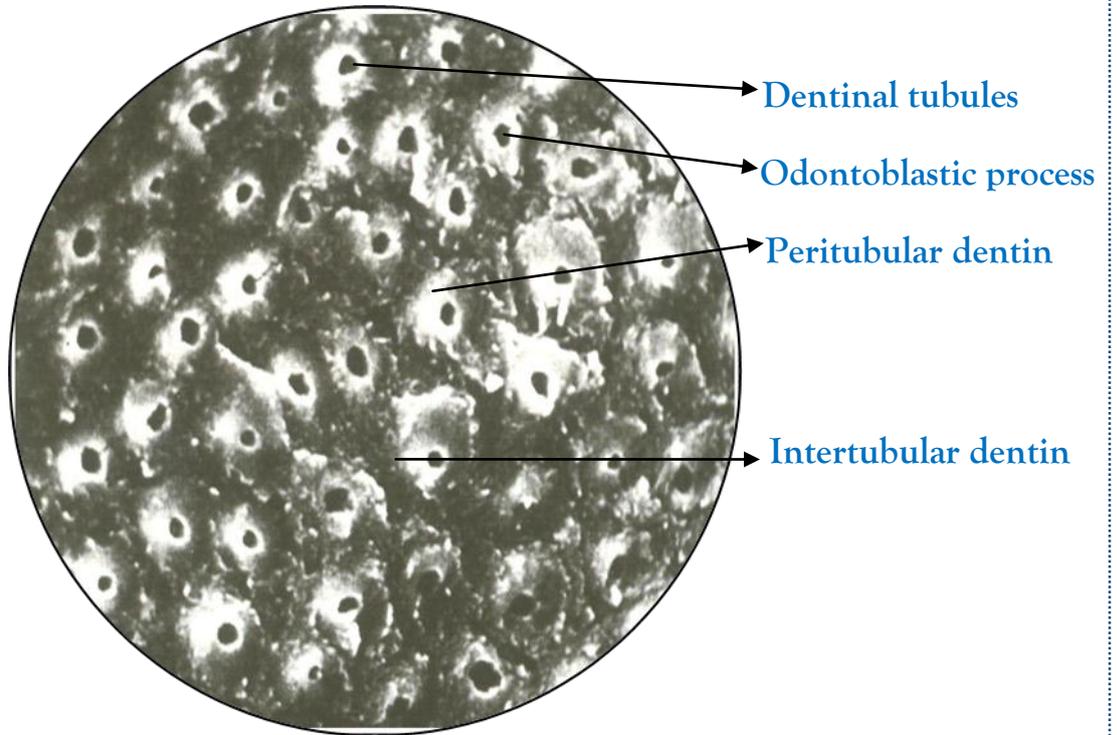

D13. "Y" Shaped Branching of Dentinal Tubules



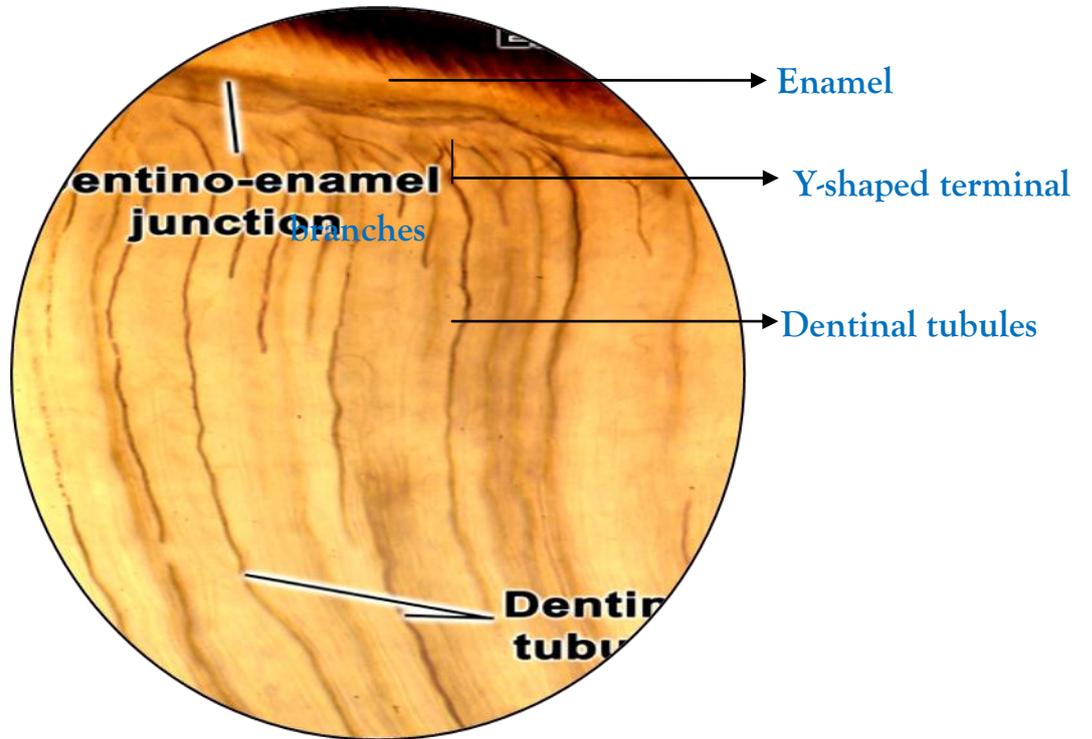

D14. Predentin



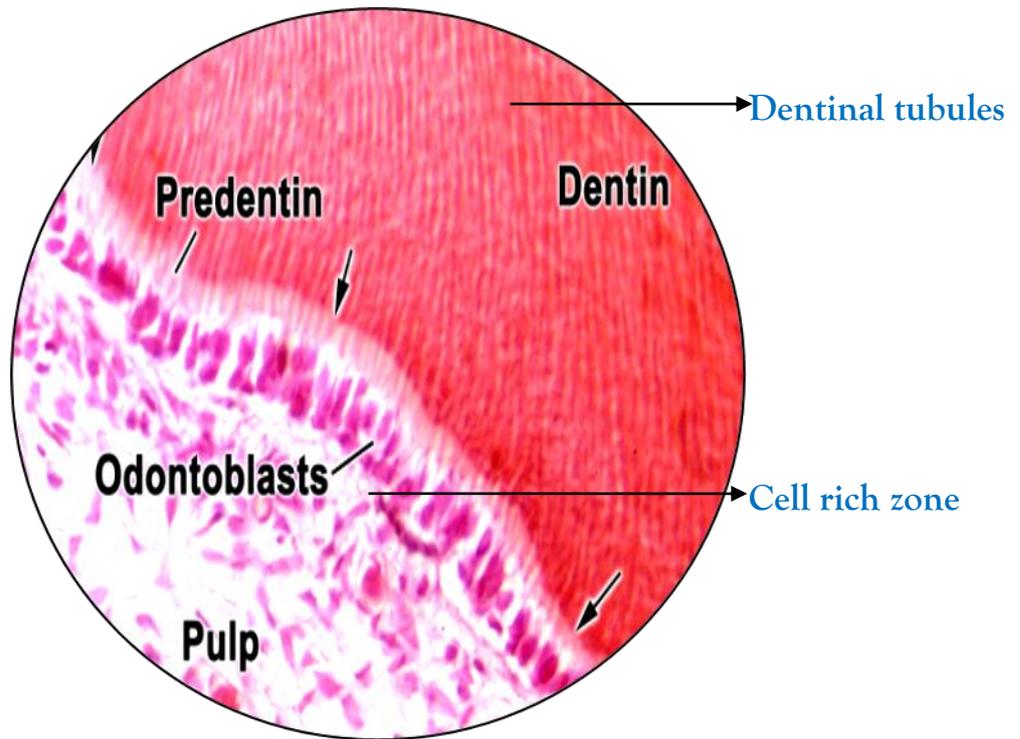

C1. Acellular Cementum



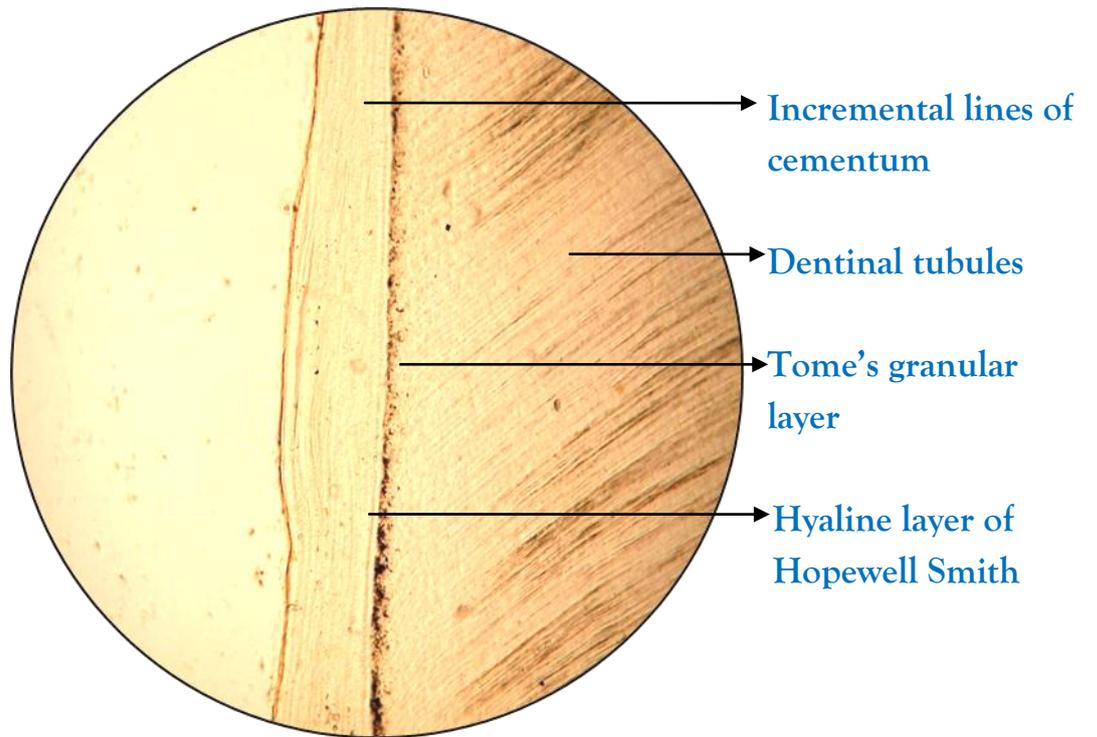

C2. Cellular Cementum



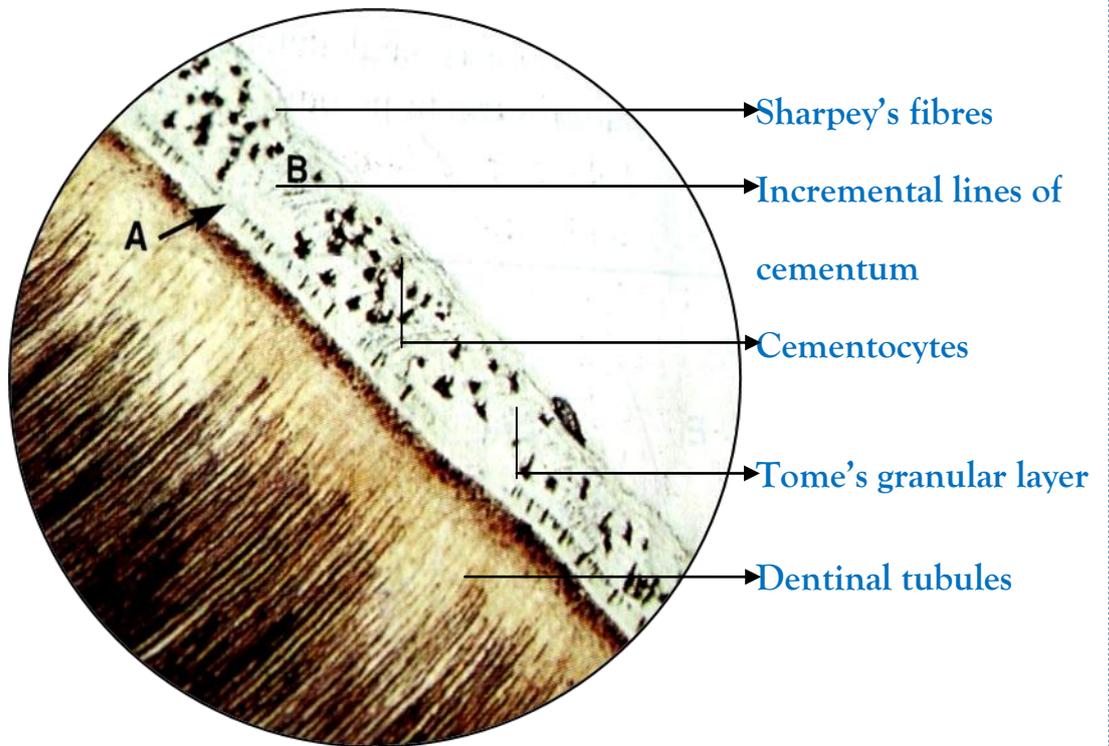

C3. Sharpey's Fibers



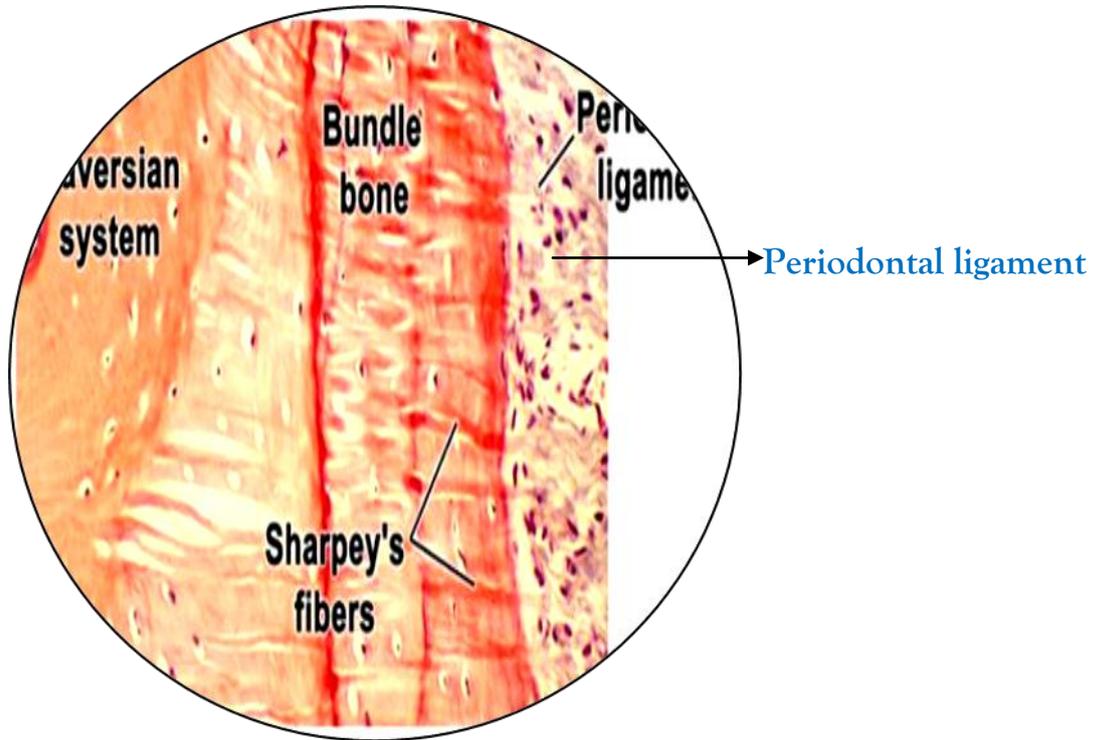

C4. Incremental Lines of Salter



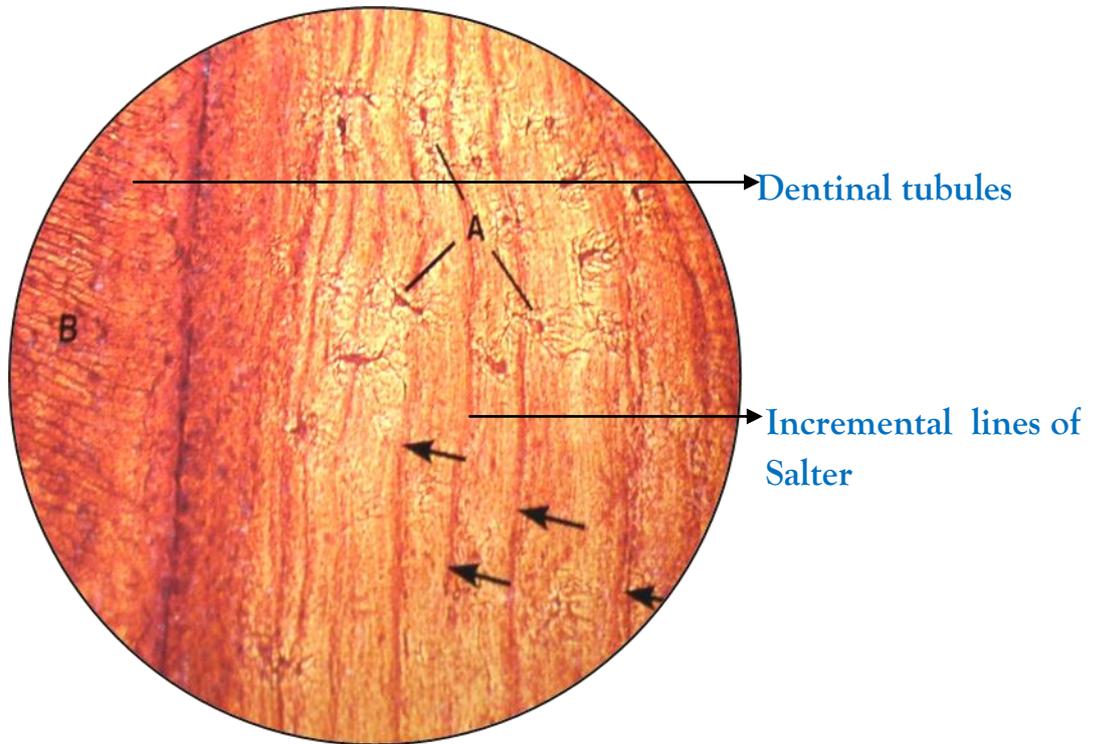

C5. Cementicles



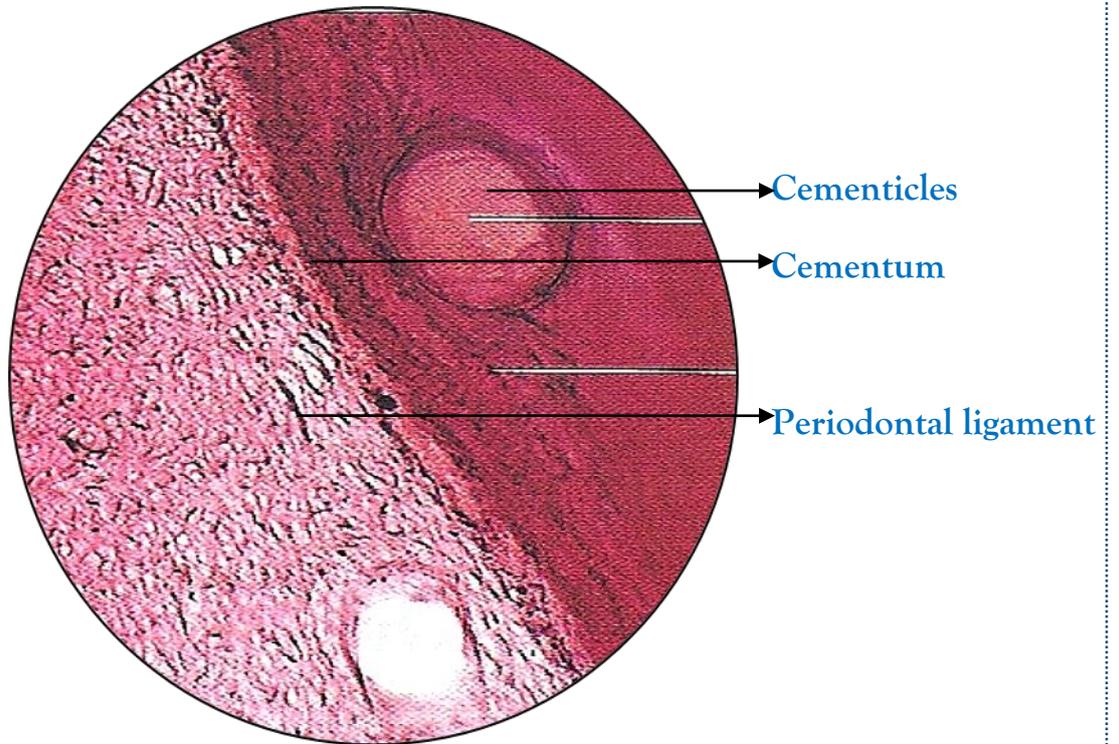

C6. Hypercementosis



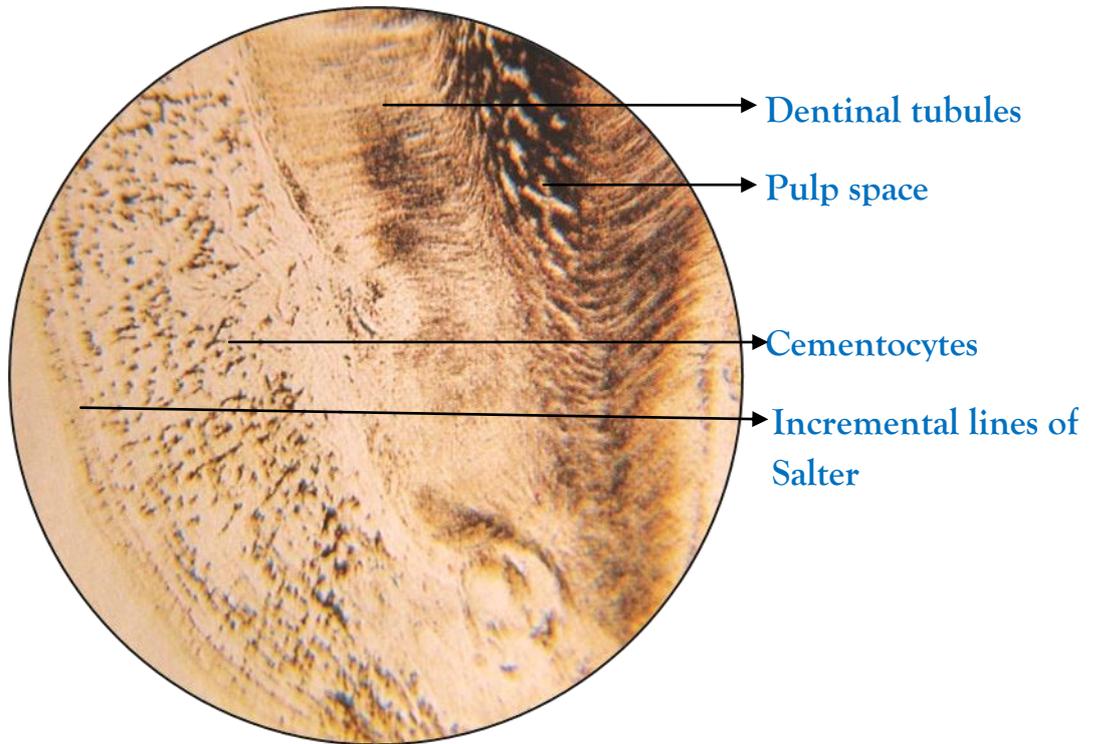

C7. Cemento-enamel Junction - Overlap



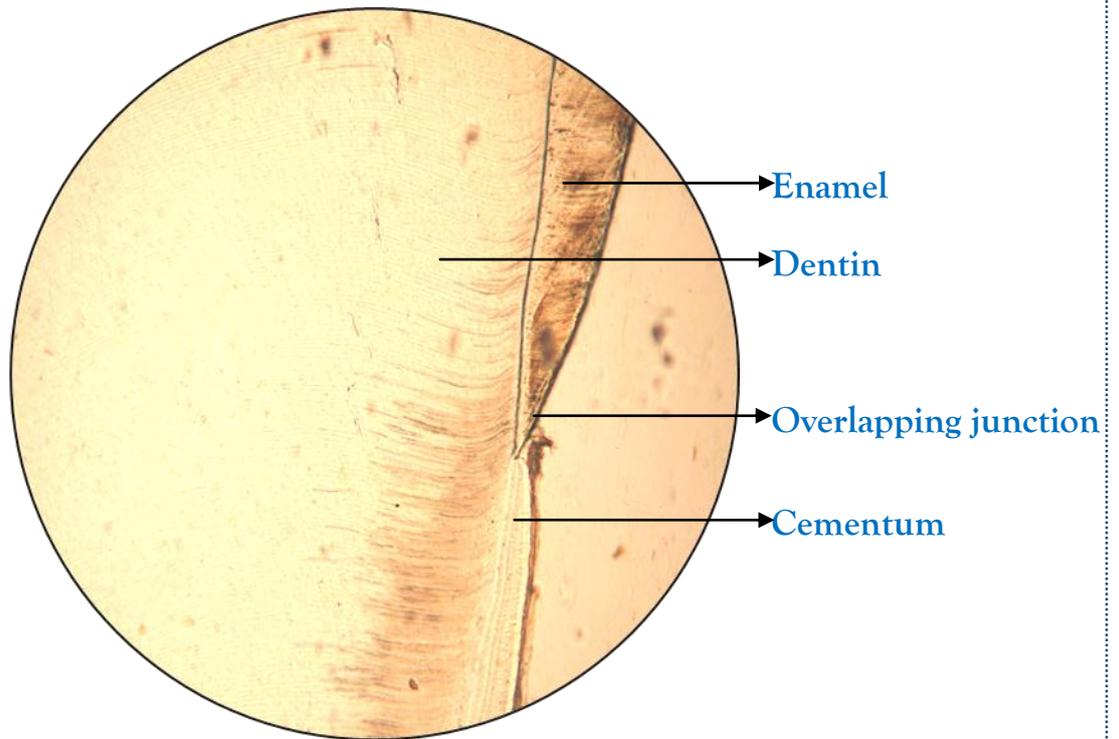

C8. Cemento-enamel Junction - Butt



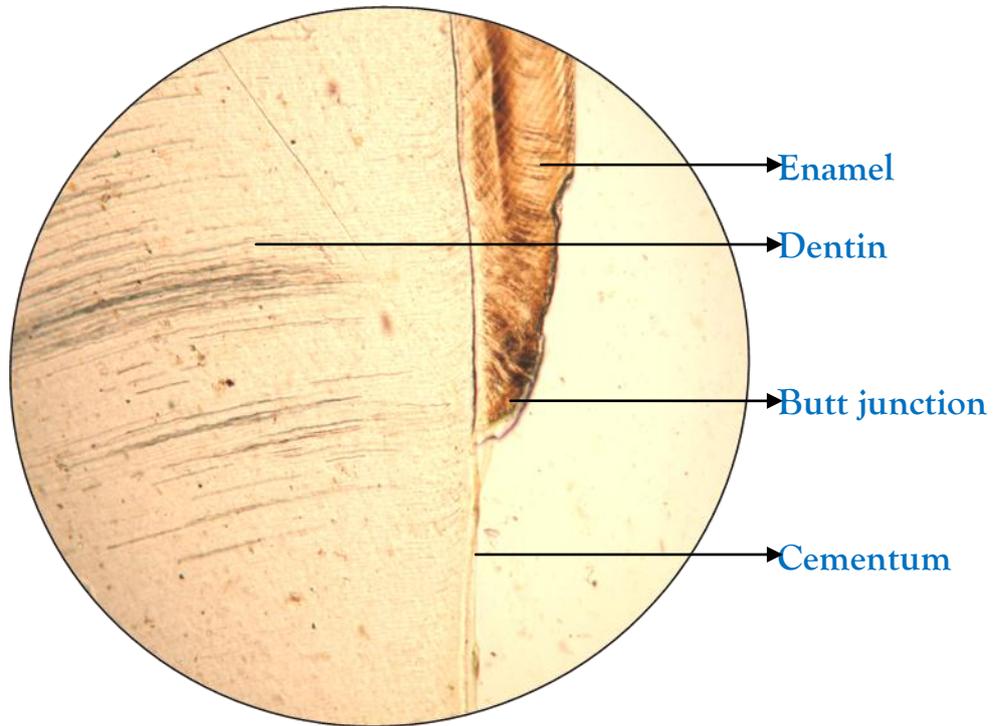

C9. Cemento-enamel Junction - Gap



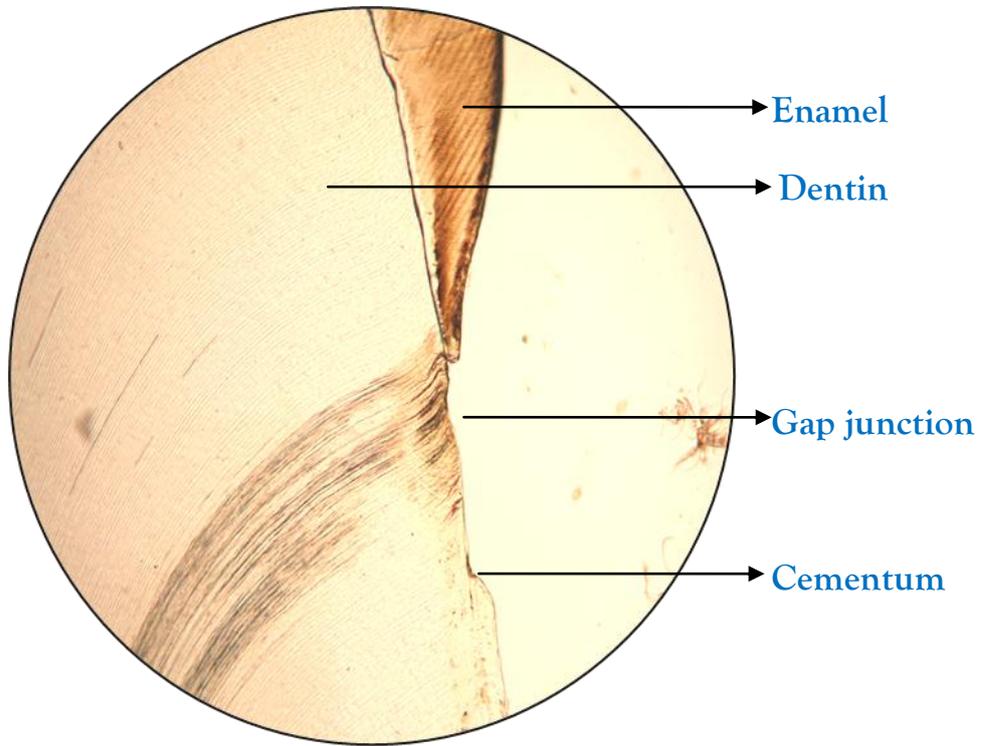

P1. Zones of Pulp



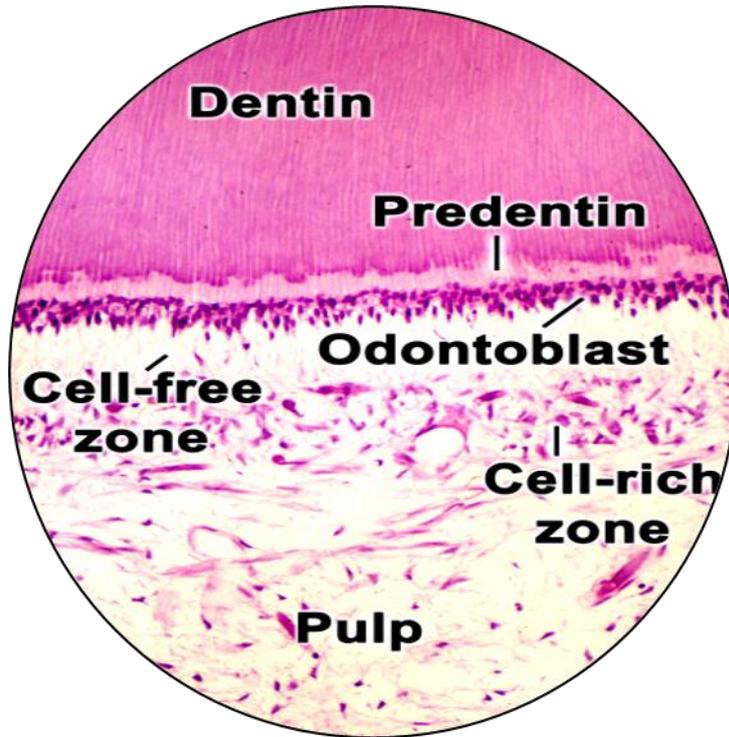

P2. Pulp Stones



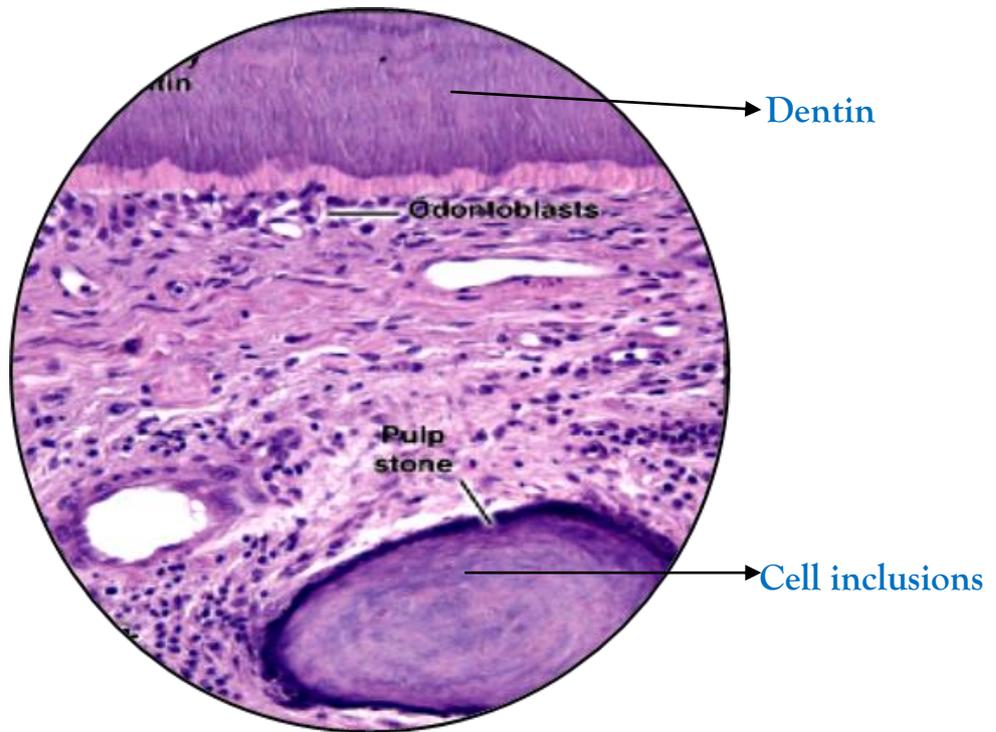

P3. Diffuse Pulp Calcifications



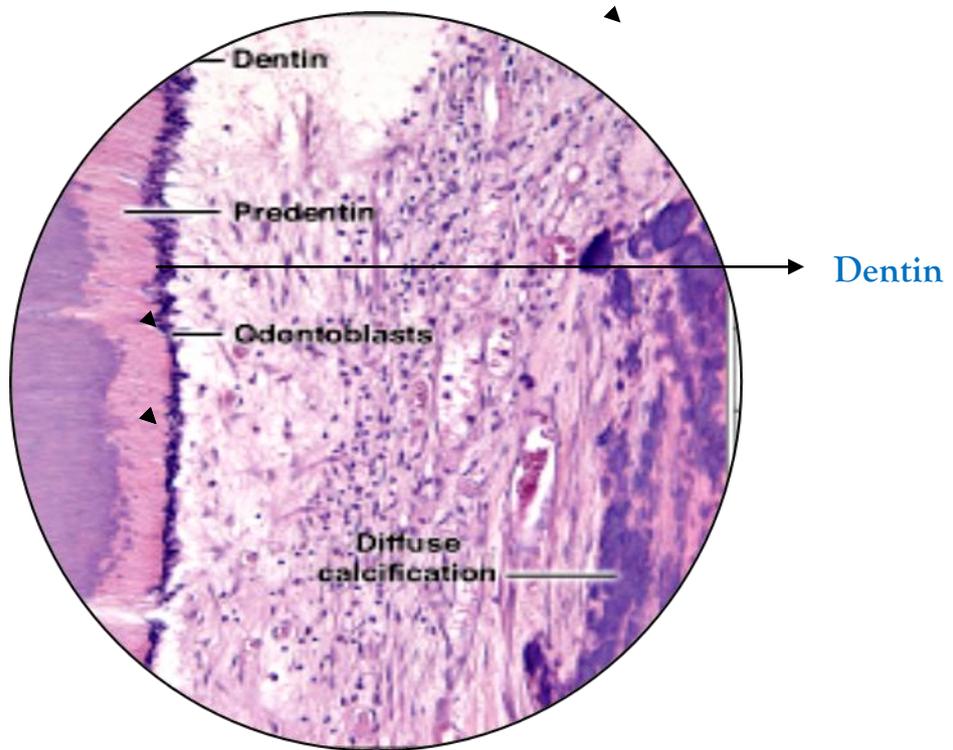

PDL1. Principal Fibers of Periodontal Ligament - Alveolar Crest, Horizontal & Oblique



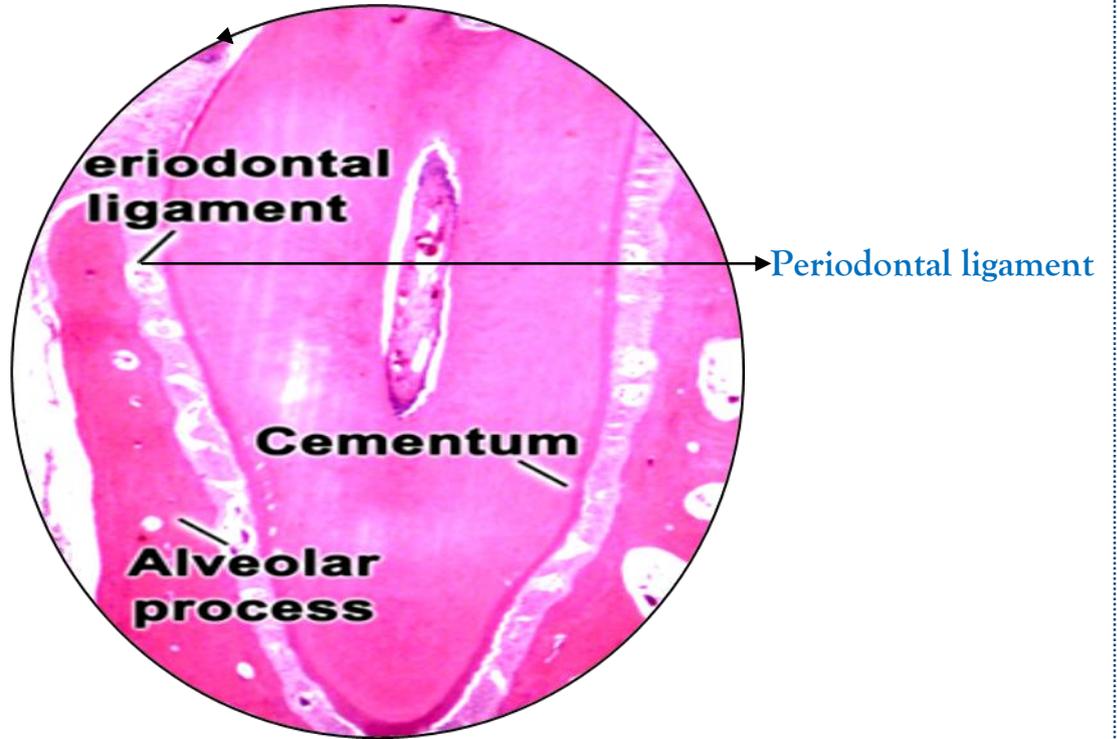

PDL2. Principal Fibers of Periodontal Ligament - Apical



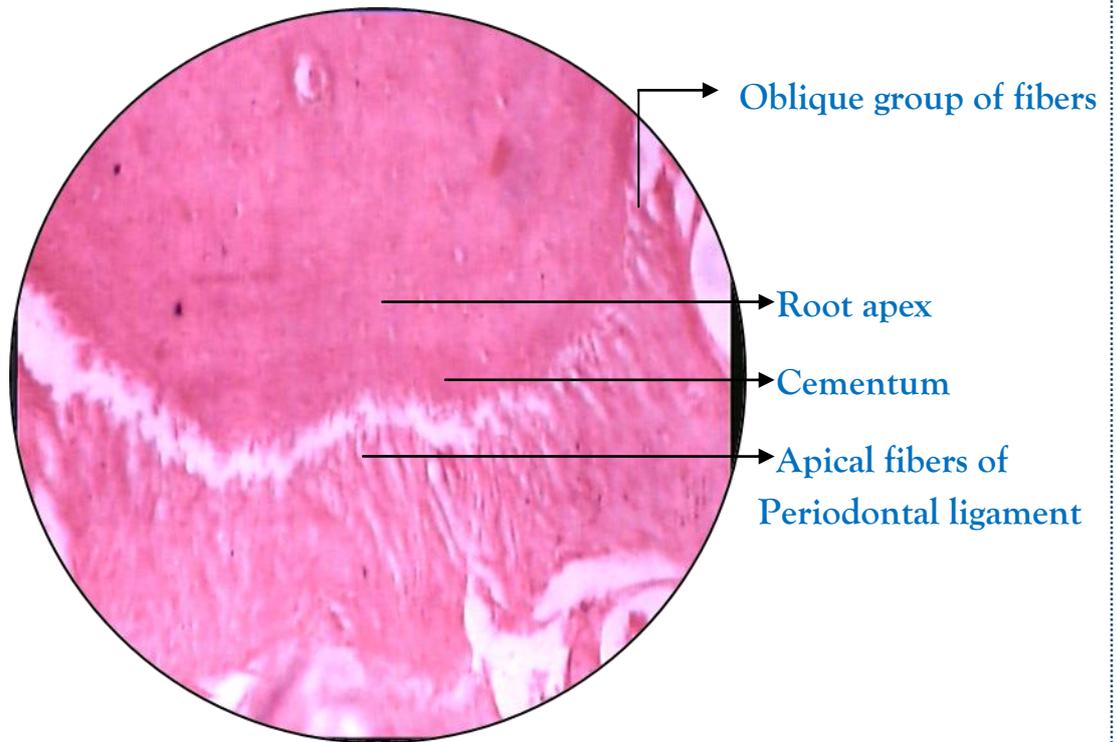

PDL3. Principal Fibers of Periodontal Ligament - Interradicular



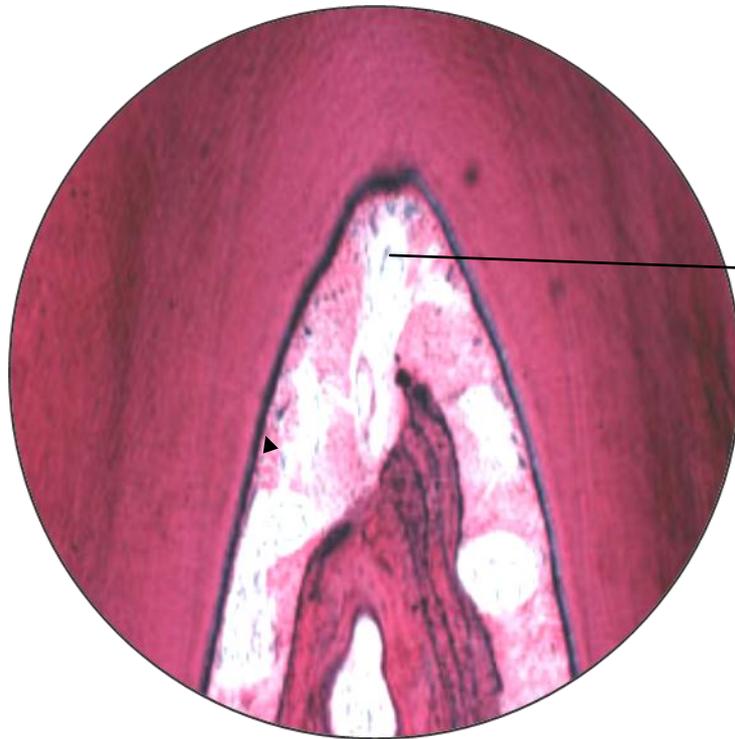

Interradicular fibers



PDL4. Principal Fibers of Periodontal Ligament - Transeptal Fibers



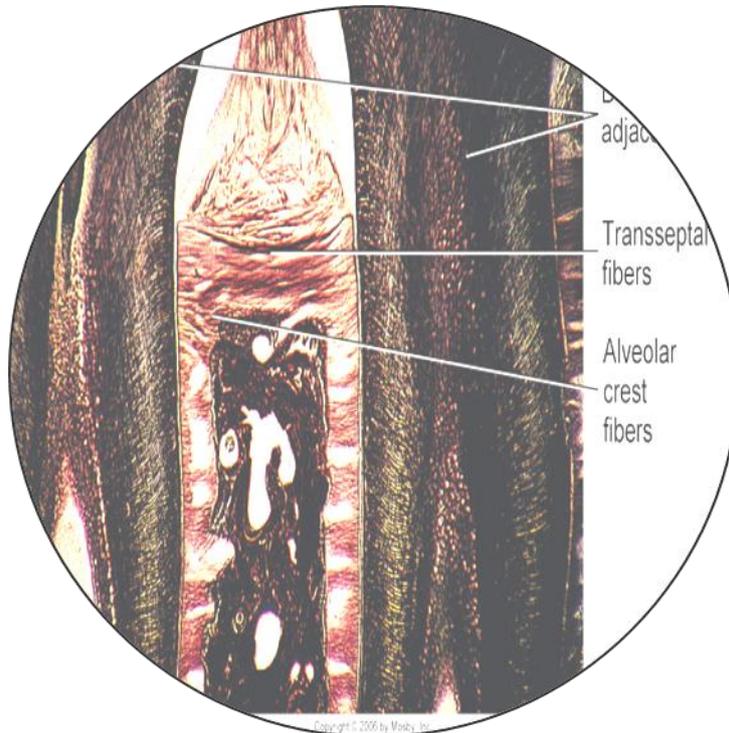

PDL5. Gingival Groups of Fibers



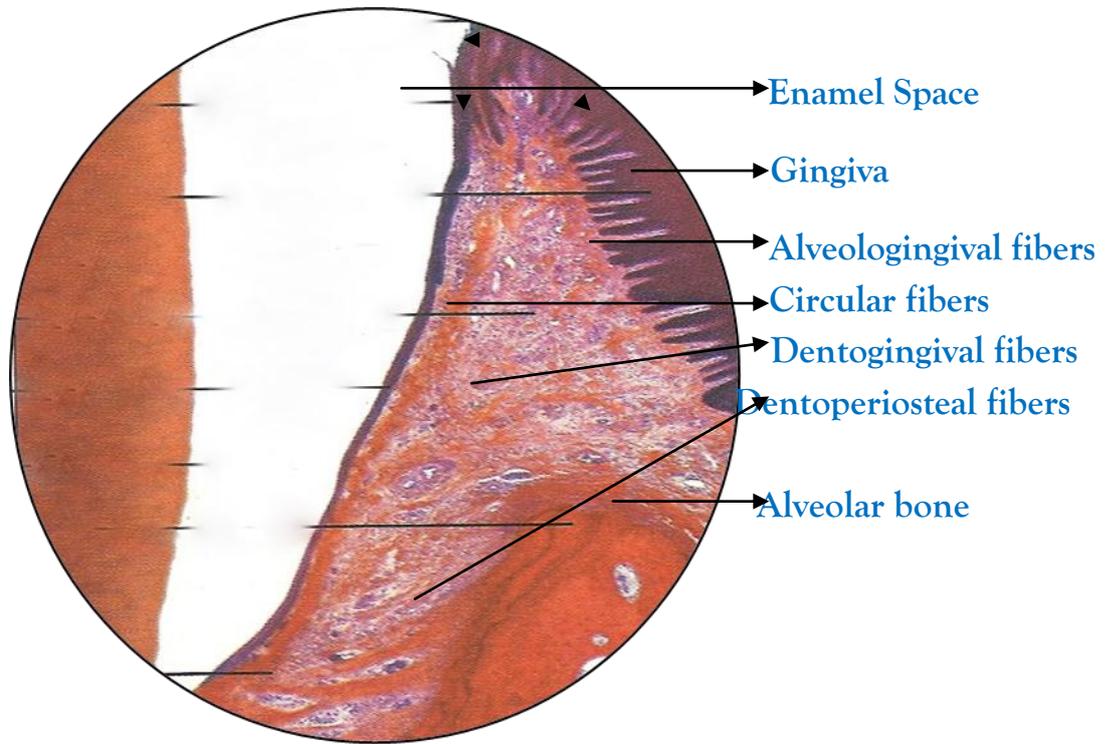

PDL6. Cells of Periodontium



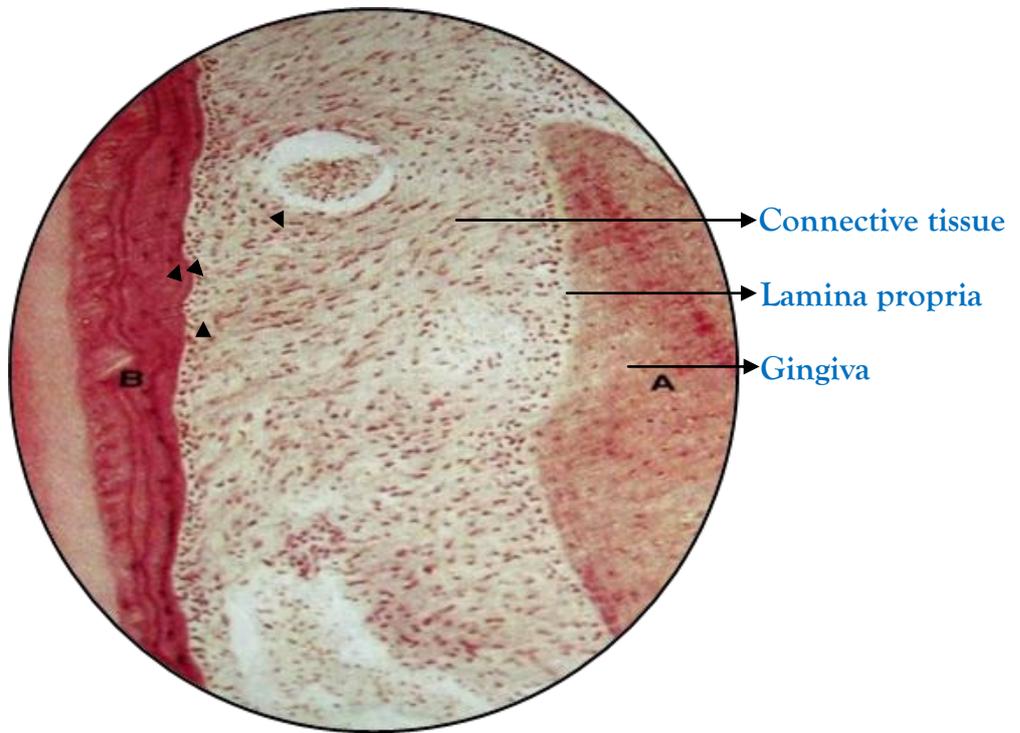

OMM1. Gingiva (Parakeratinized Epithelium)



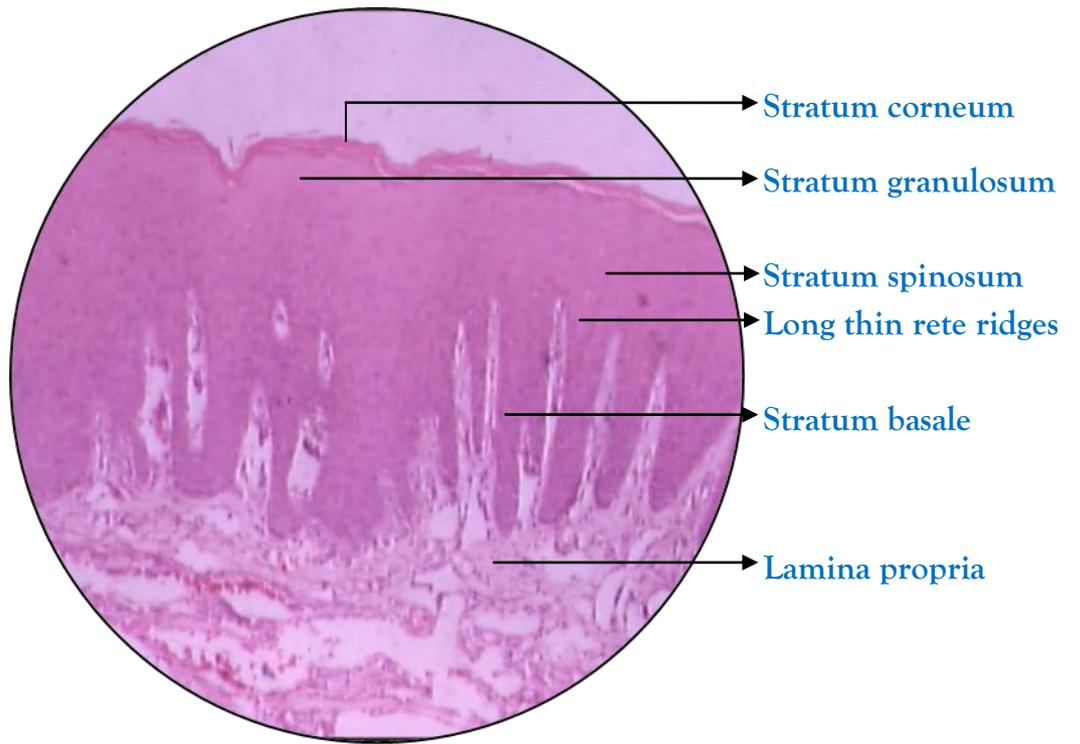

OMM2. Buccal Mucosa (Non-keratinized Epithelium)



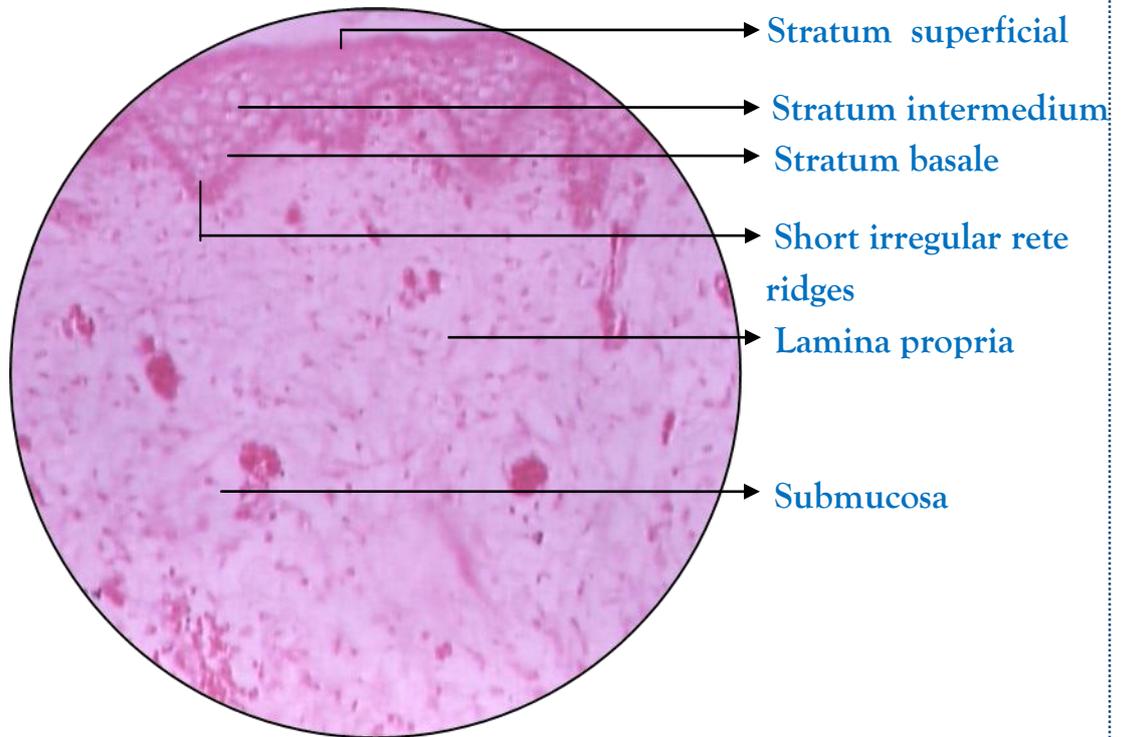

OMM3. Alveolar Mucosa (Non-keratinized)



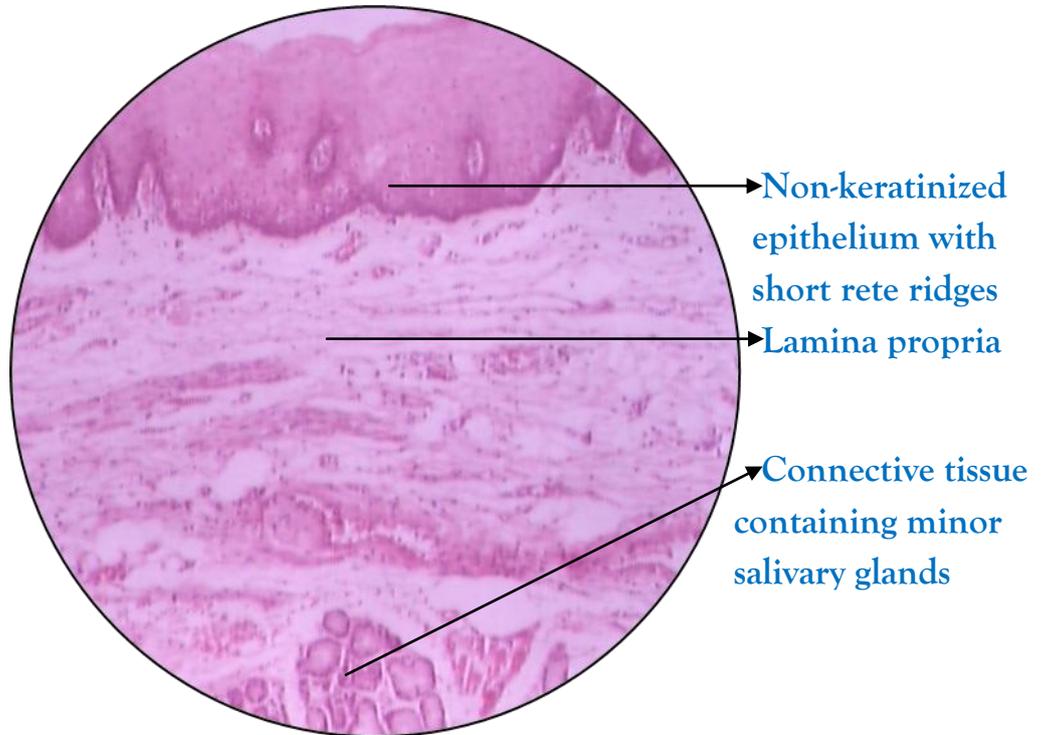

OMM4. Anterolateral Area of Hard Palate (Orthokeratinized)



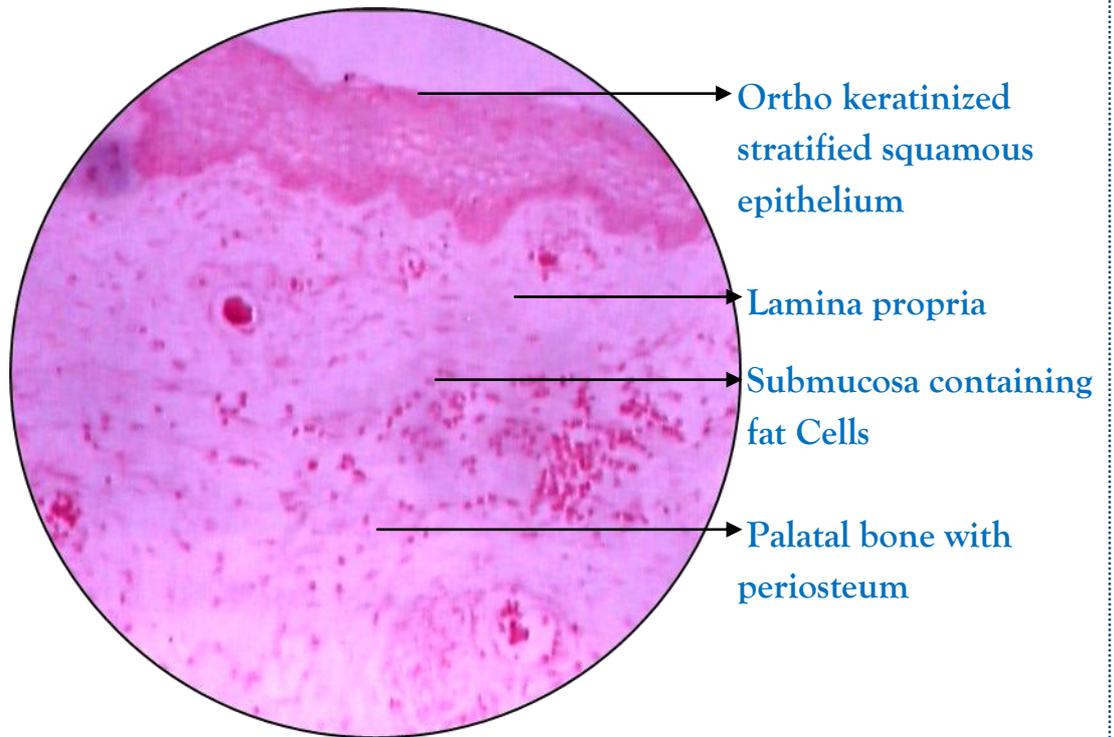

OMM5. Postero-lateral Area of Hard Palate (Orthokeratinized)



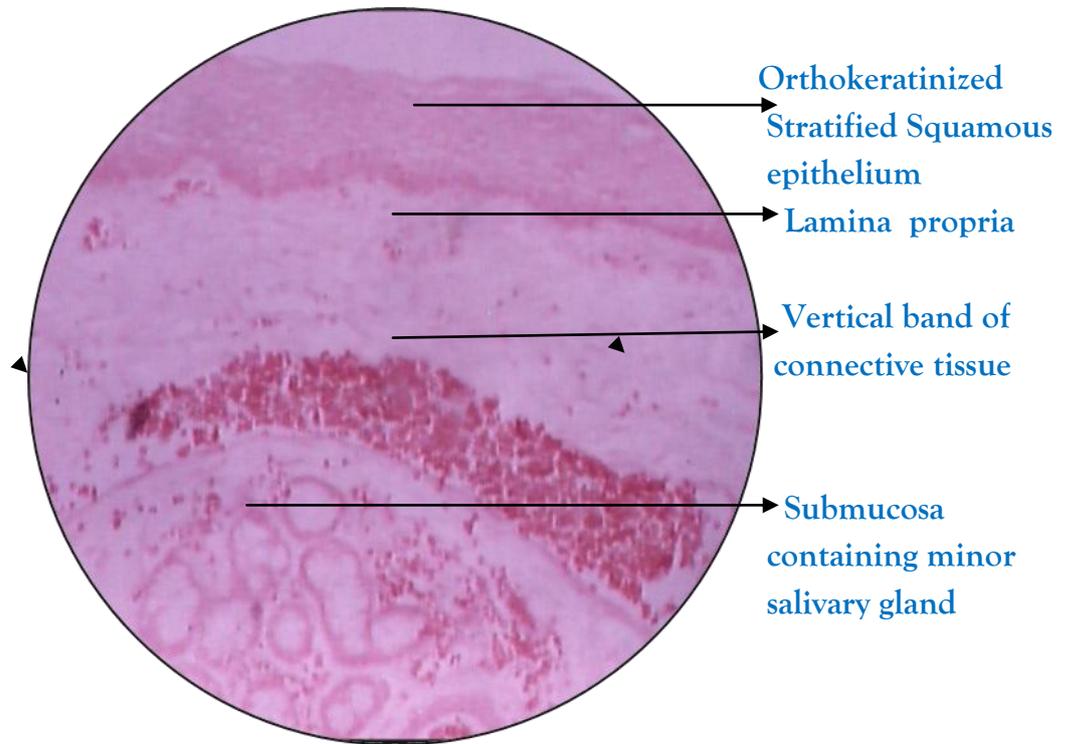

OMM6. Vermillion Border of Lip

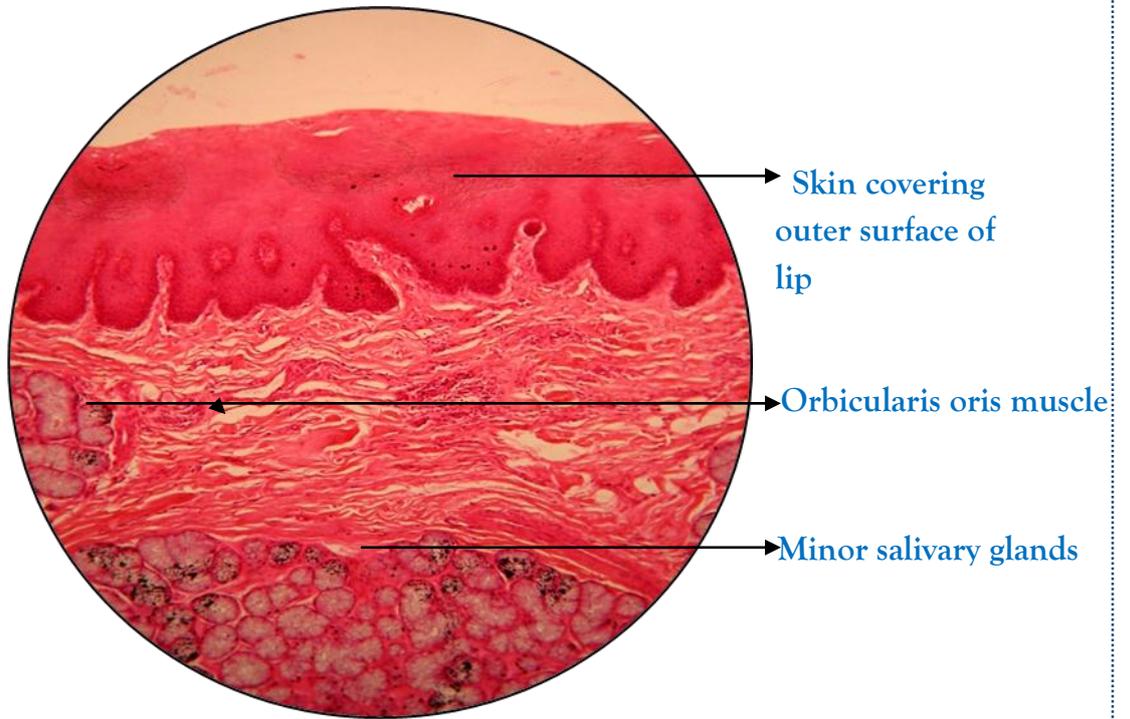

OMM7. Ventral Surface of Tongue

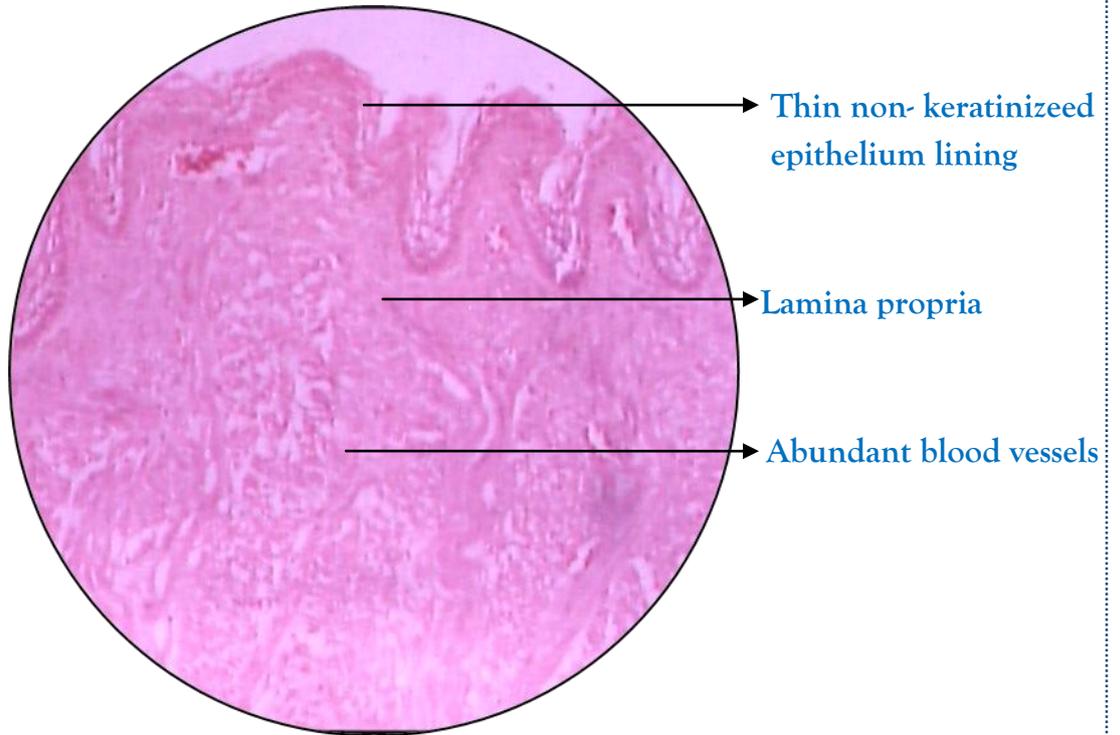

OMM8. Dorsal Surface of Tongue

A. Filiform Papillae



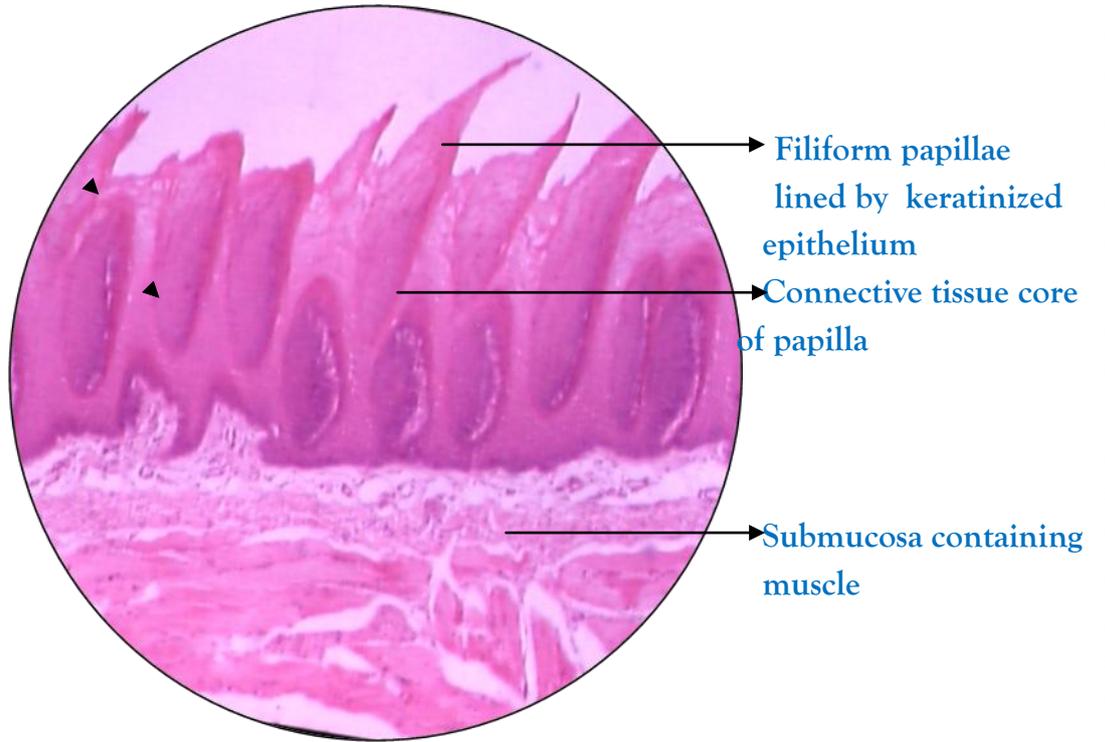

B. Fungiform Papillae



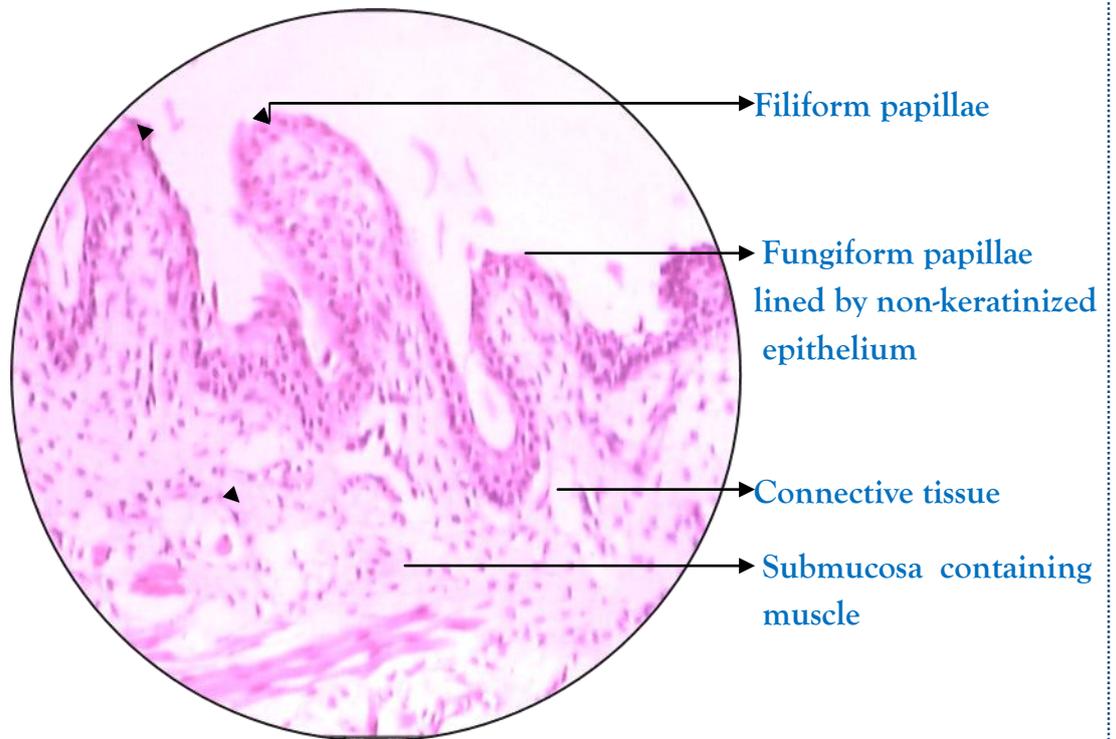

C. Circumvallate Papillae



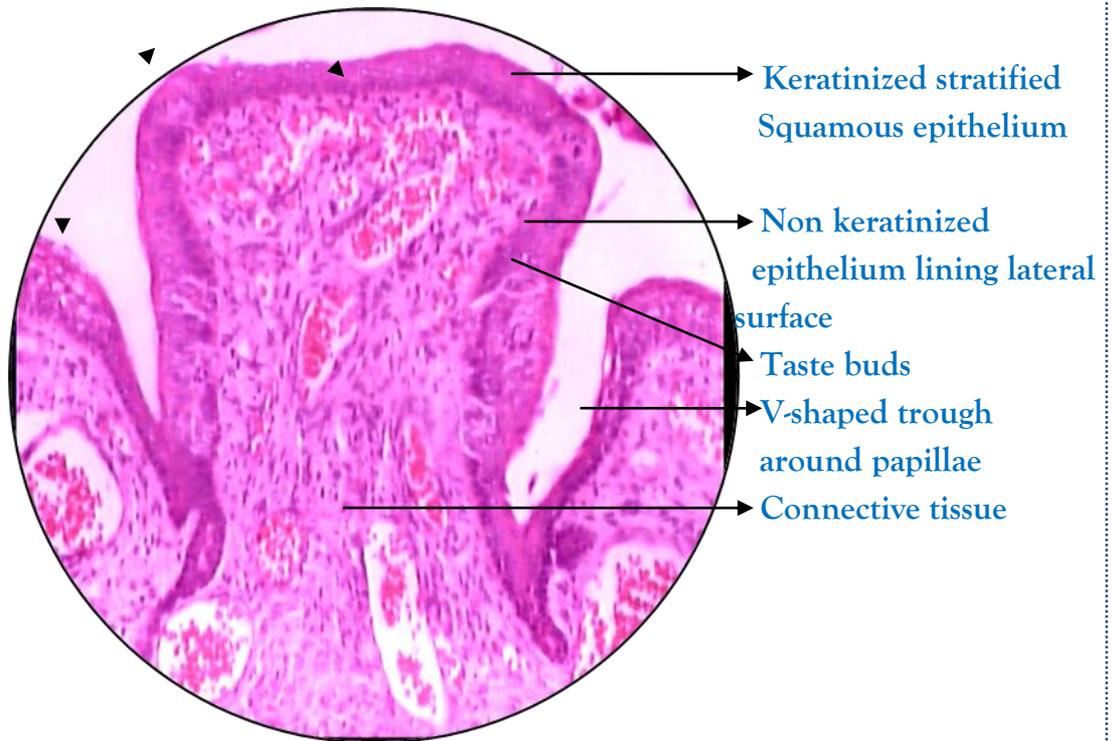

D. Taste Buds



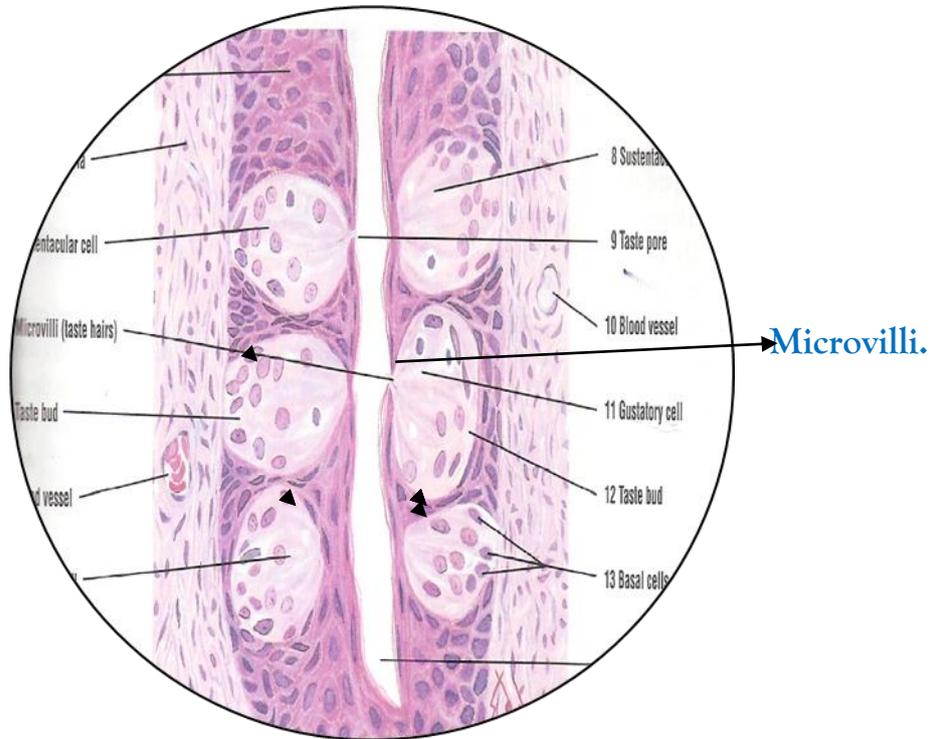

SG1. Mucous Salivary Gland



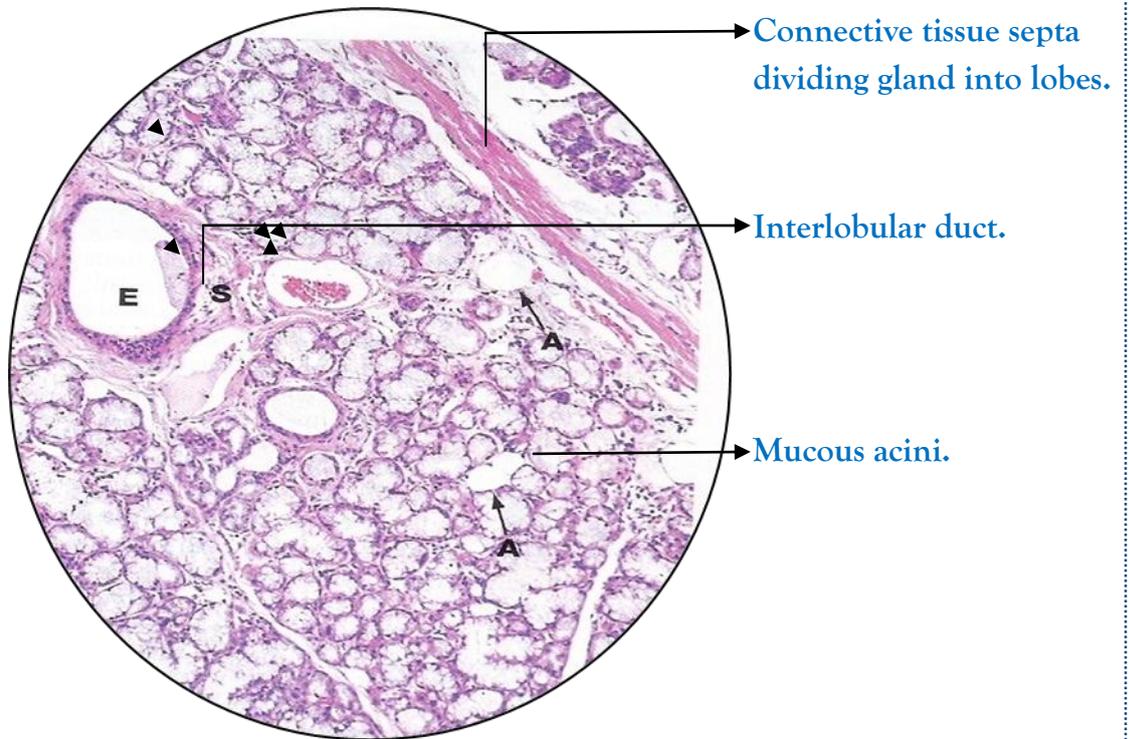

SG2. Serous Salivary Gland



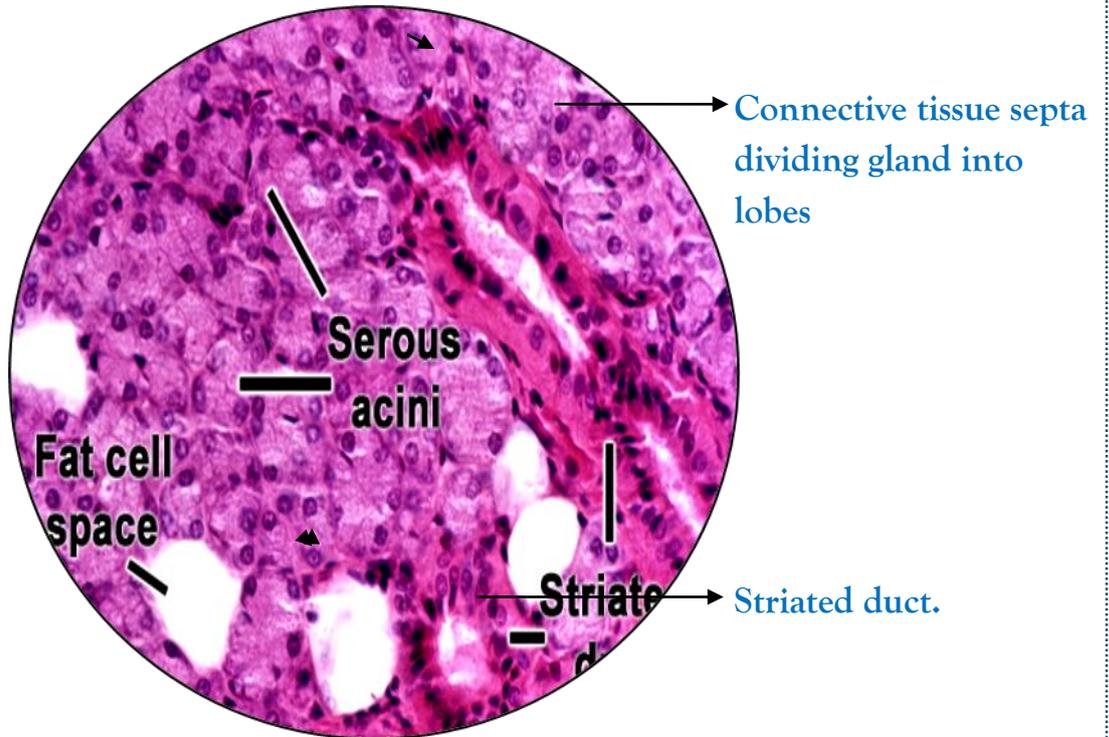

SG3. Mixed Salivary Gland



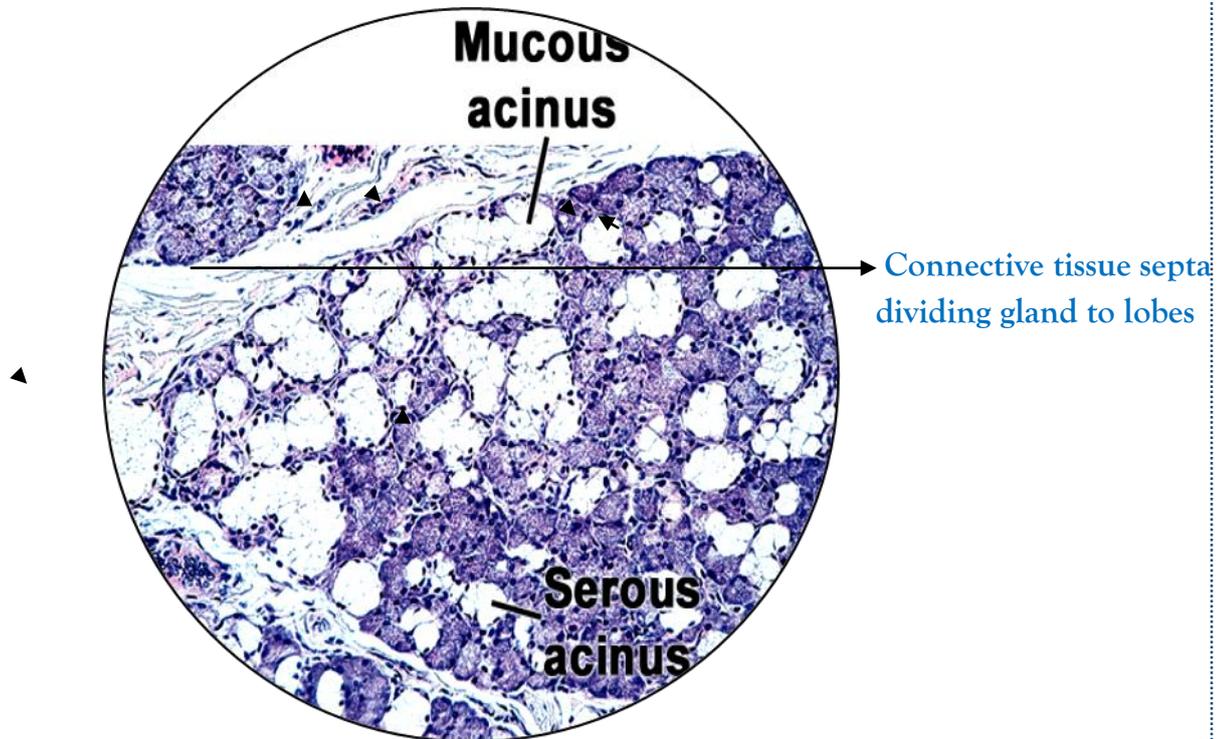

MS1. Pseudo-Stratified Ciliated Columnar Epithelium



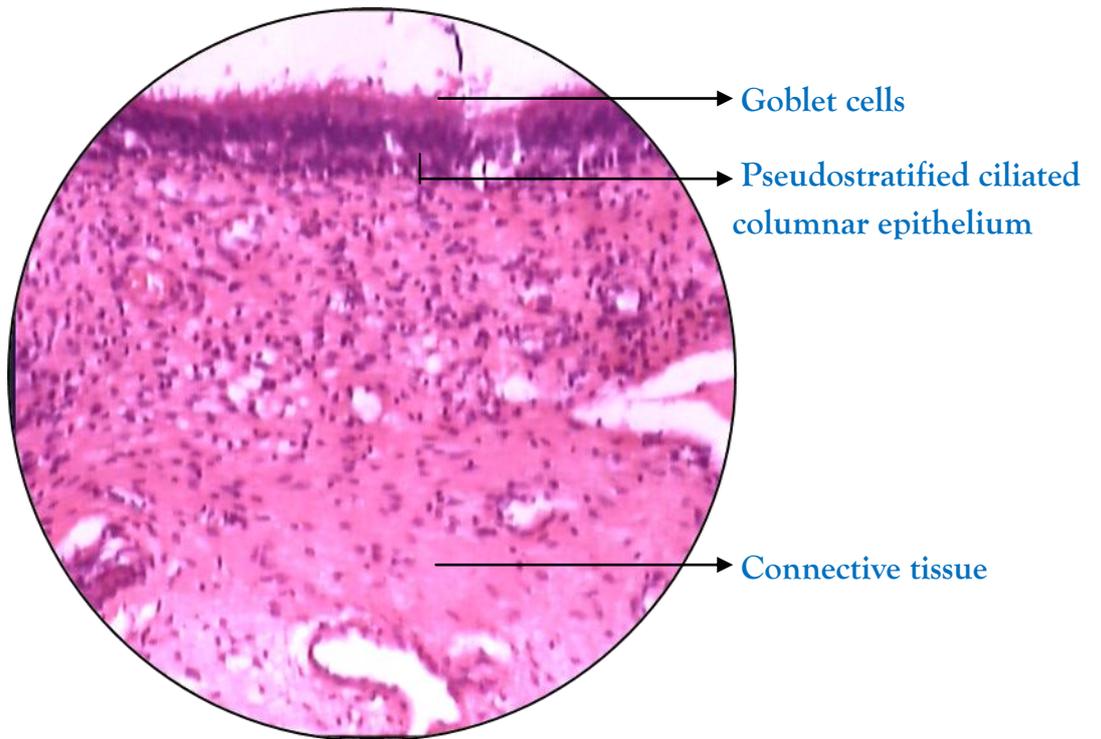

BB1. Bundle Bone



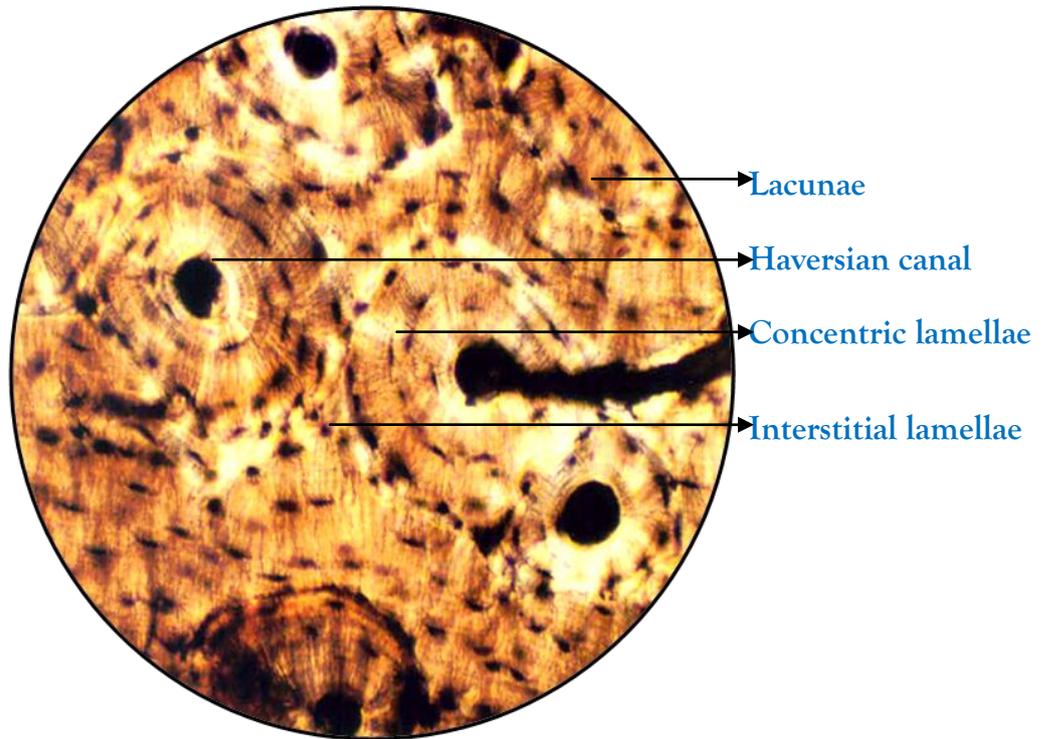

BB2. Alveolar Bone



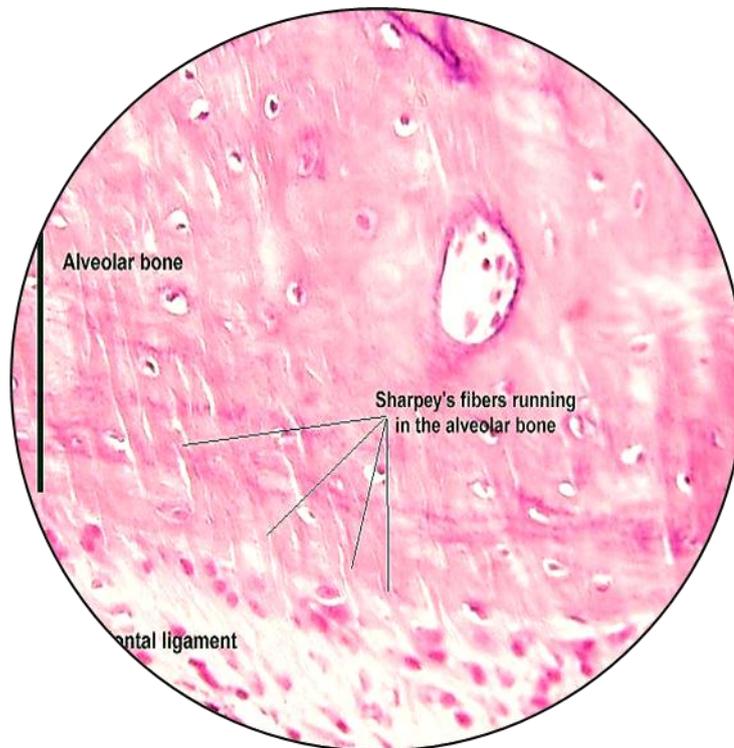

Ground Section of Tooth



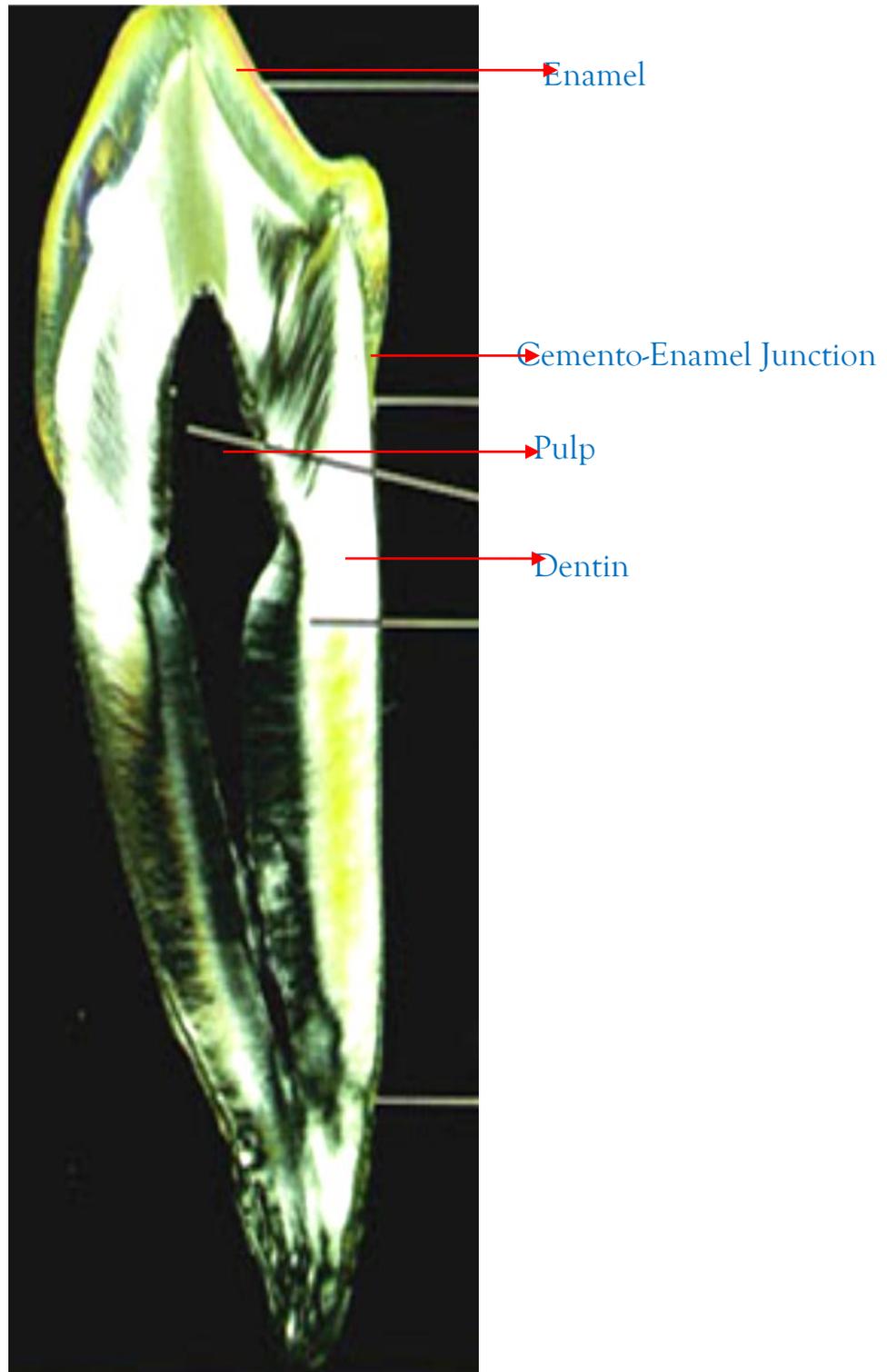

Ground Section of Tooth